



GE Medical Systems

Cardiac Anatomy

心脏 CT 断面解剖

(第一版)

Cardiac Anatomy

Ascending Aorta	升主动脉
Descending Aorta	降主动脉
Pulmonary Artery	肺动脉
Superior Vena Cava	上腔静脉
Left Coronary Artery(LCA)	左冠状动脉
Left Main Artery(LMA)	左主干
Left Anterior Descending(LAD)	左前降支
Left Marginal Branch(LMB)	左边缘支
Left Circumflex(LCX)	左回旋支

Right Coronary Artery(RCA)	右冠状动脉
Posterior Descending Artery(PDA)	后降支
Conus Branch	动脉圆锥支
Left Atrium	左心房
Right Atrium	右心房
Left Ventricle	左心室
Right Ventricle	右心室
Cardiac Vein	心脏静脉
Mitral Valv	二尖瓣
Coronary Sinus	冠状窦

Cardiac Anatomy

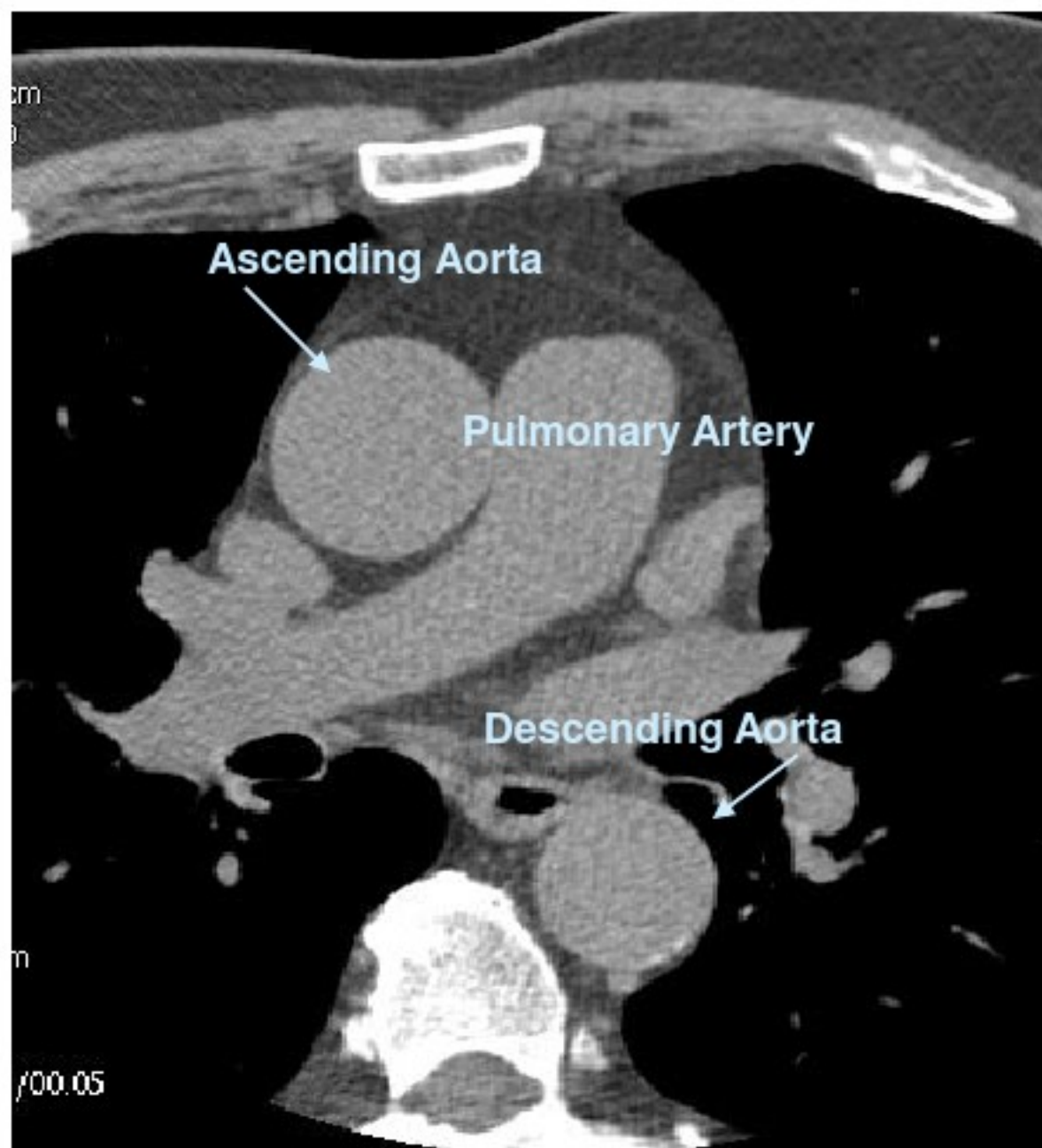

CT平扫图象

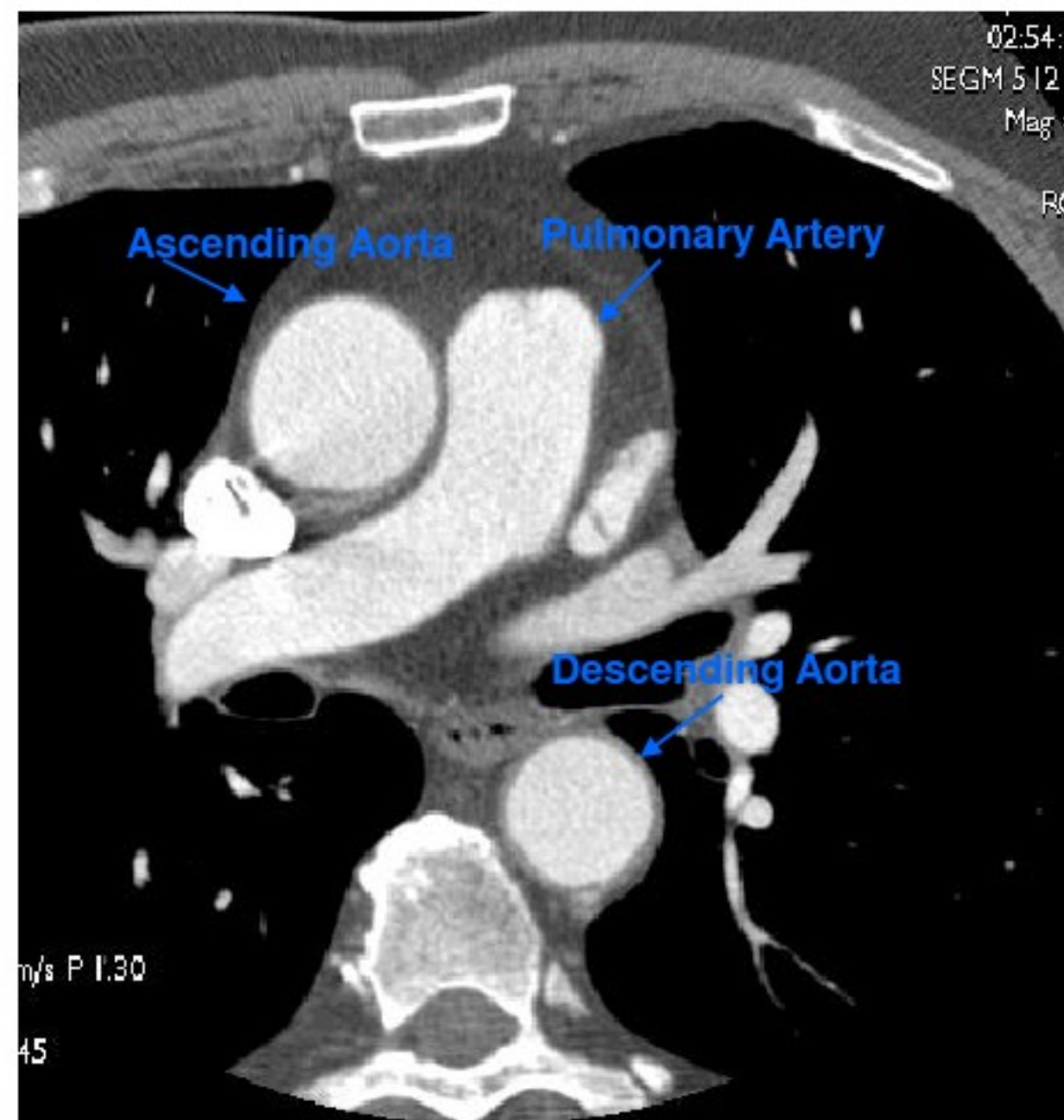

CT增强图象

Cardiac Anatomy

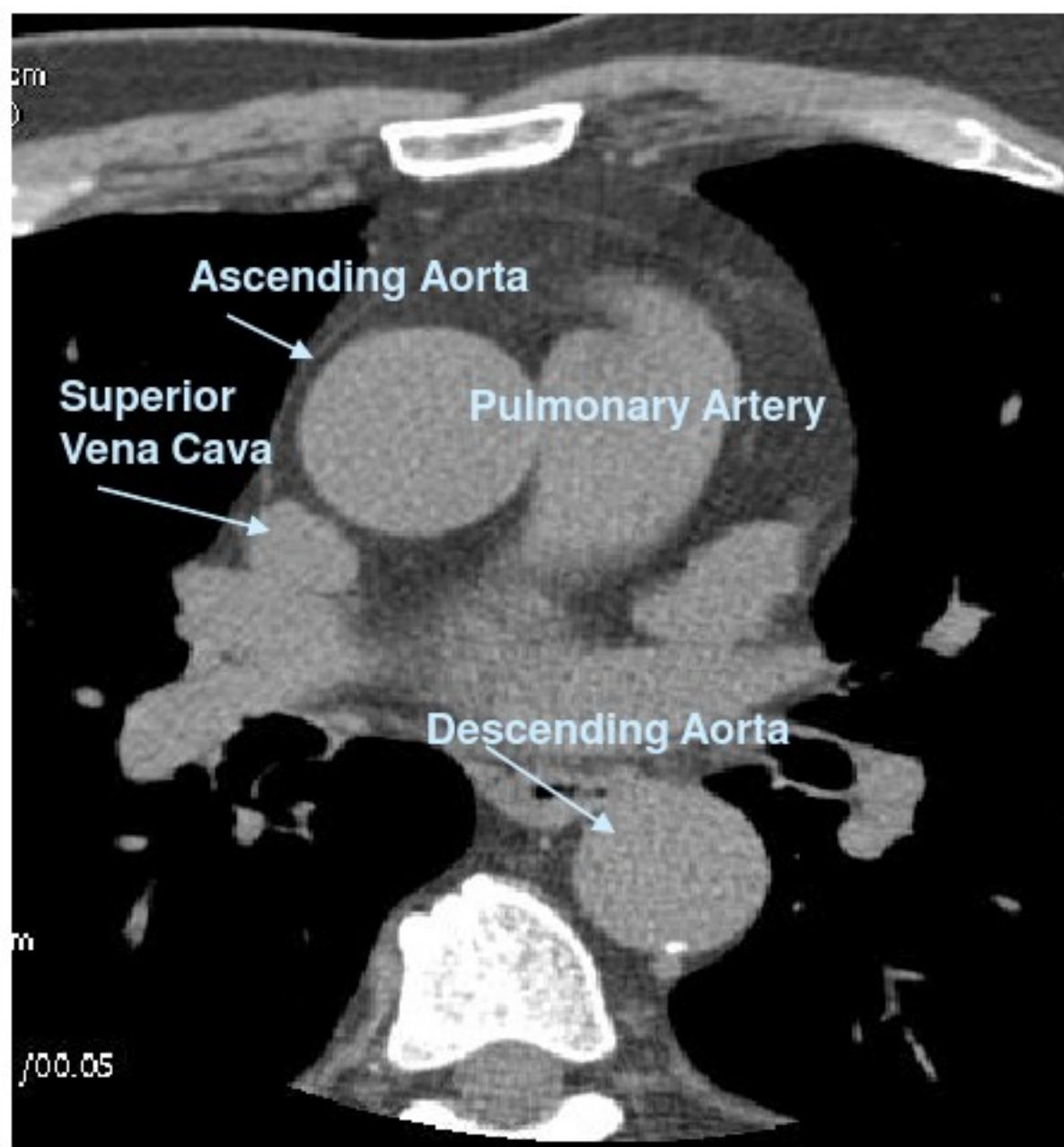

CT平扫图象

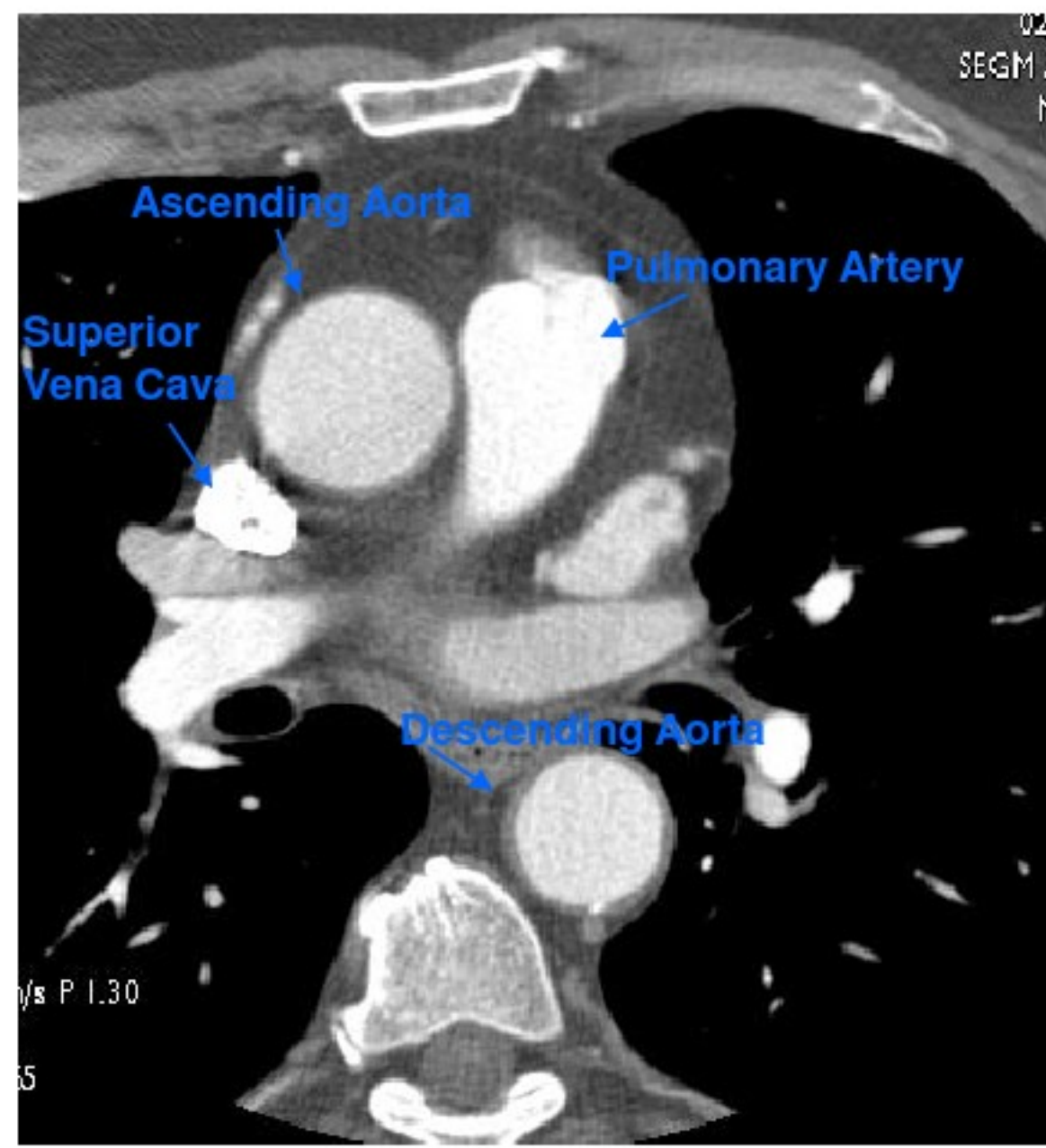

CT增强图象

Cardiac Anatomy

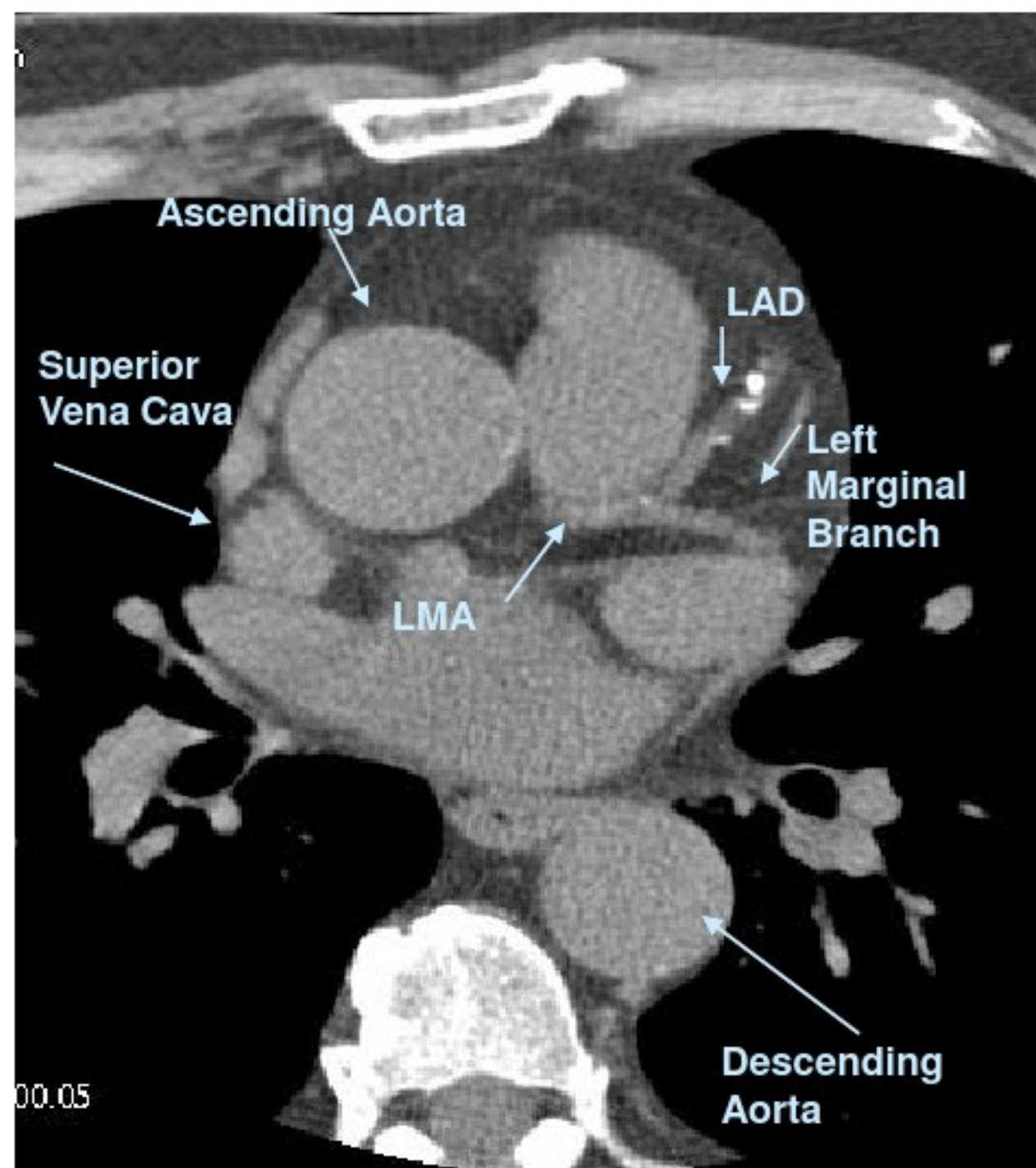

CT平扫图象

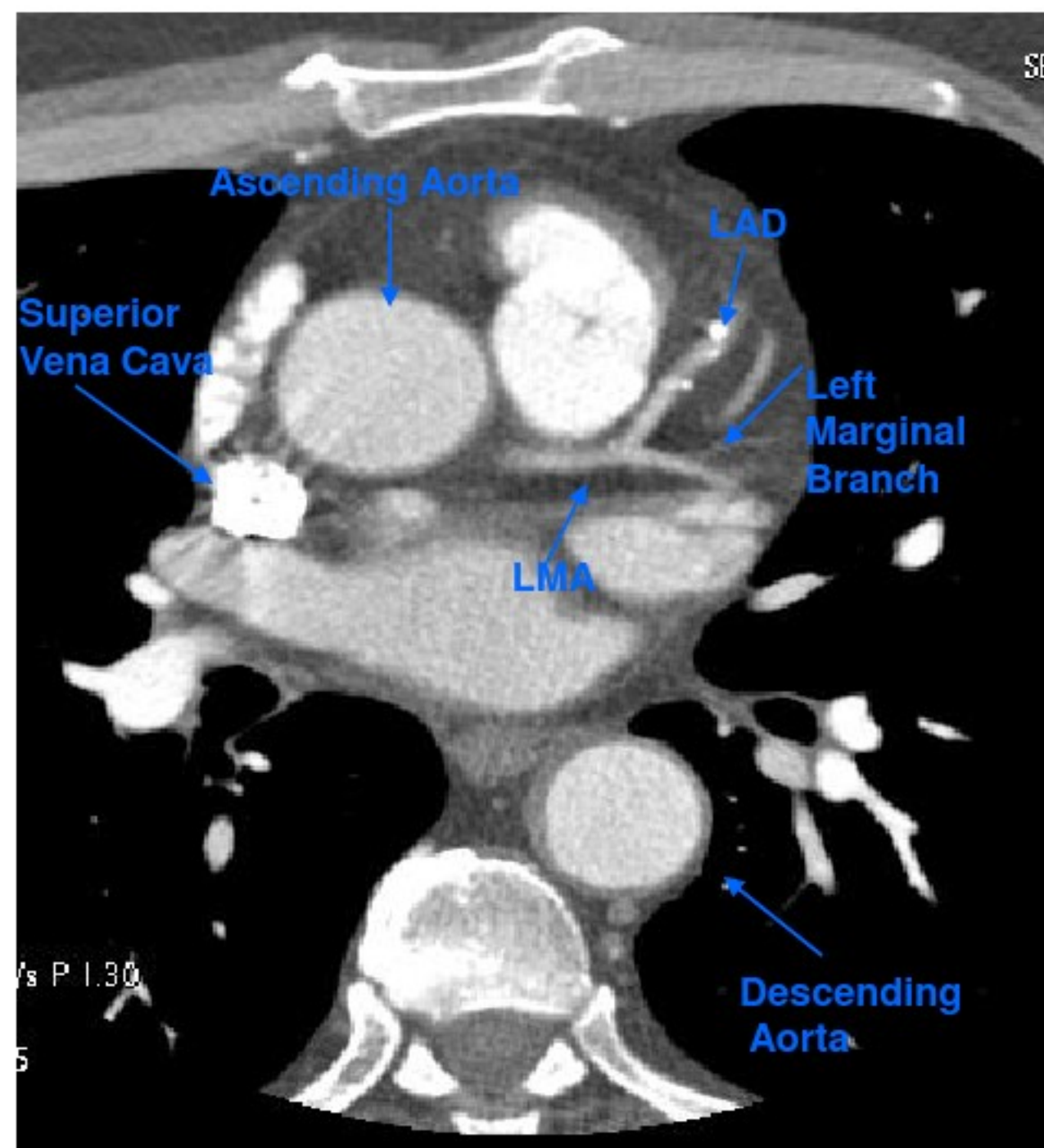

CT增强图象

Cardiac Anatomy

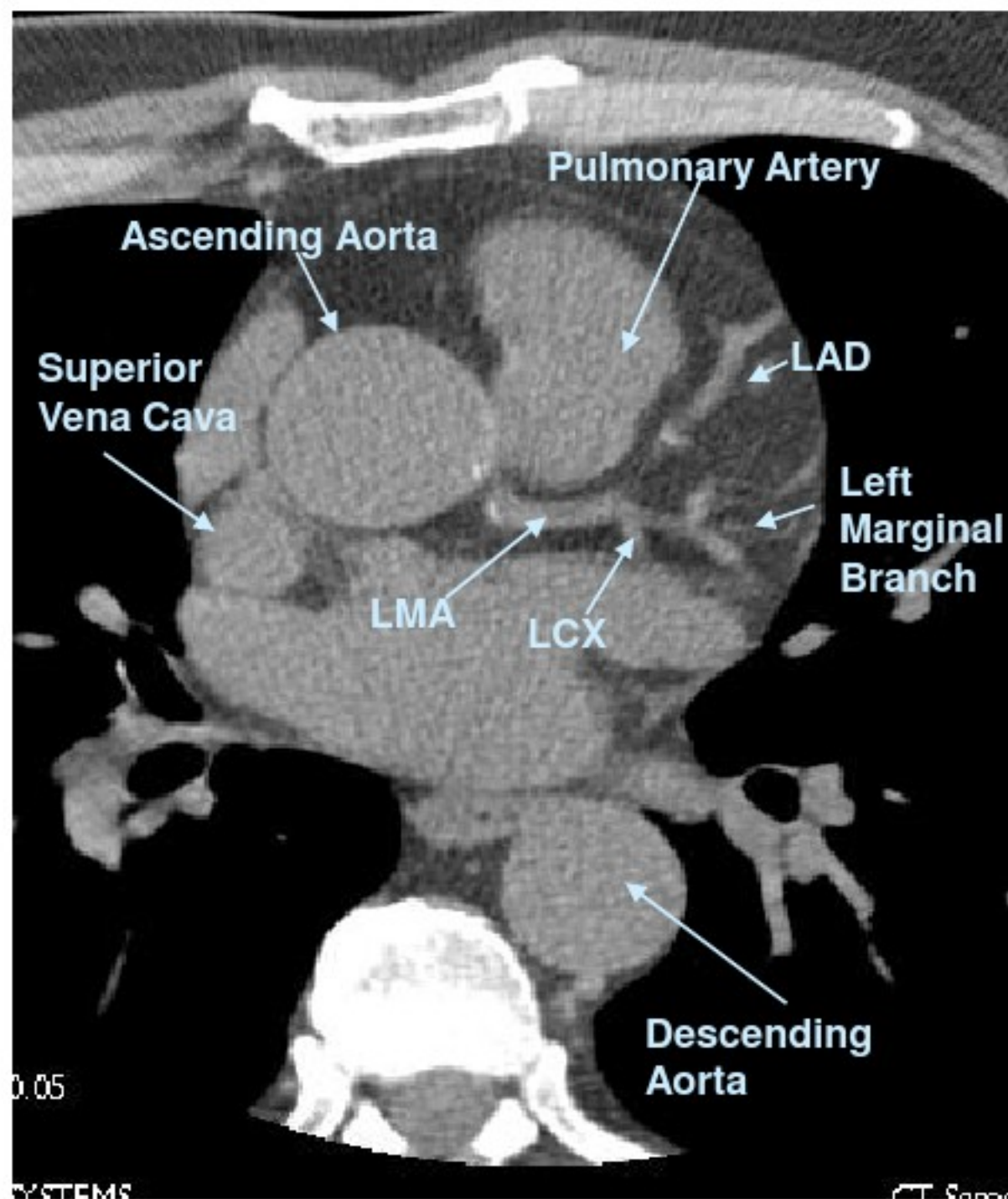

CT平扫图象

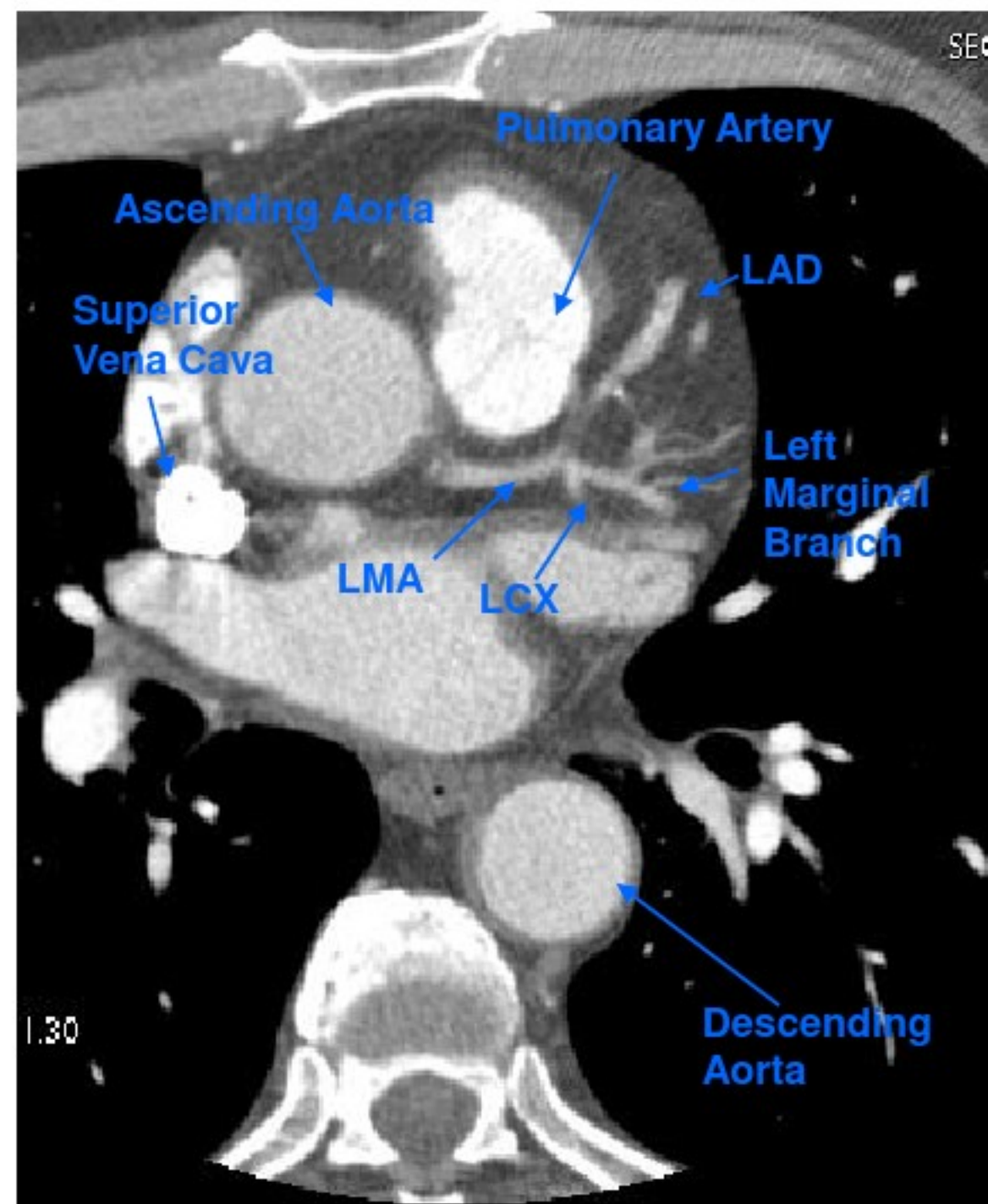

CT增强图象

Cardiac Anatomy

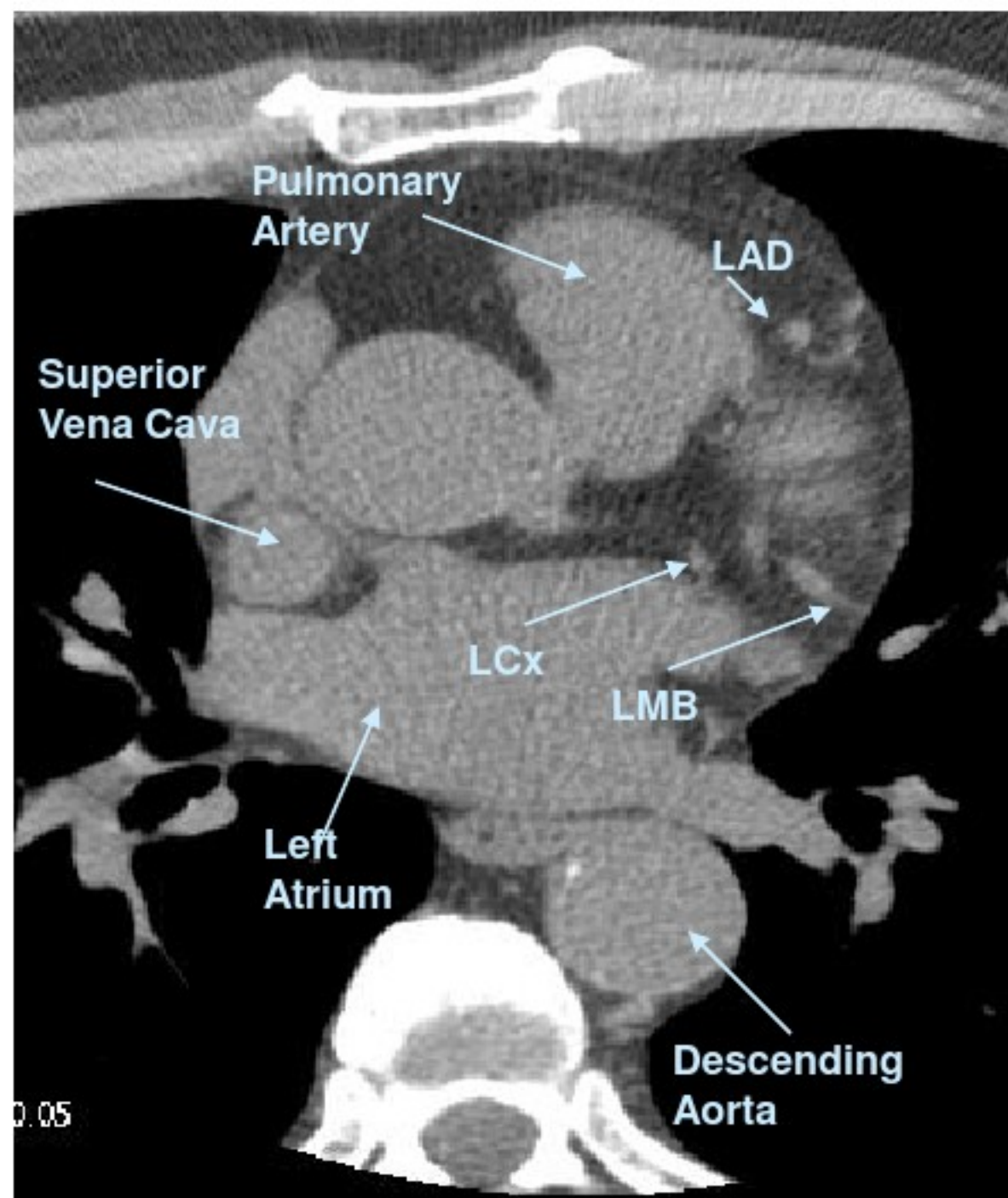

CT平扫图象

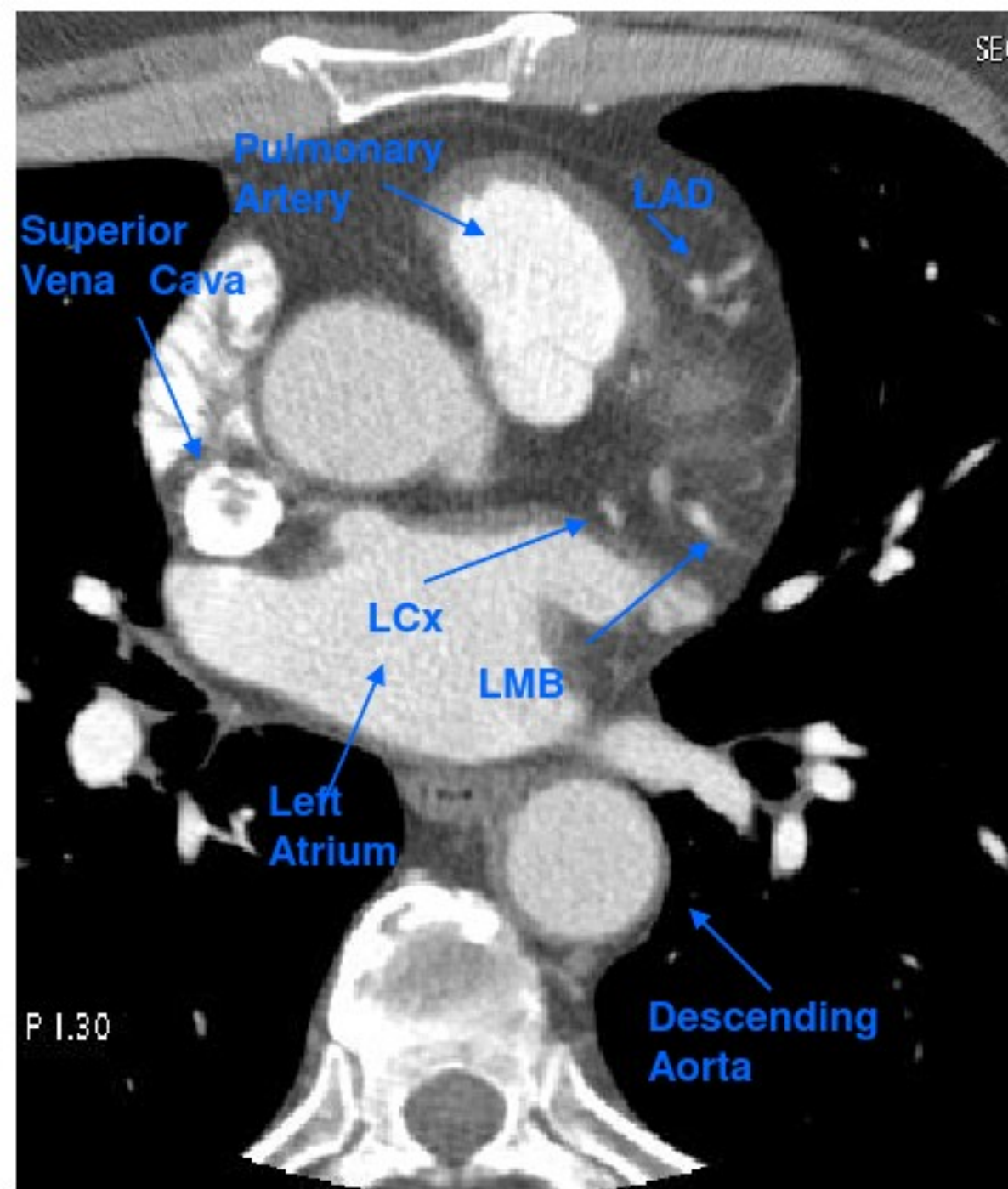

CT增强图象

Cardiac Anatomy

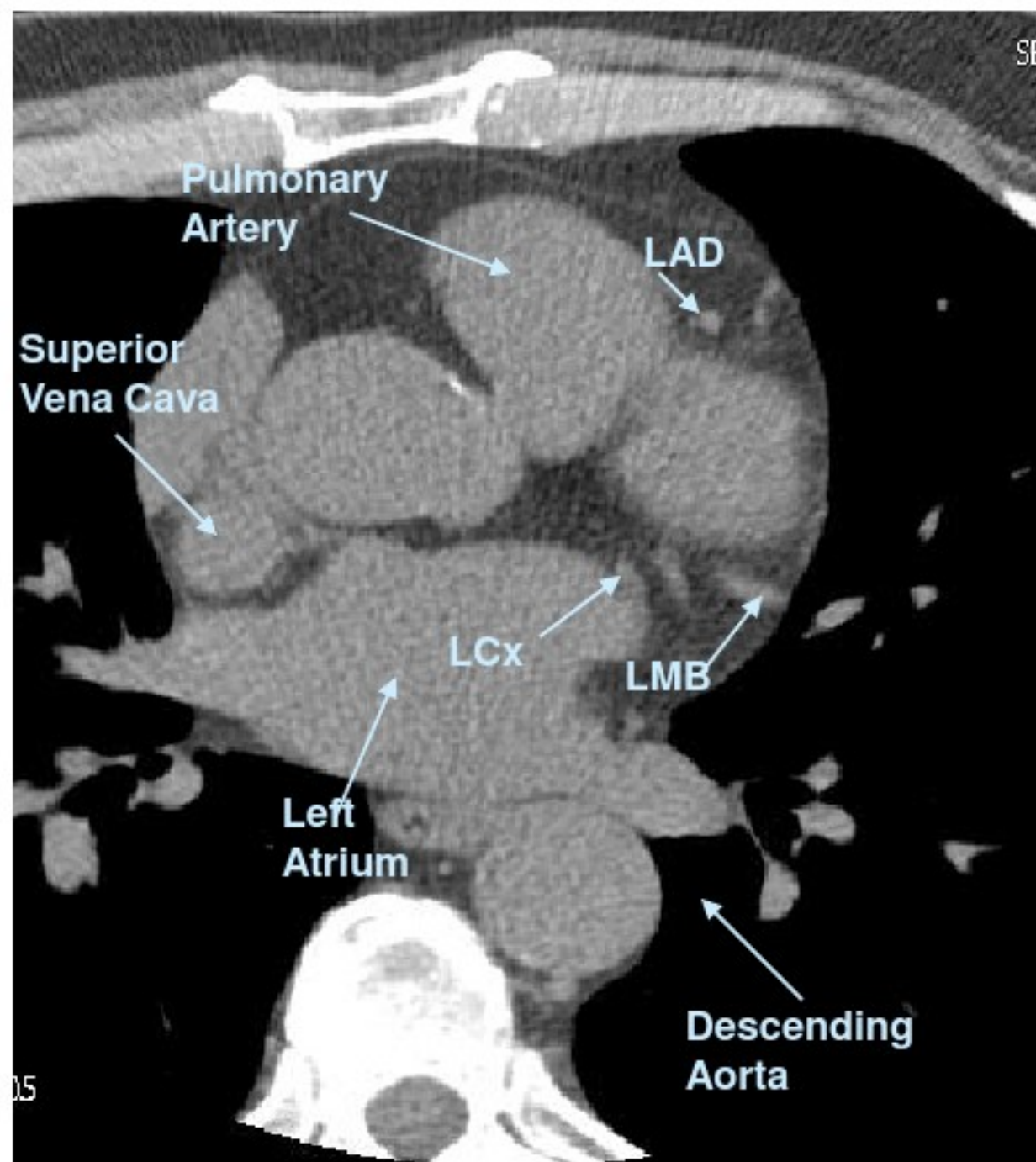

CT平扫图象

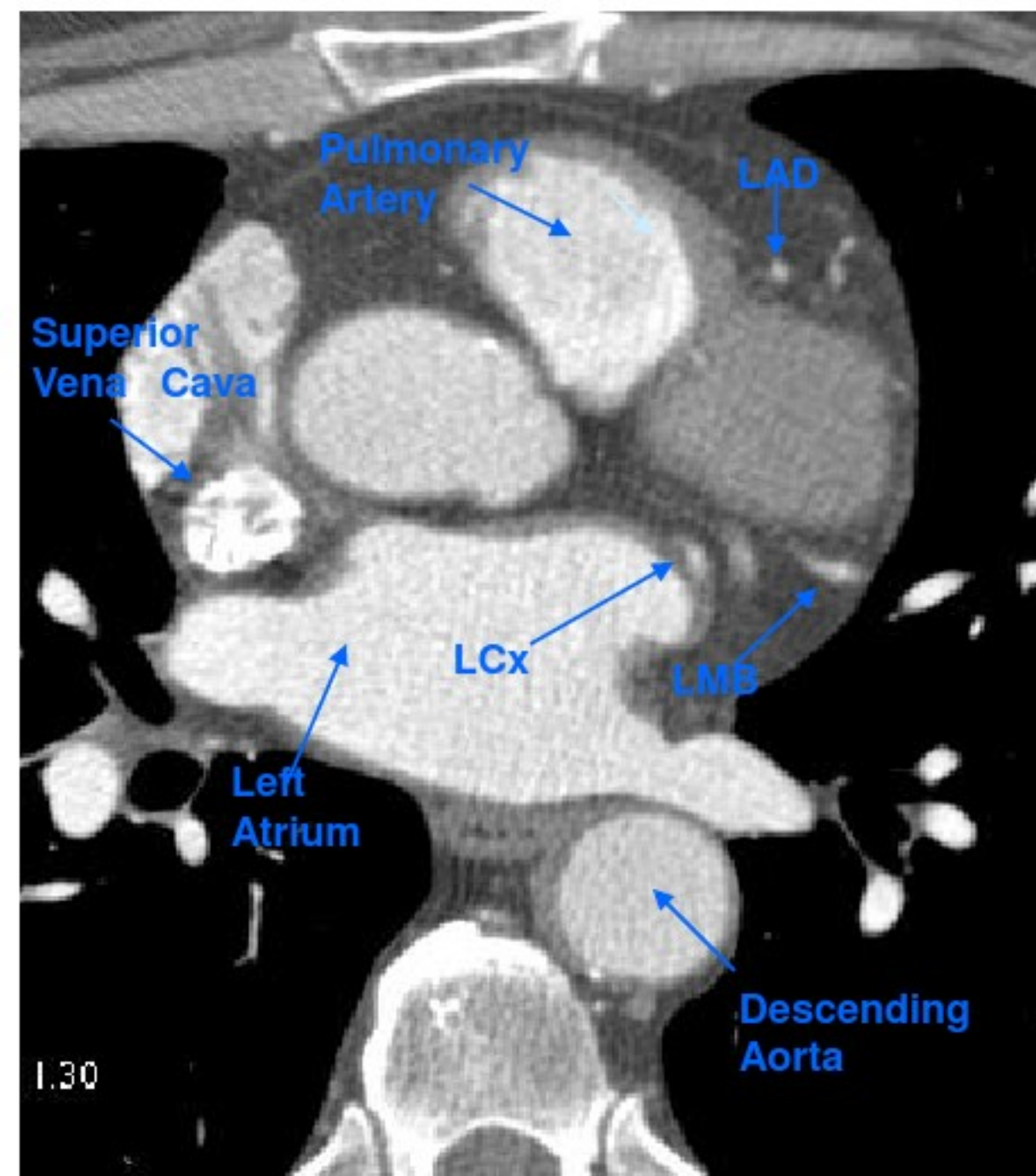

CT增强图象

Cardiac Anatomy

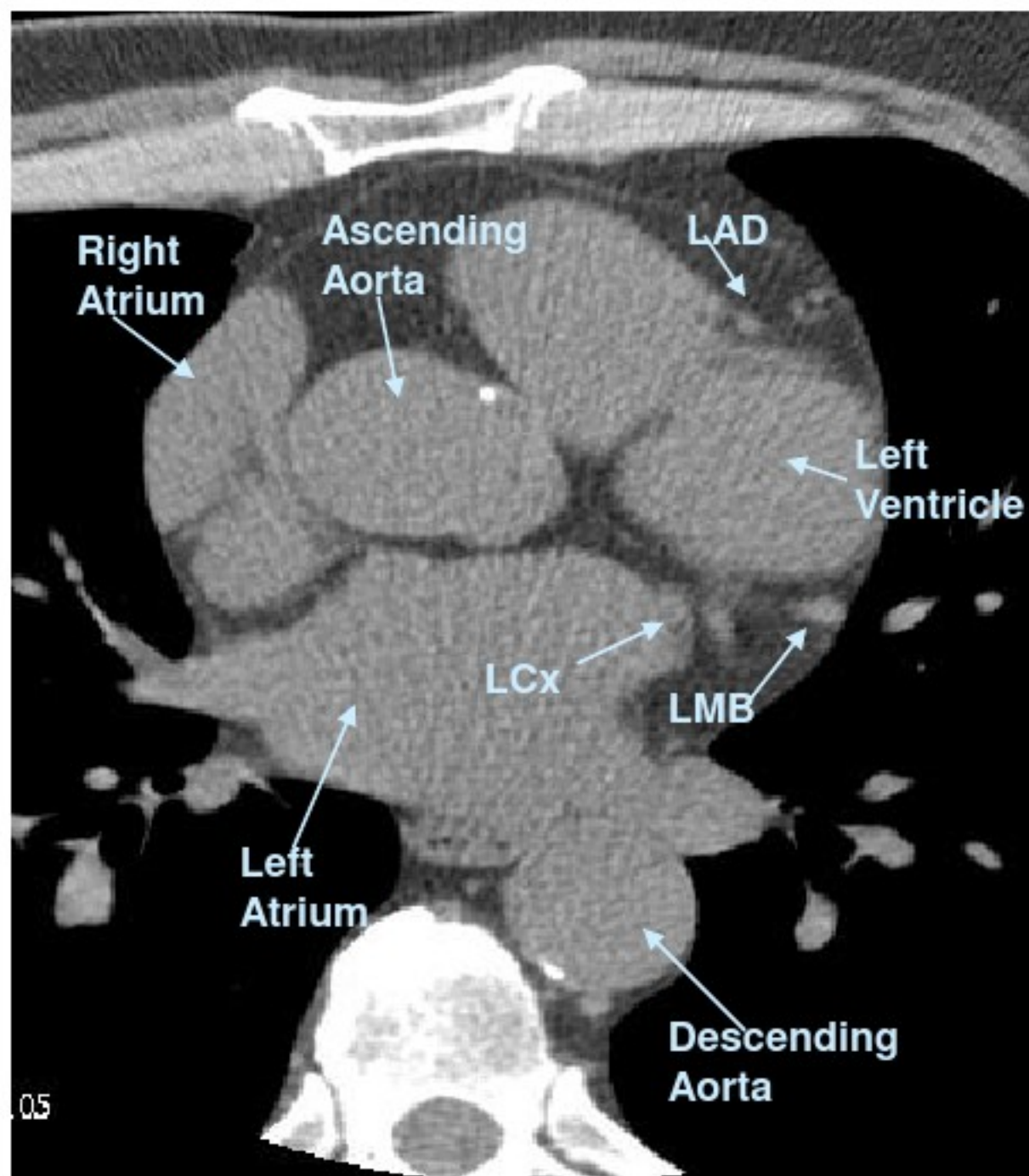

CT平扫图象

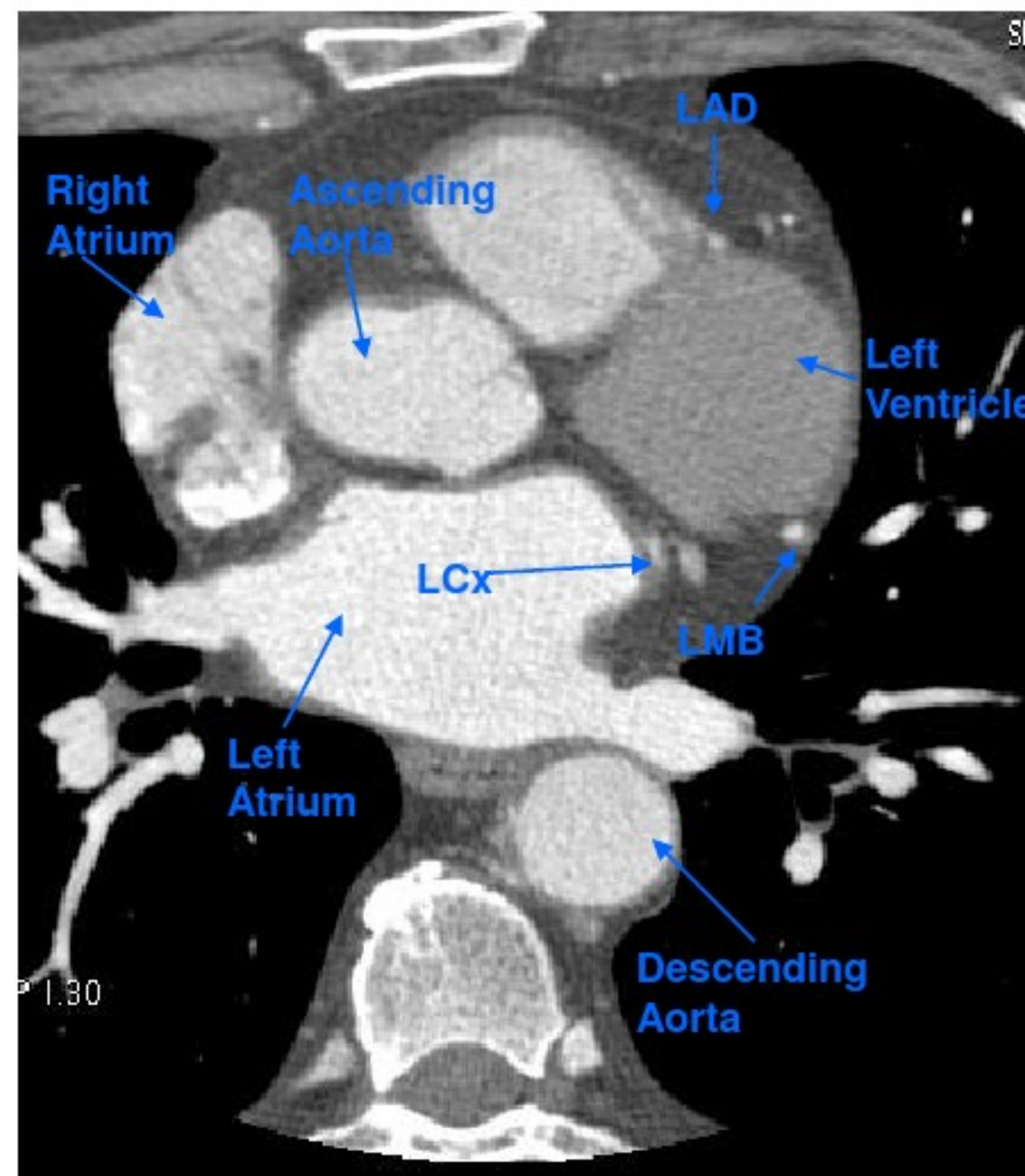

CT增强图象

Cardiac Anatomy

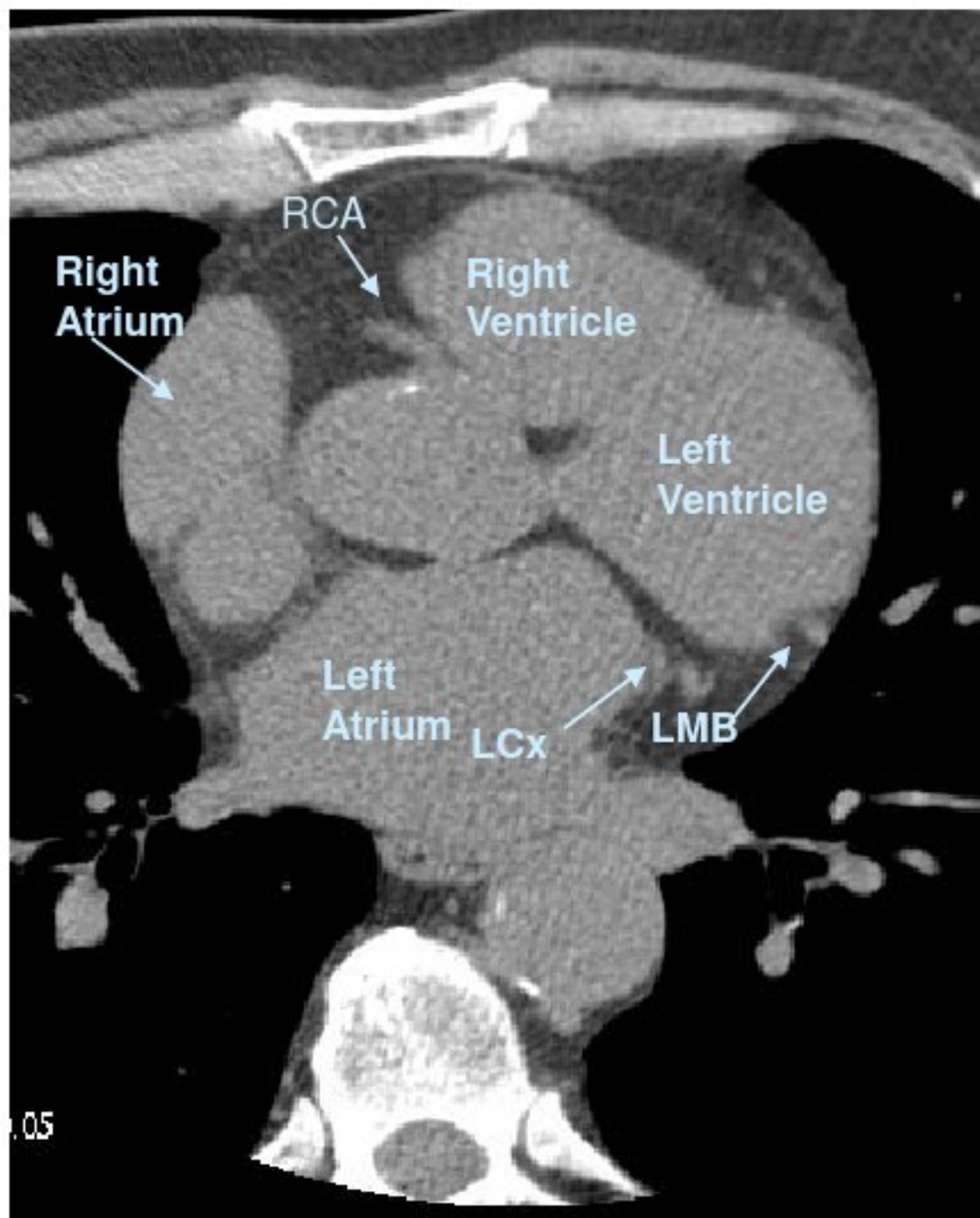

CT平扫图象

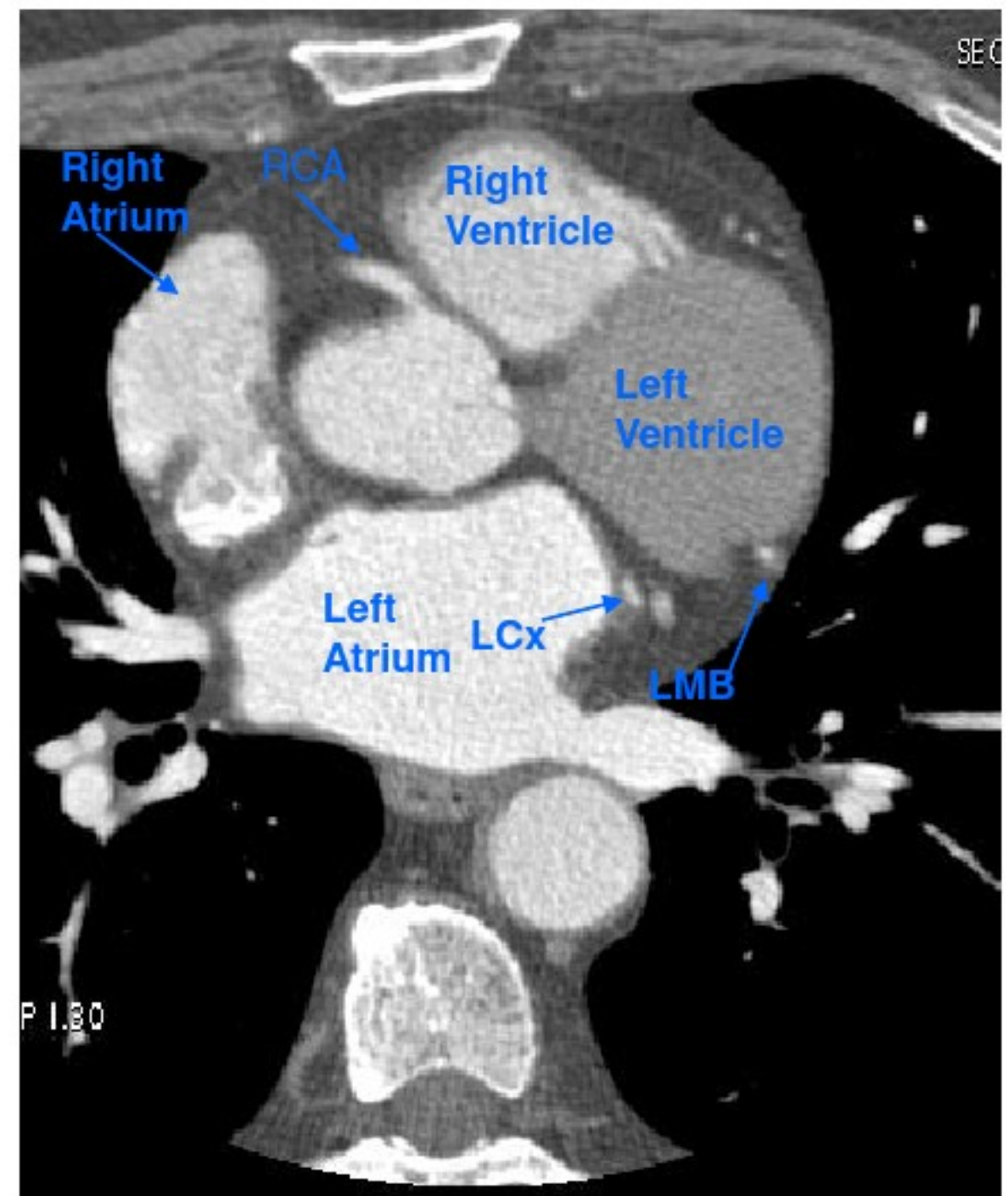

CT增强图象

Cardiac Anatomy

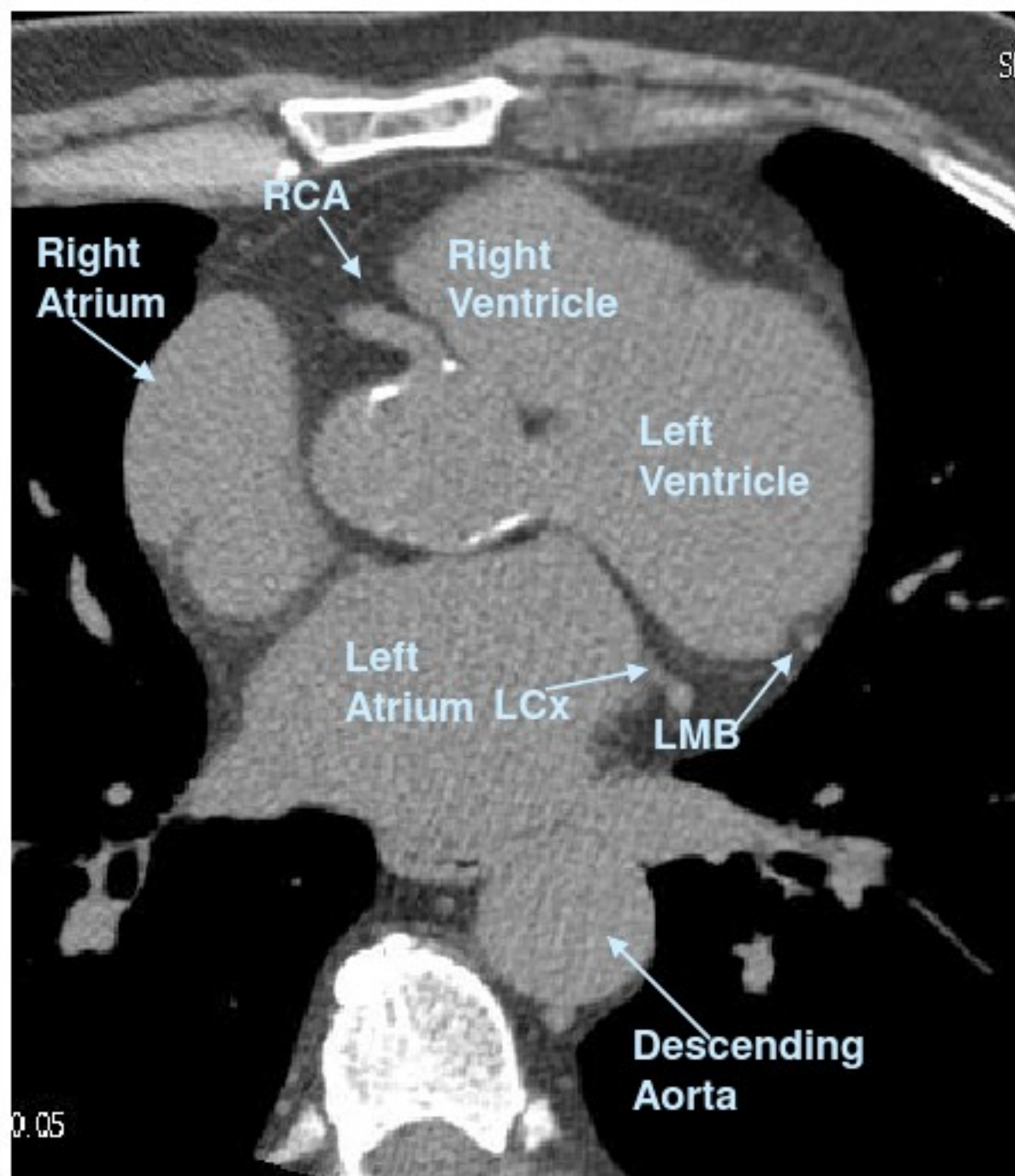

CT平扫图象

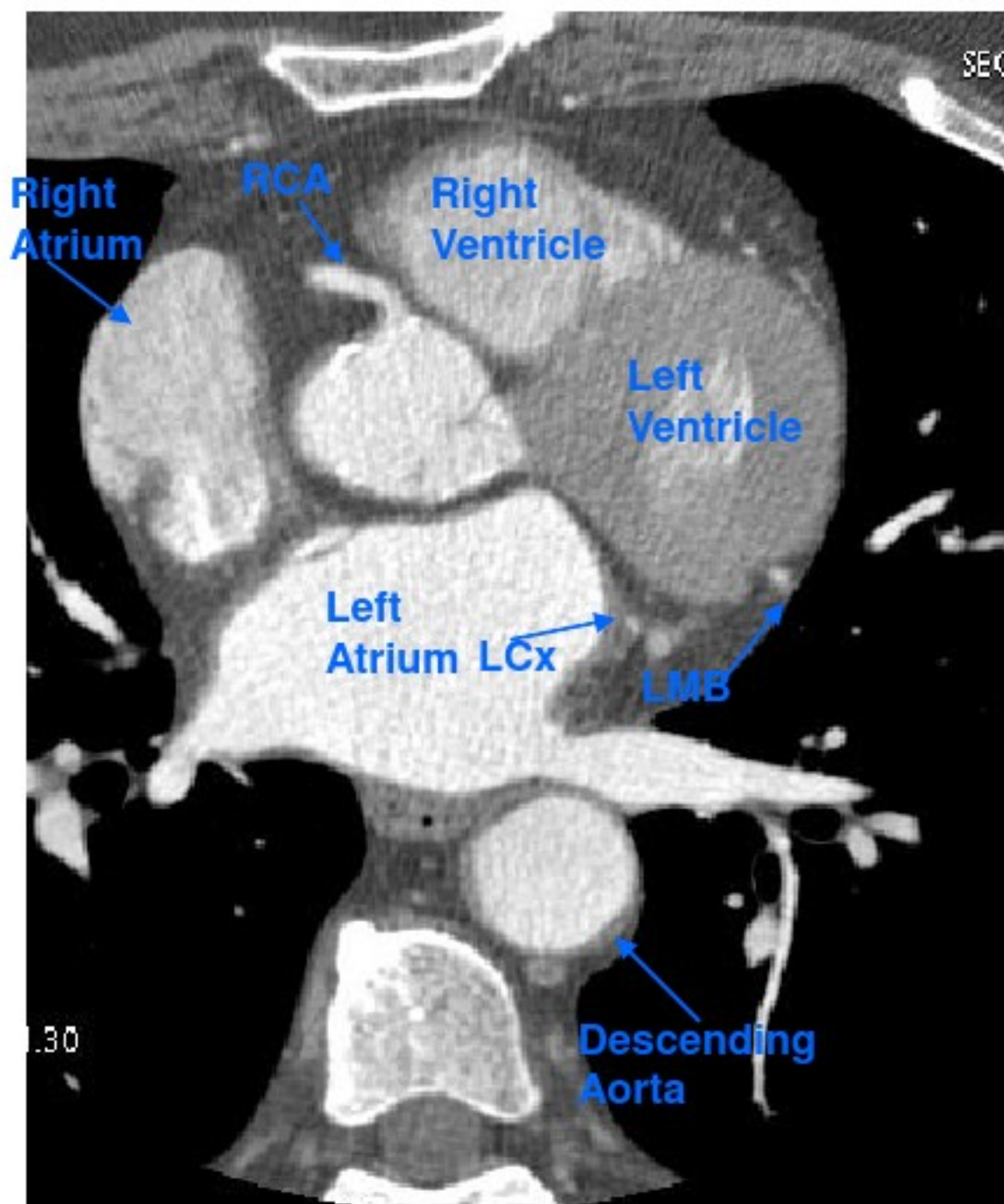

CT增强图象

Cardiac Anatomy

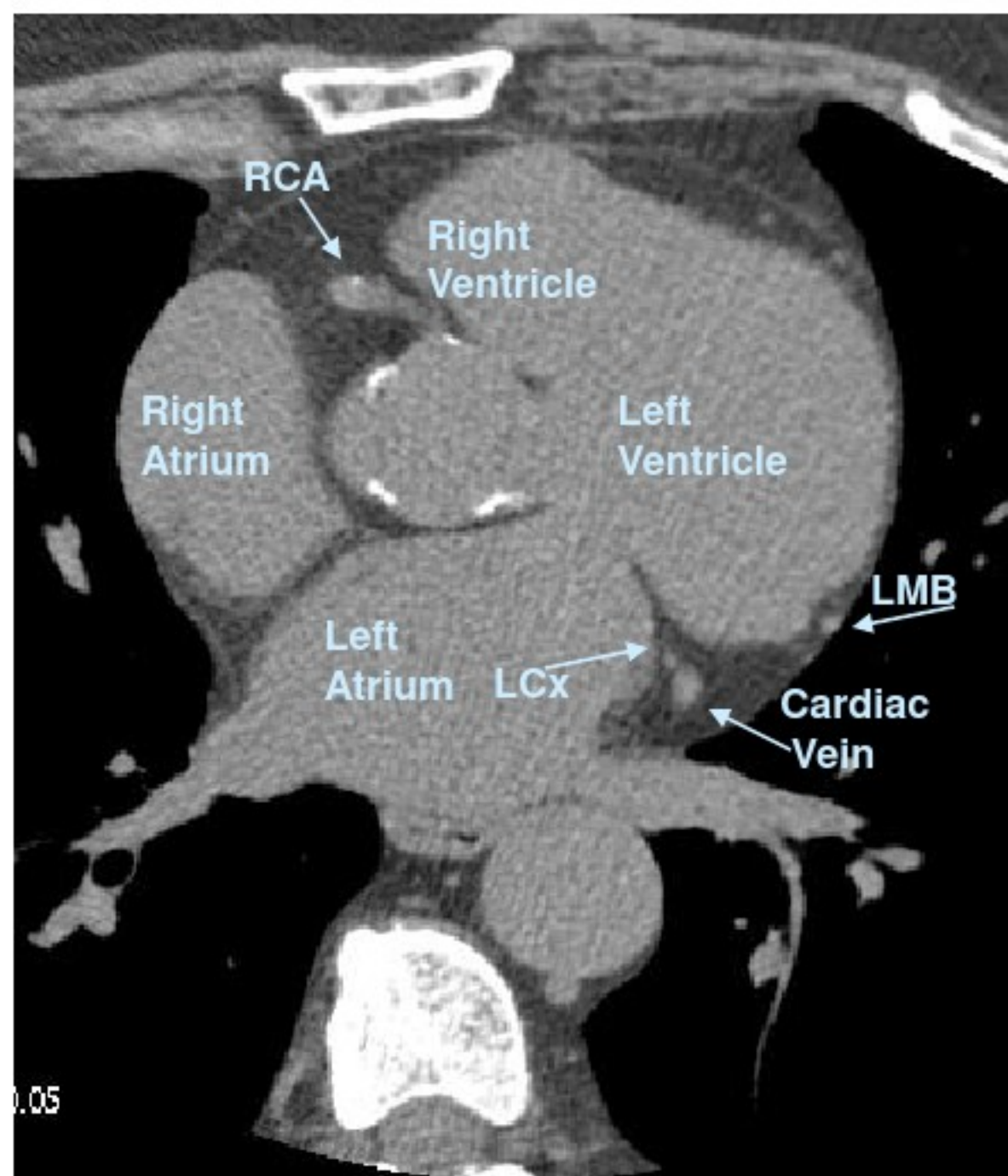

CT平扫图象

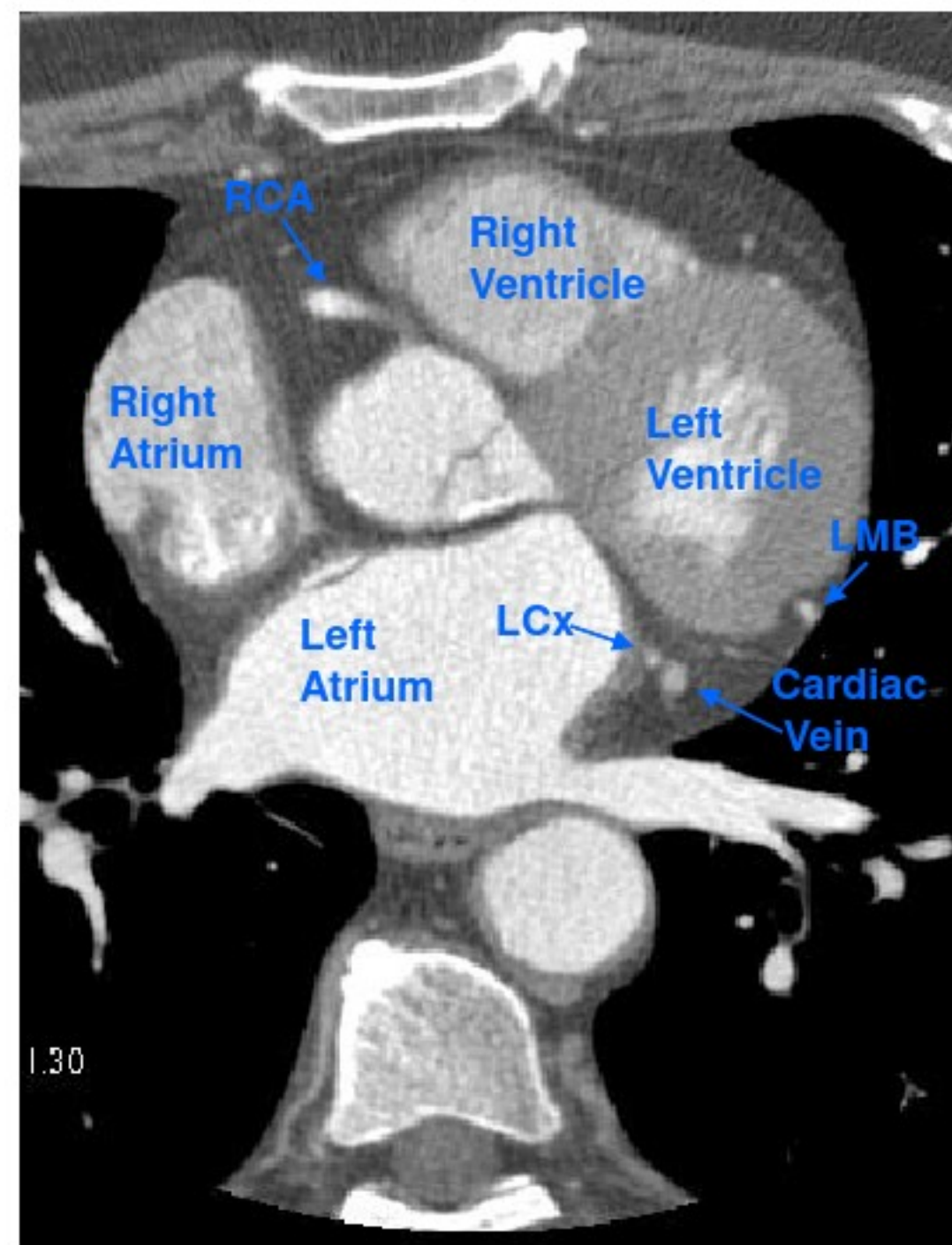

CT增强图象

Cardiac Anatomy

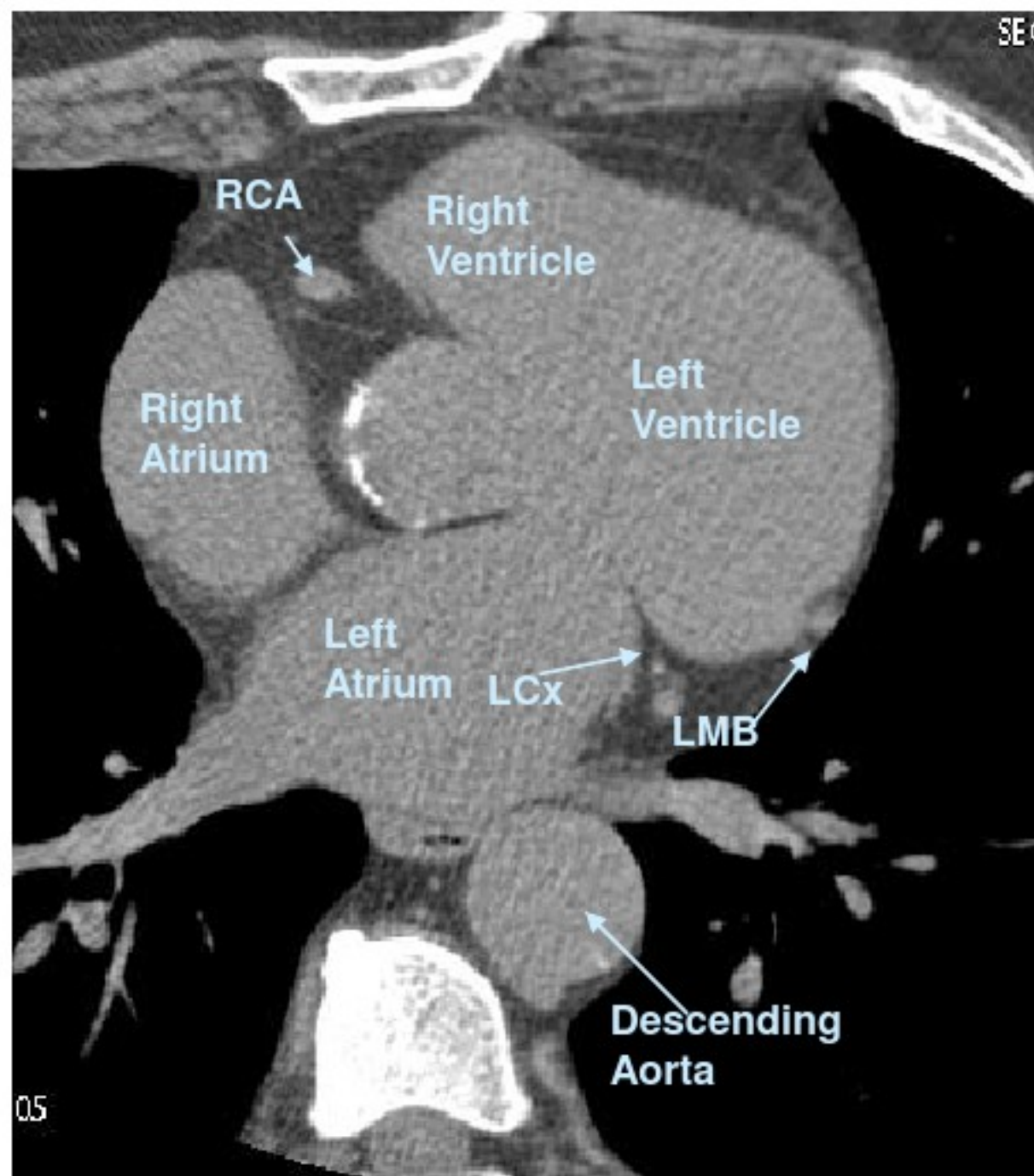

CT平扫图象

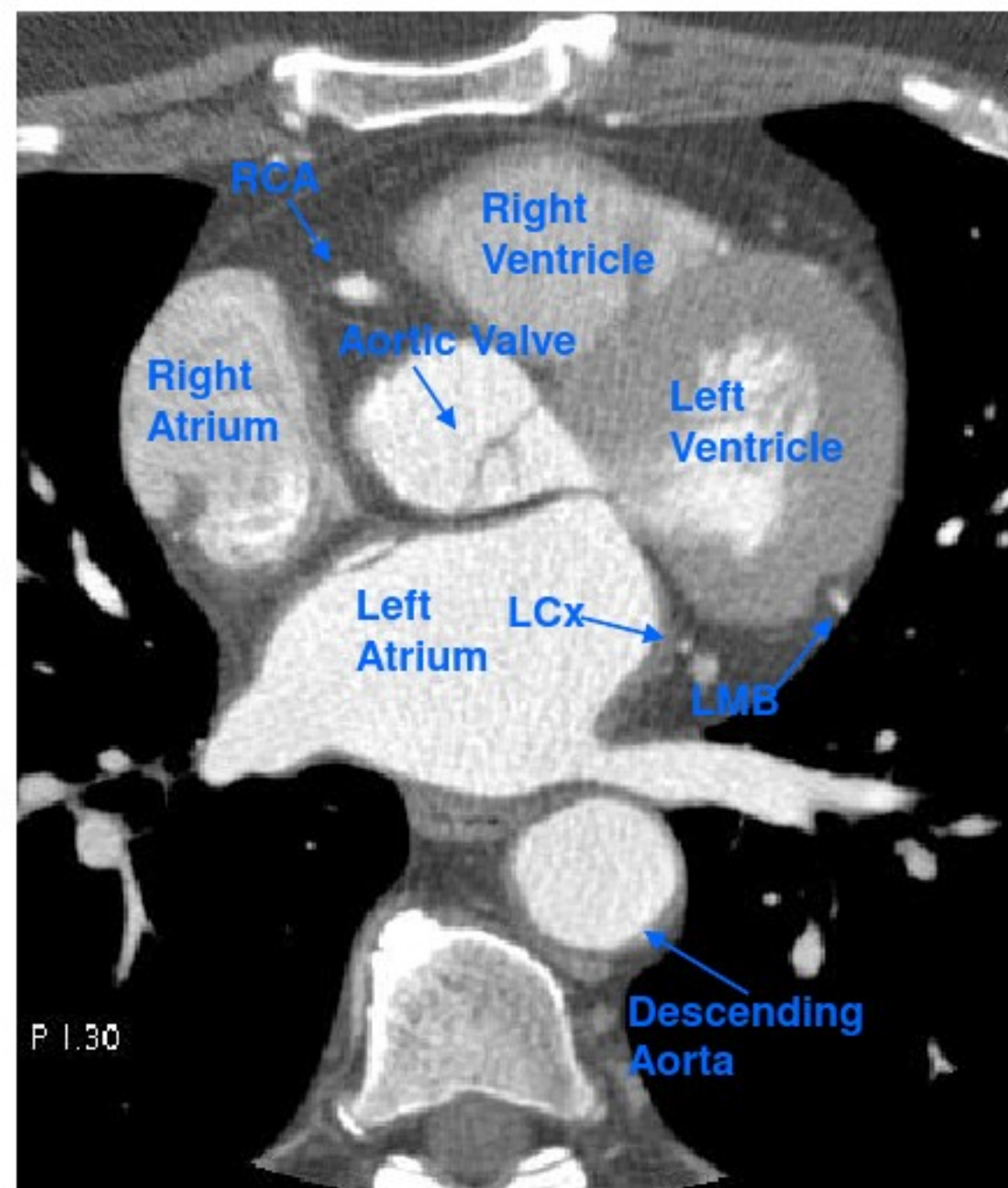

CT增强图象

Cardiac Anatomy

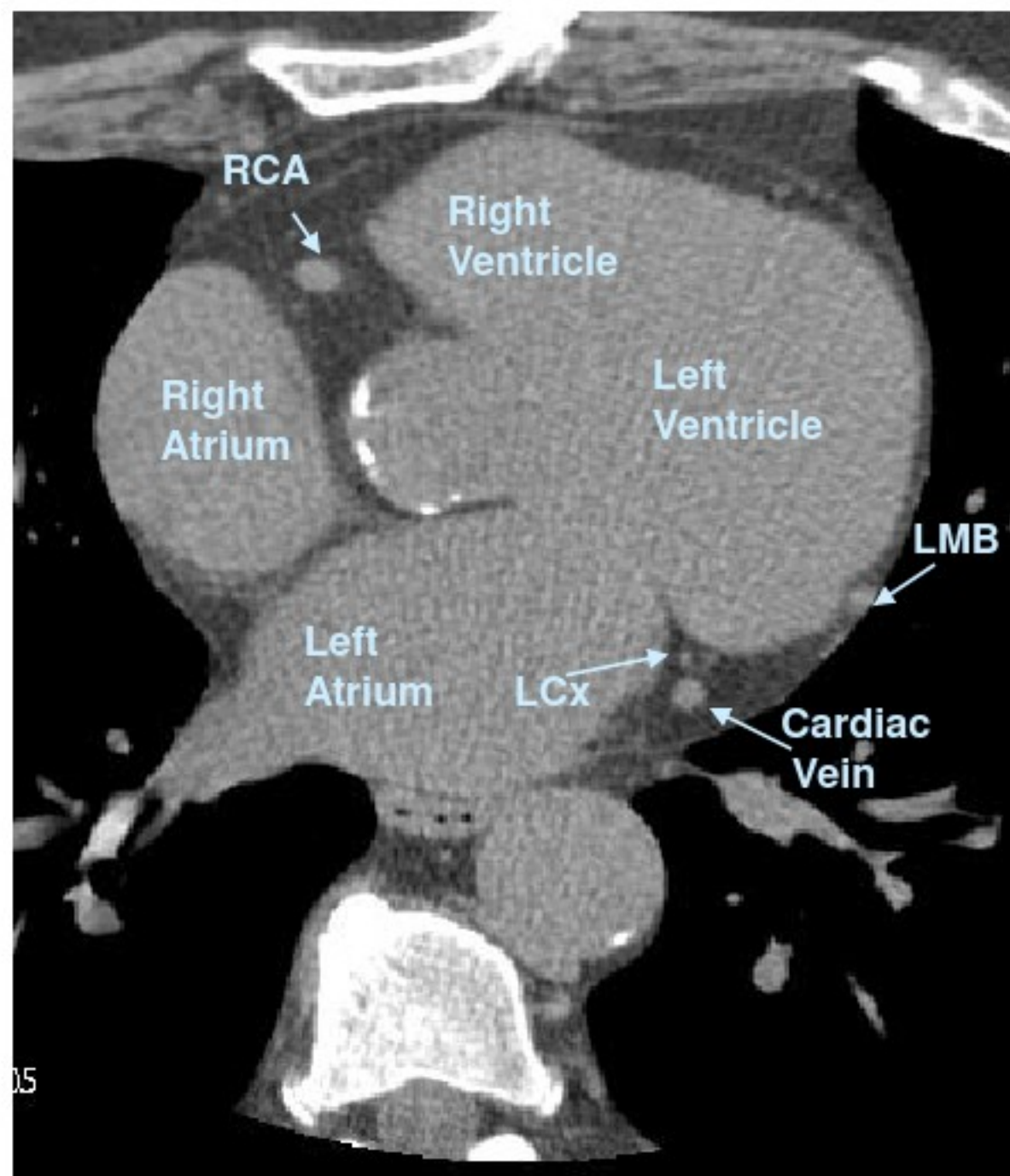

CT平扫图象

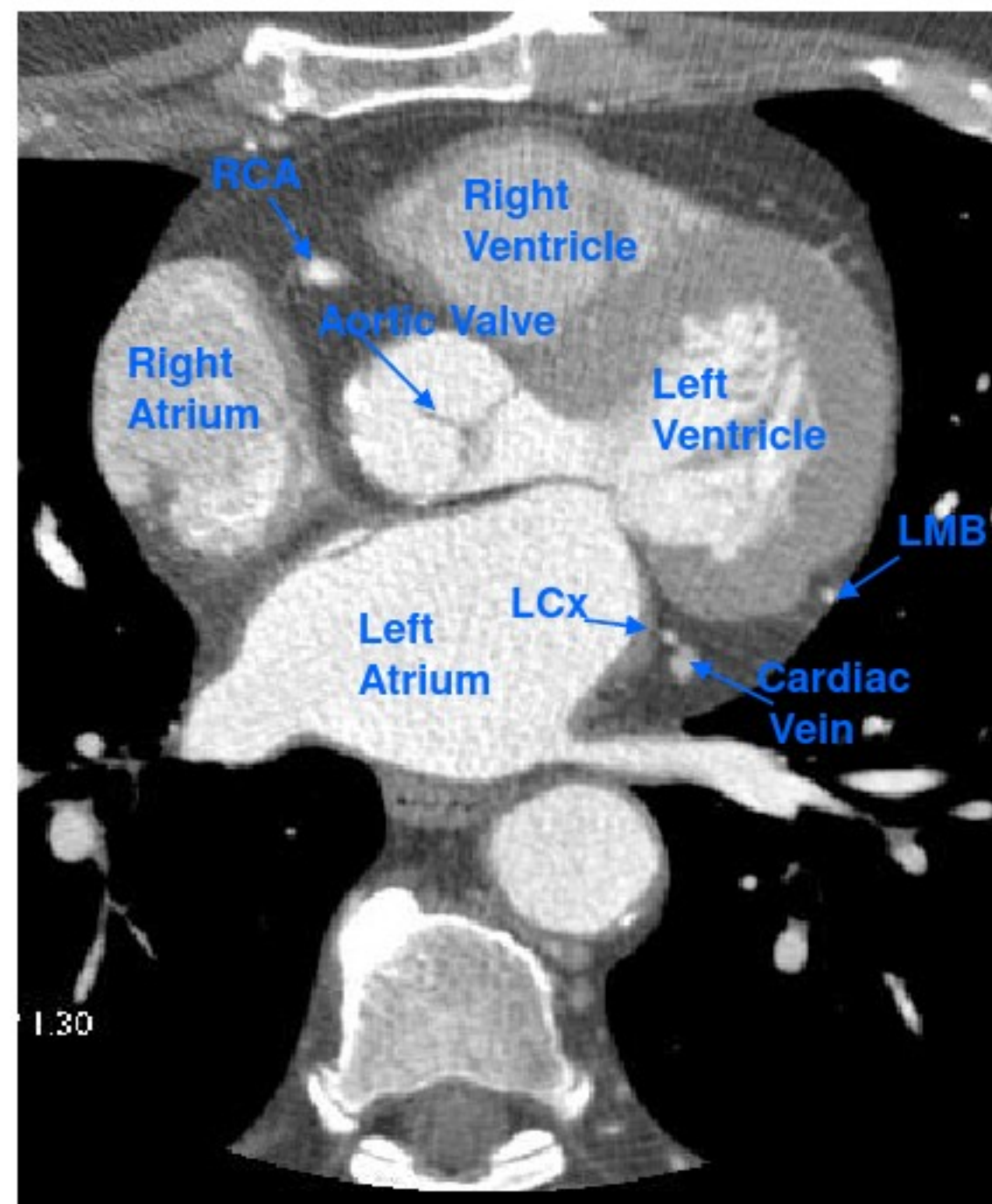

CT增强图象

Cardiac Anatomy

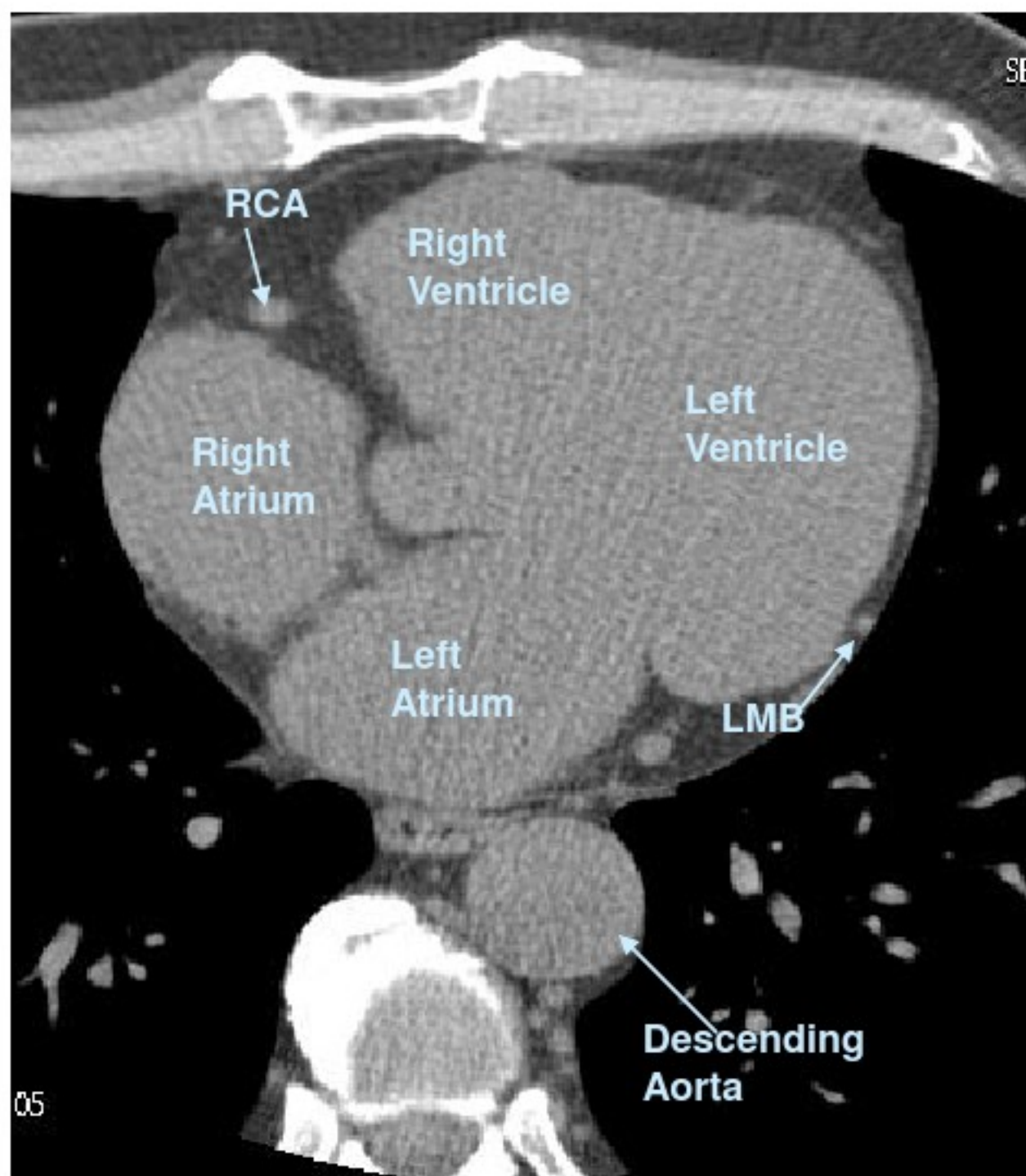

CT平扫图象

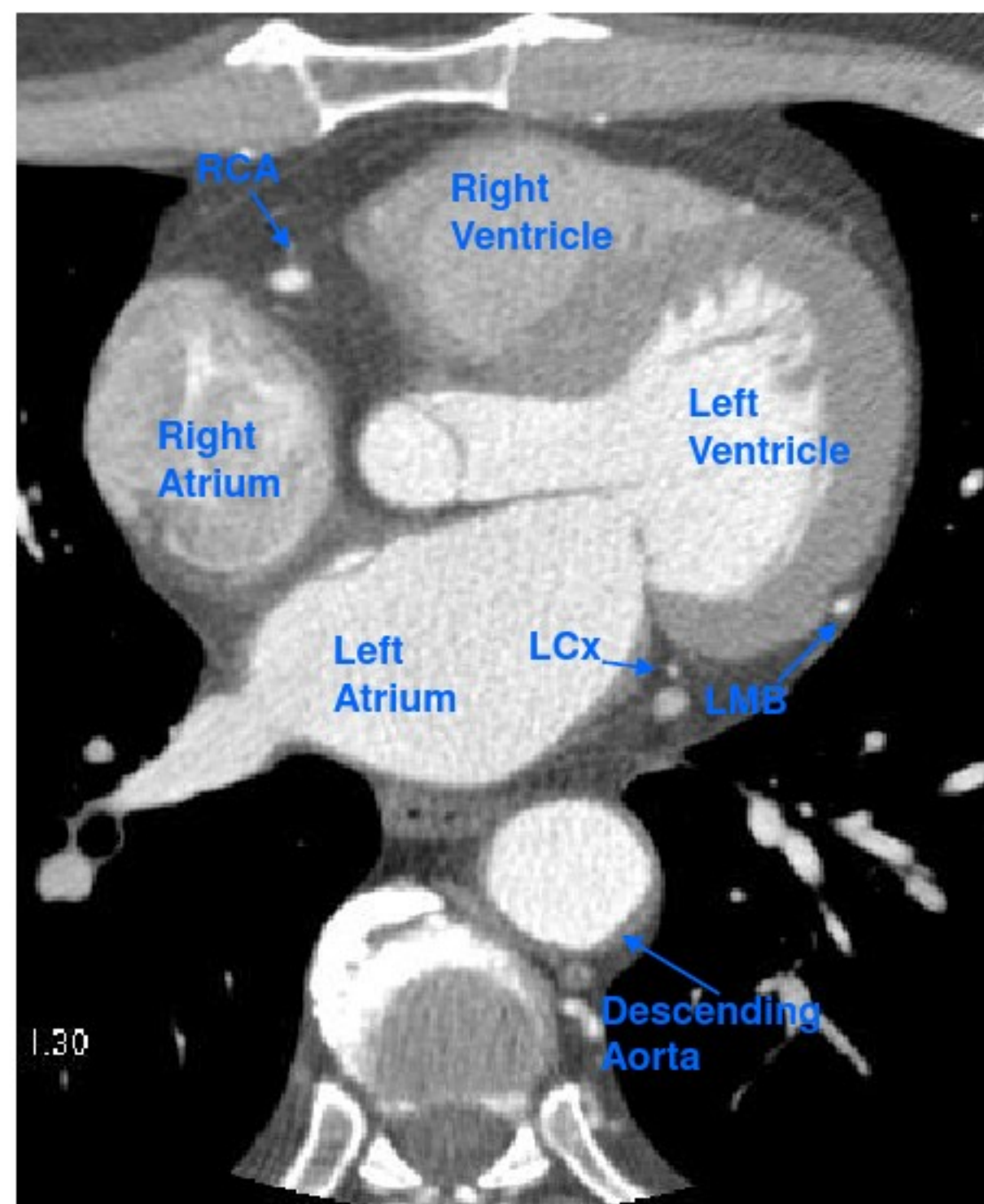

CT增强图象

Cardiac Anatomy

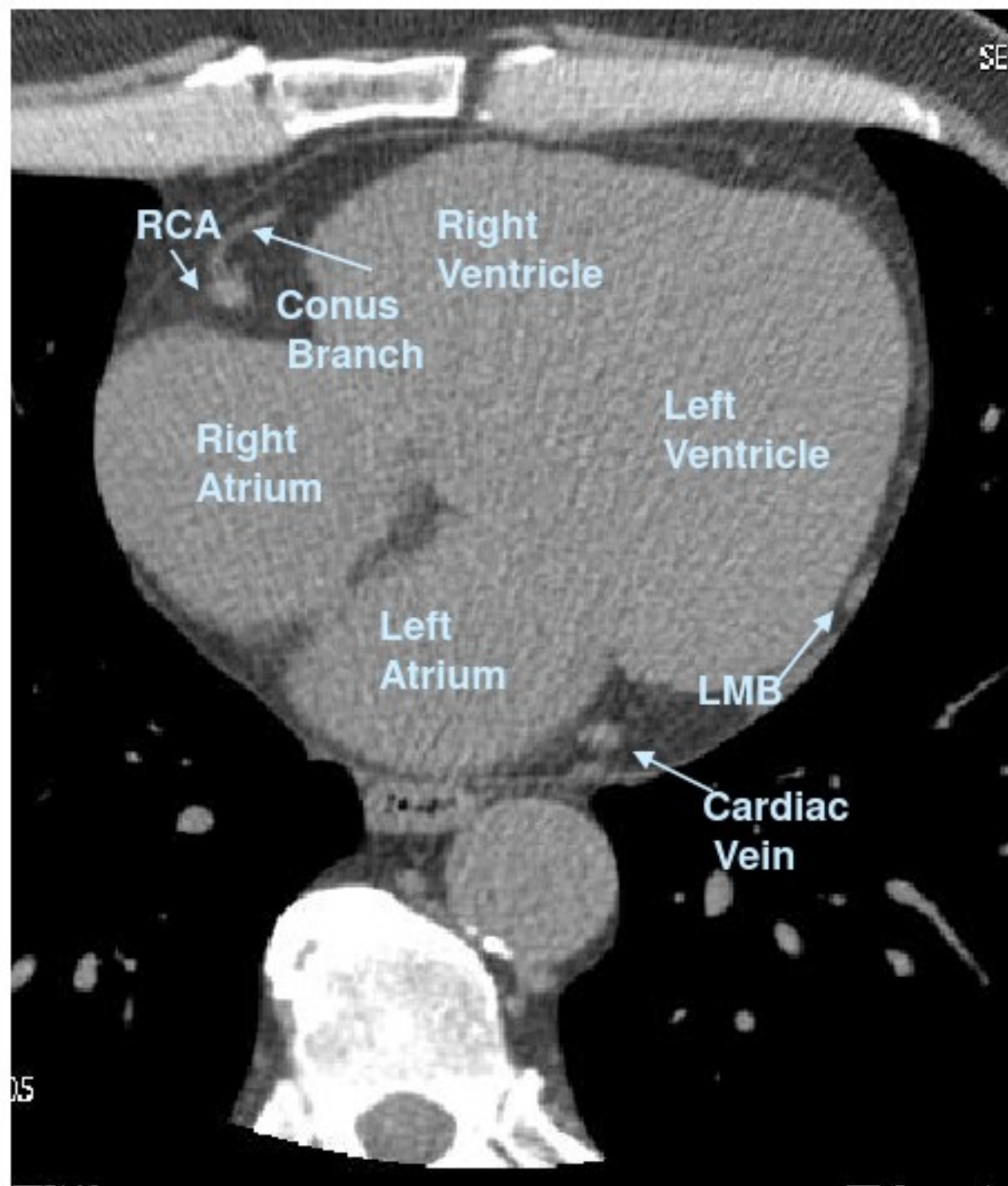

CT平扫图象

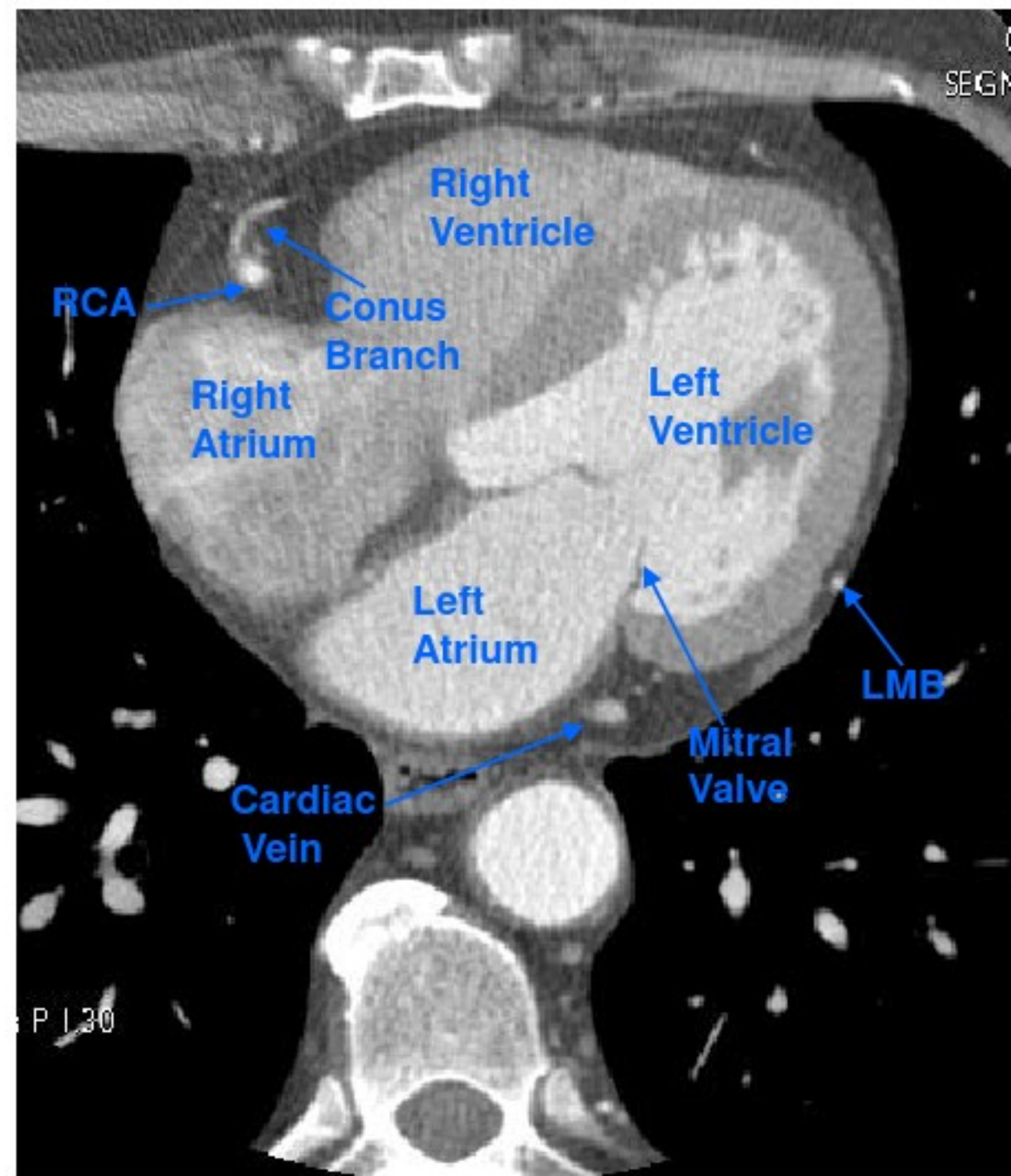

CT增强图象

Cardiac Anatomy

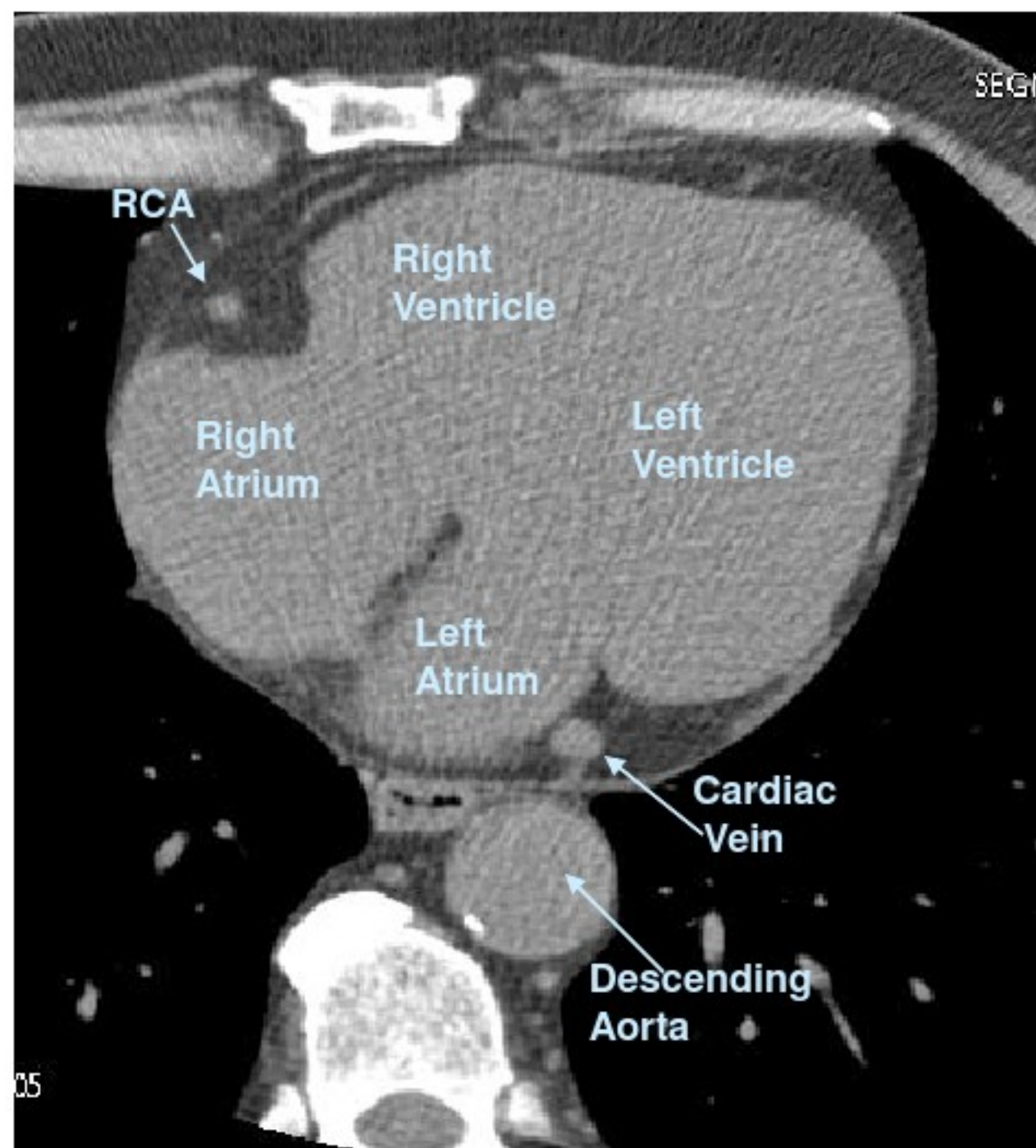

CT平扫图象

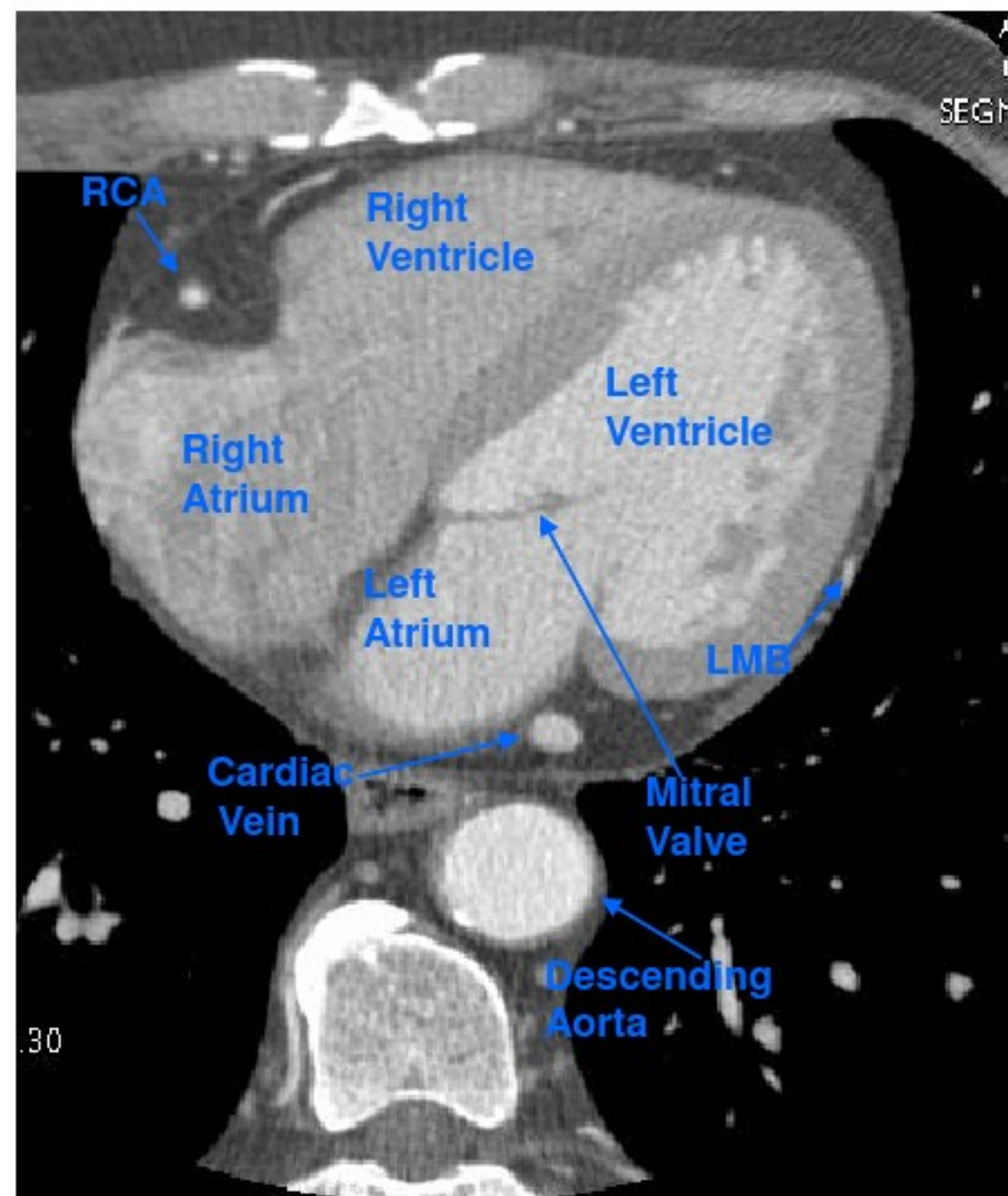

CT增强图象

Cardiac Anatomy

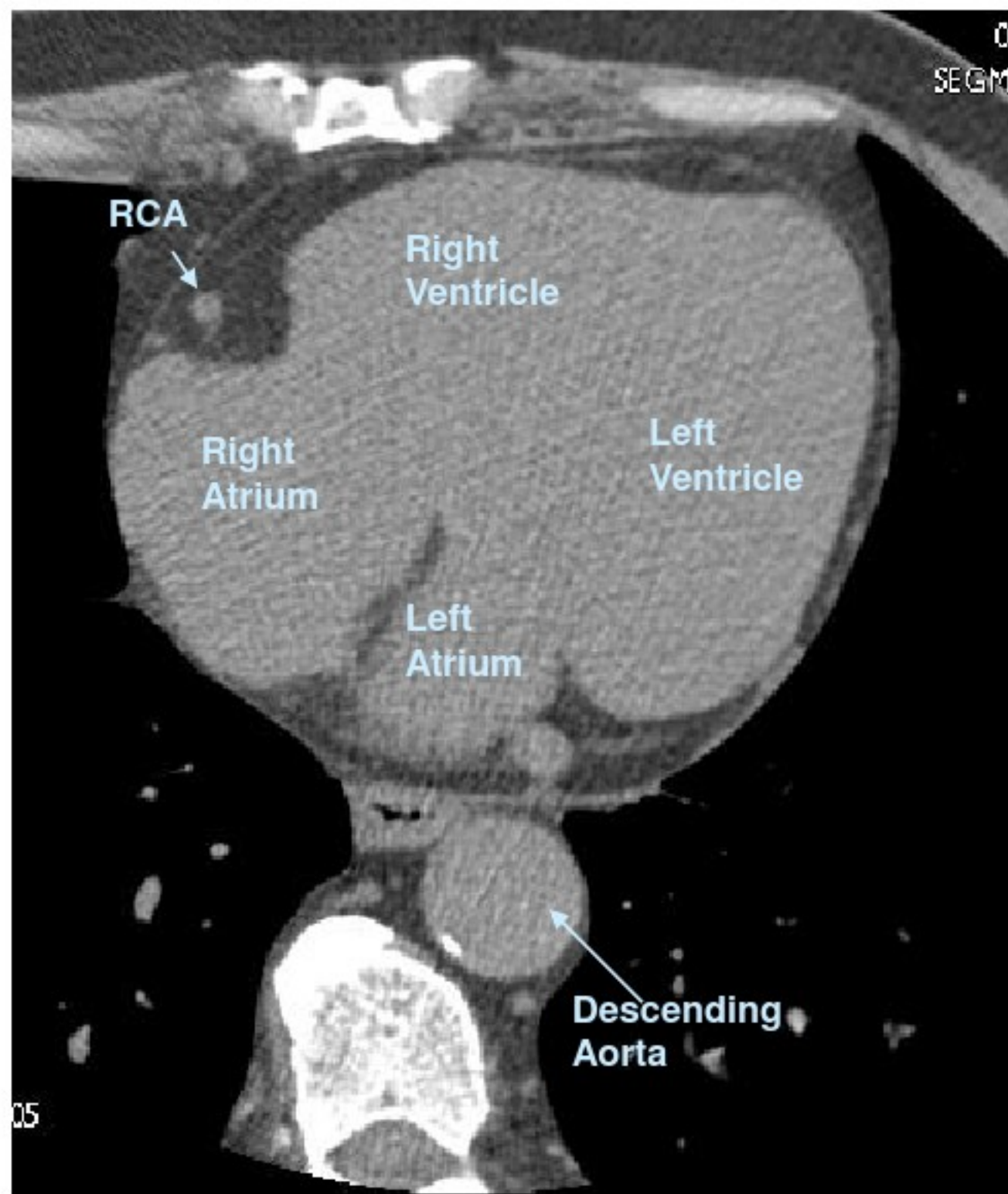

CT平扫图象

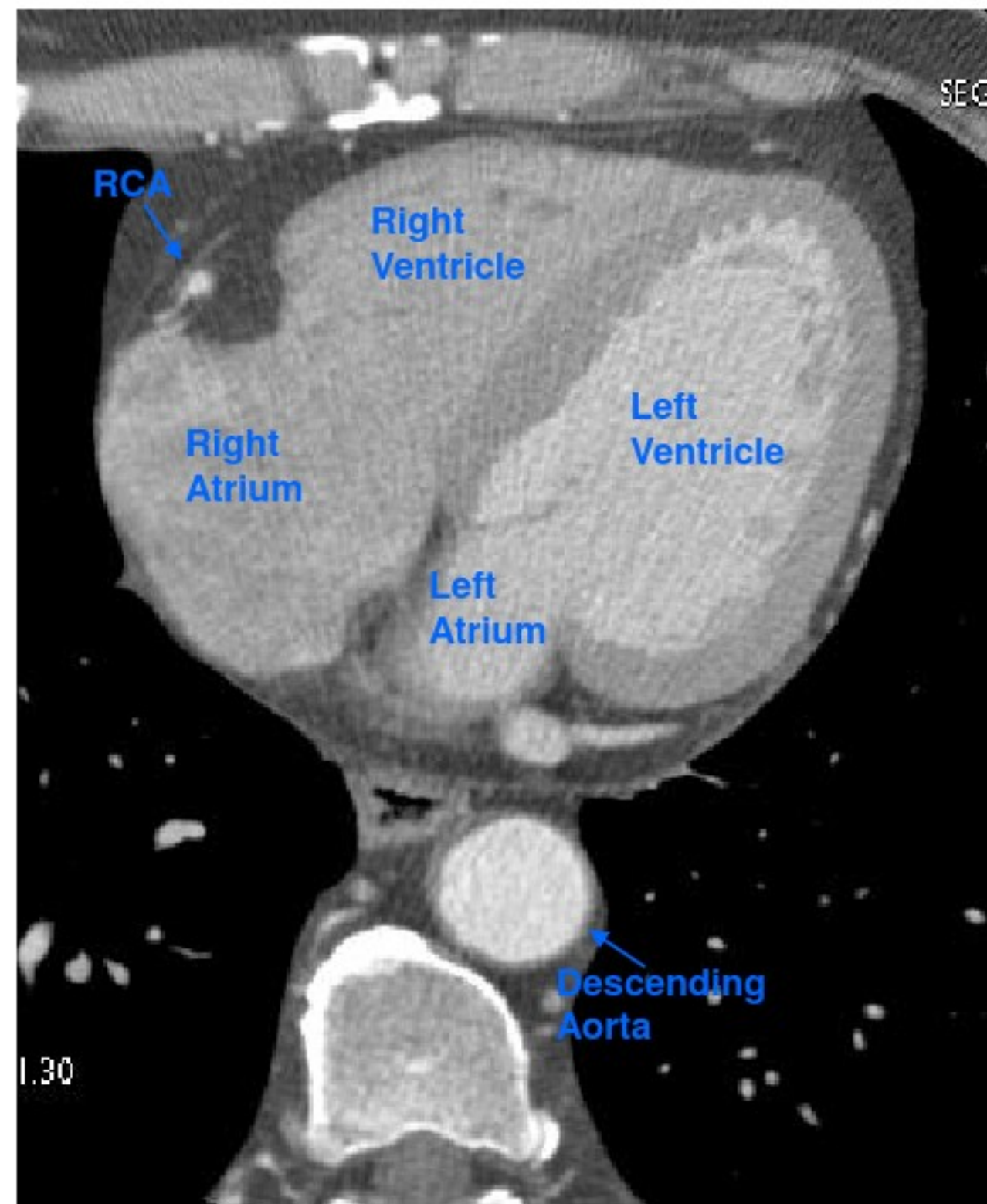

CT增强图象

Cardiac Anatomy

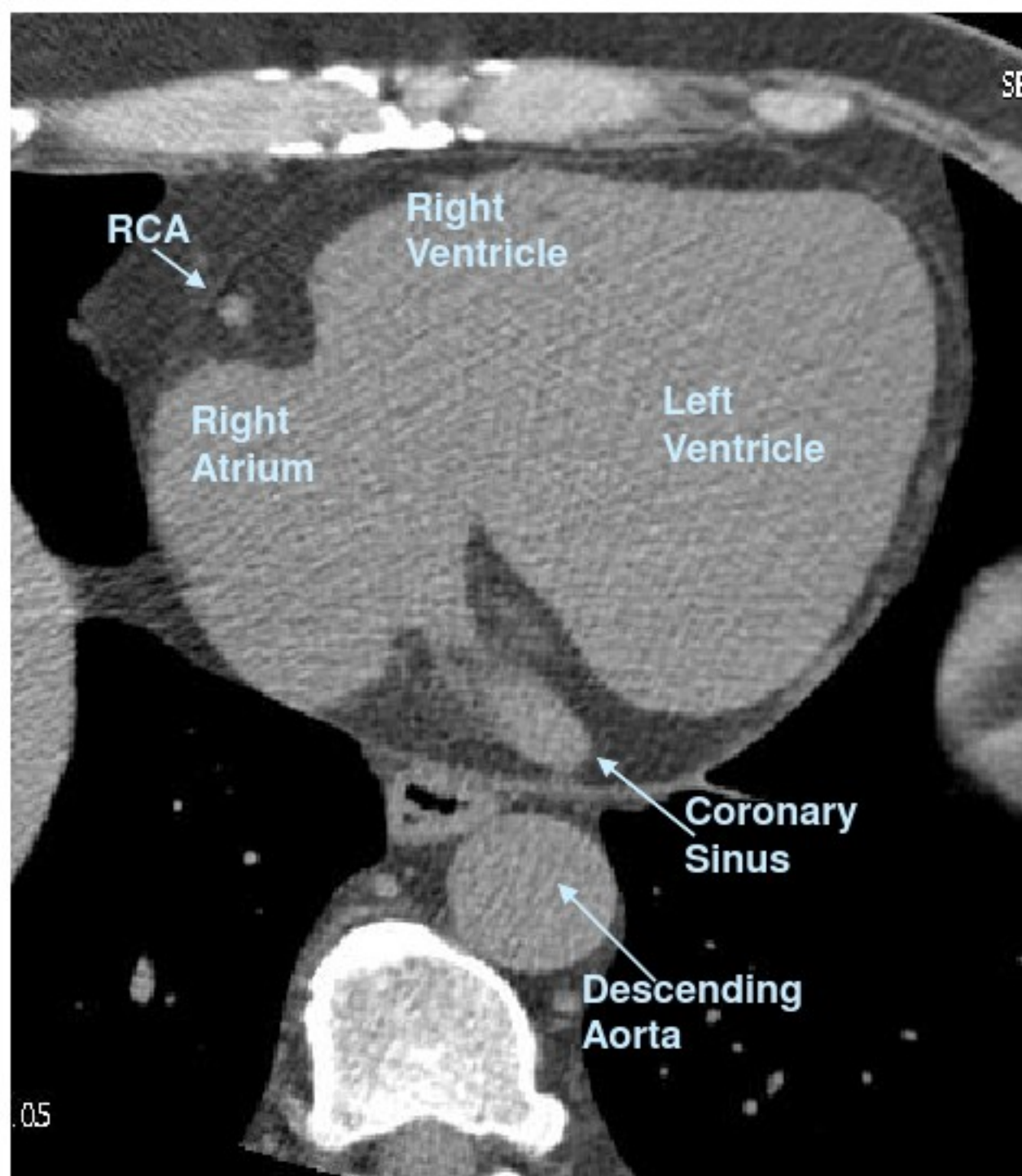

CT平扫图象

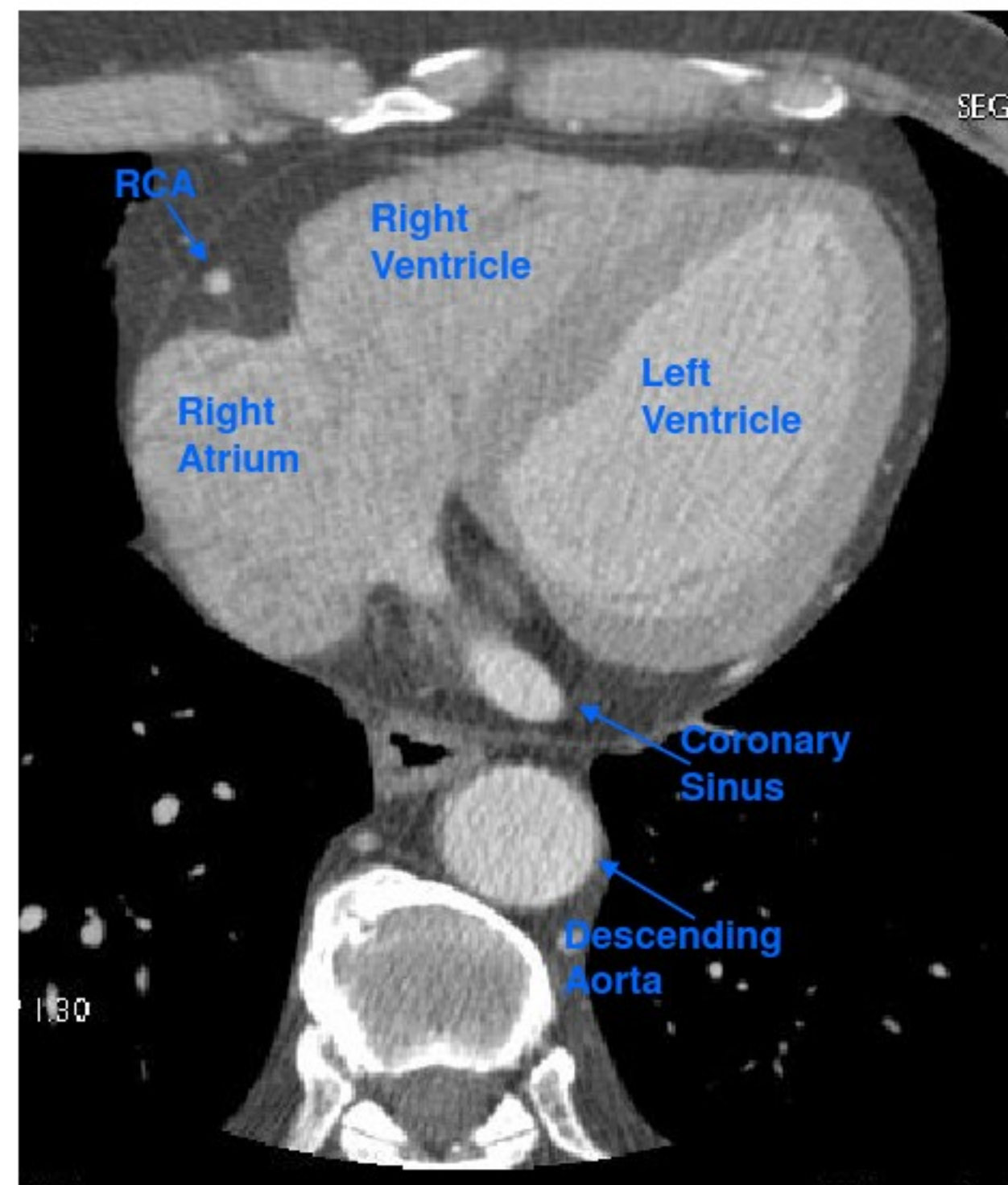

CT增强图象

Cardiac Anatomy

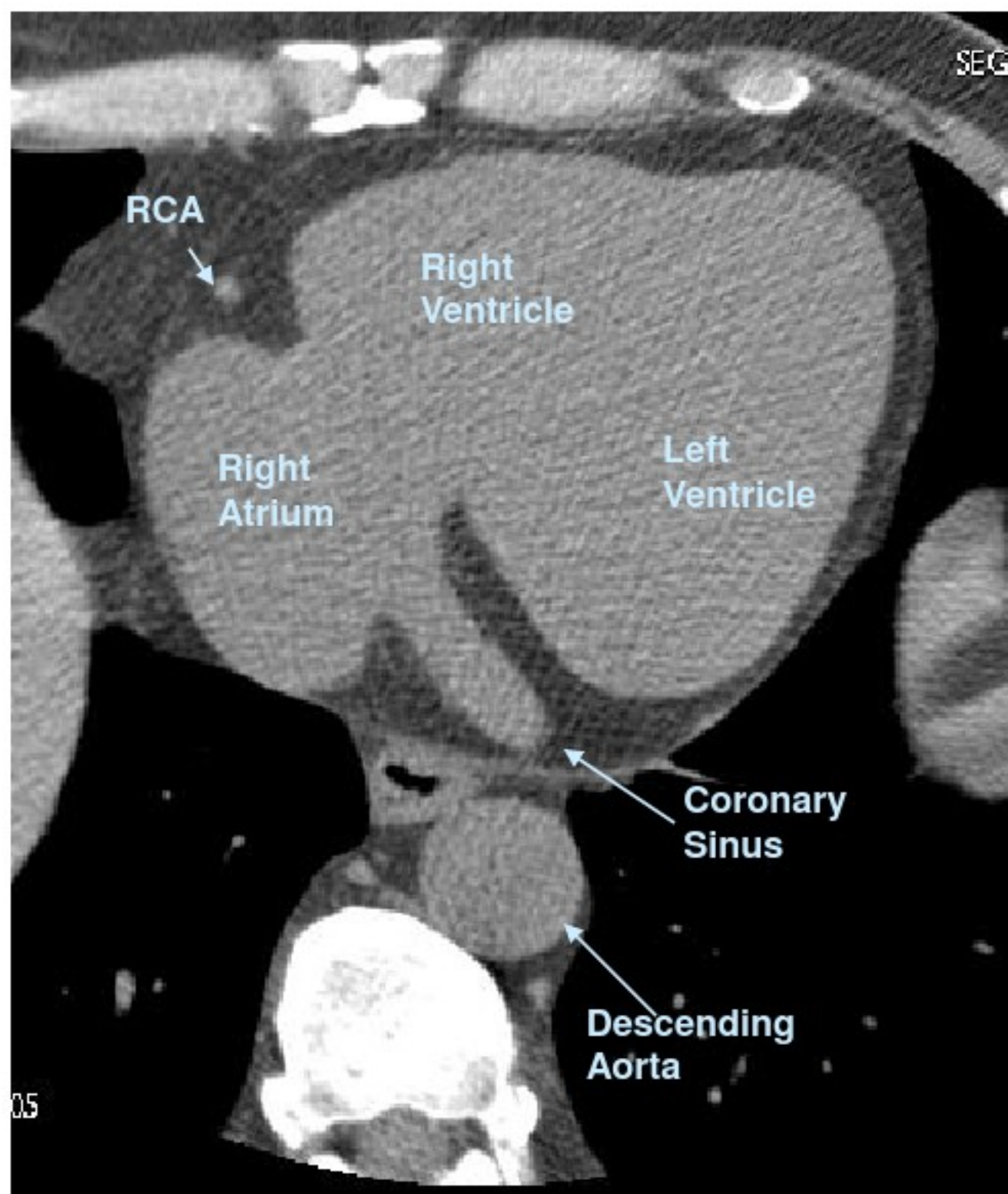

CT平扫图象

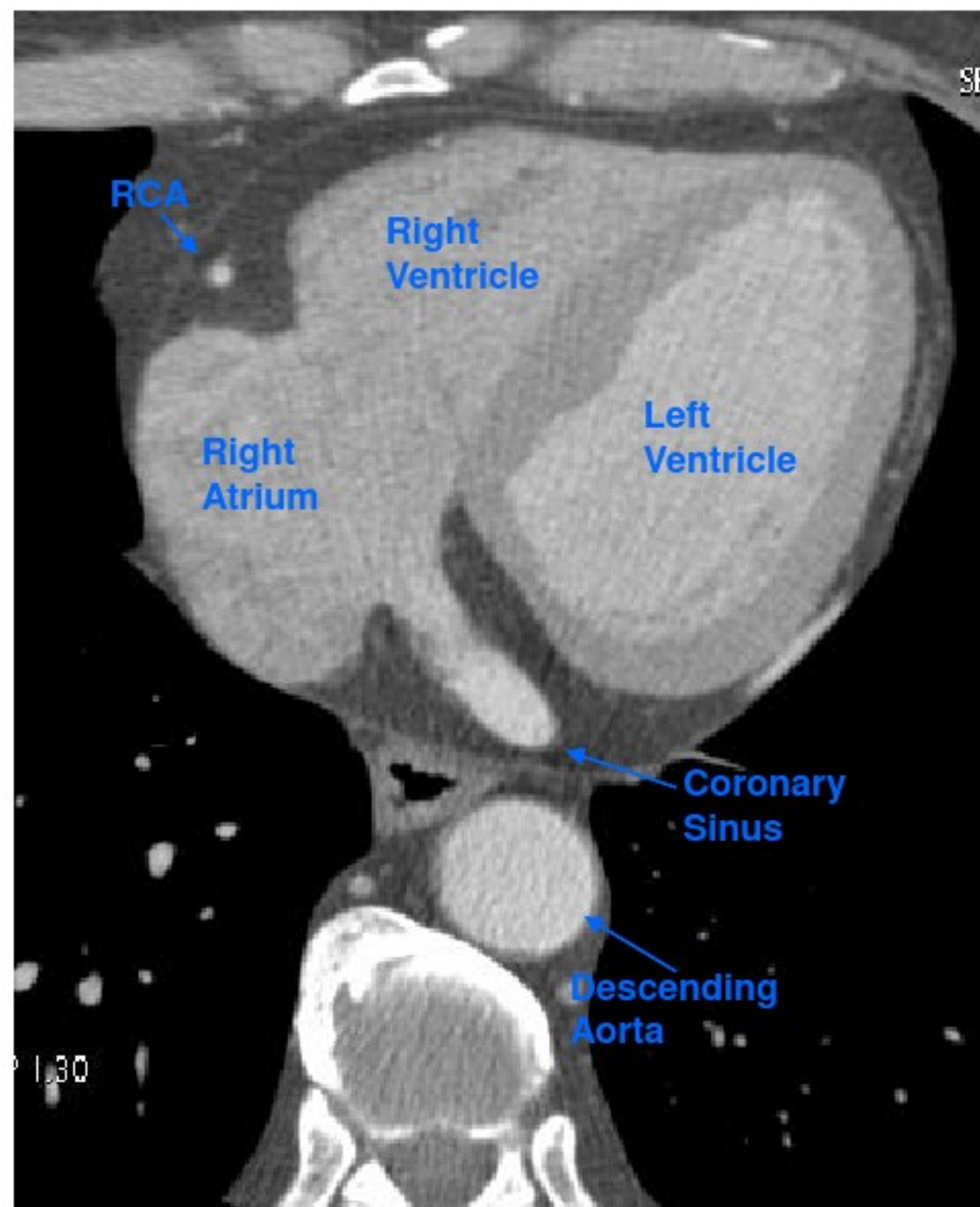

CT增强图象

Cardiac Anatomy

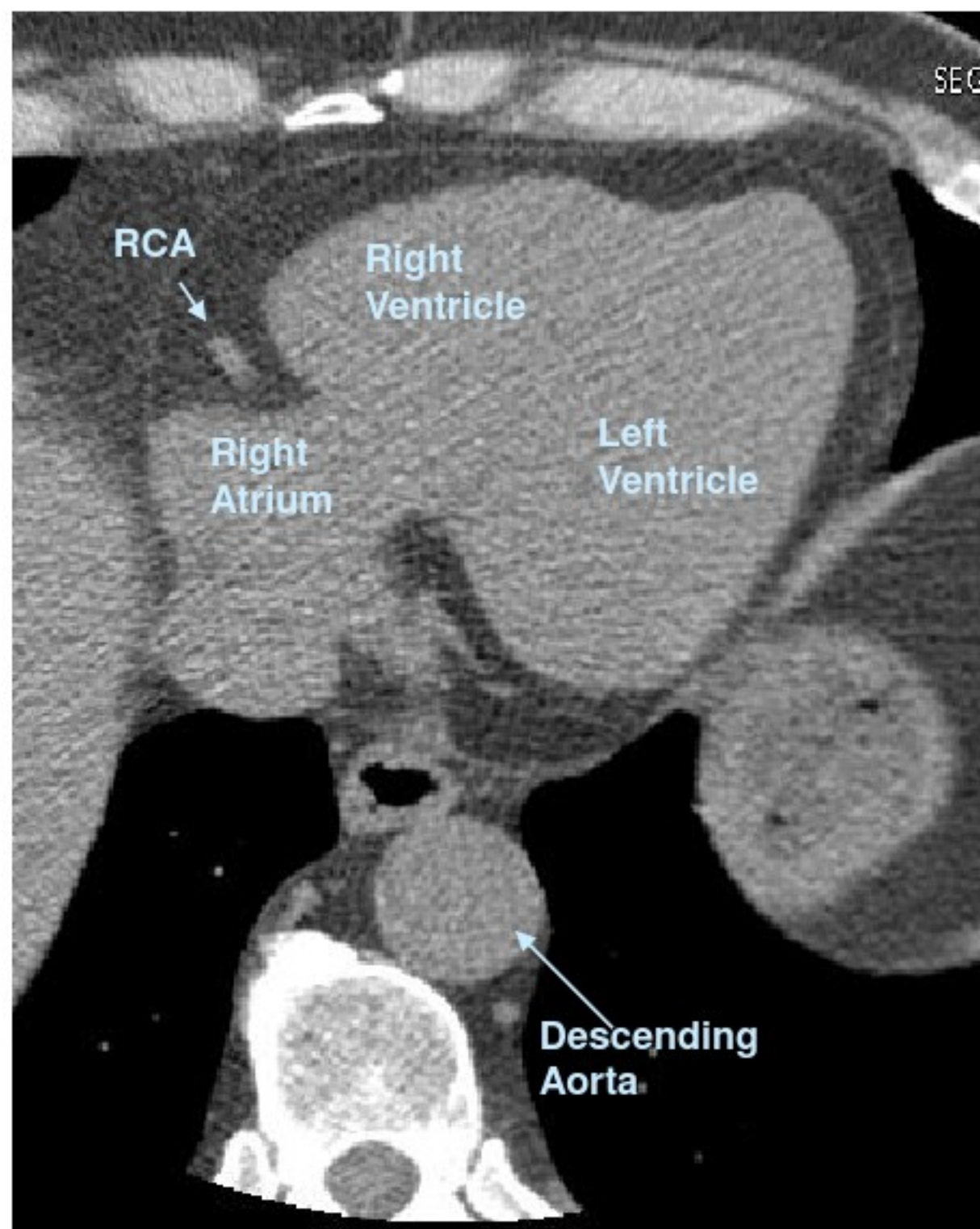

CT平扫图象

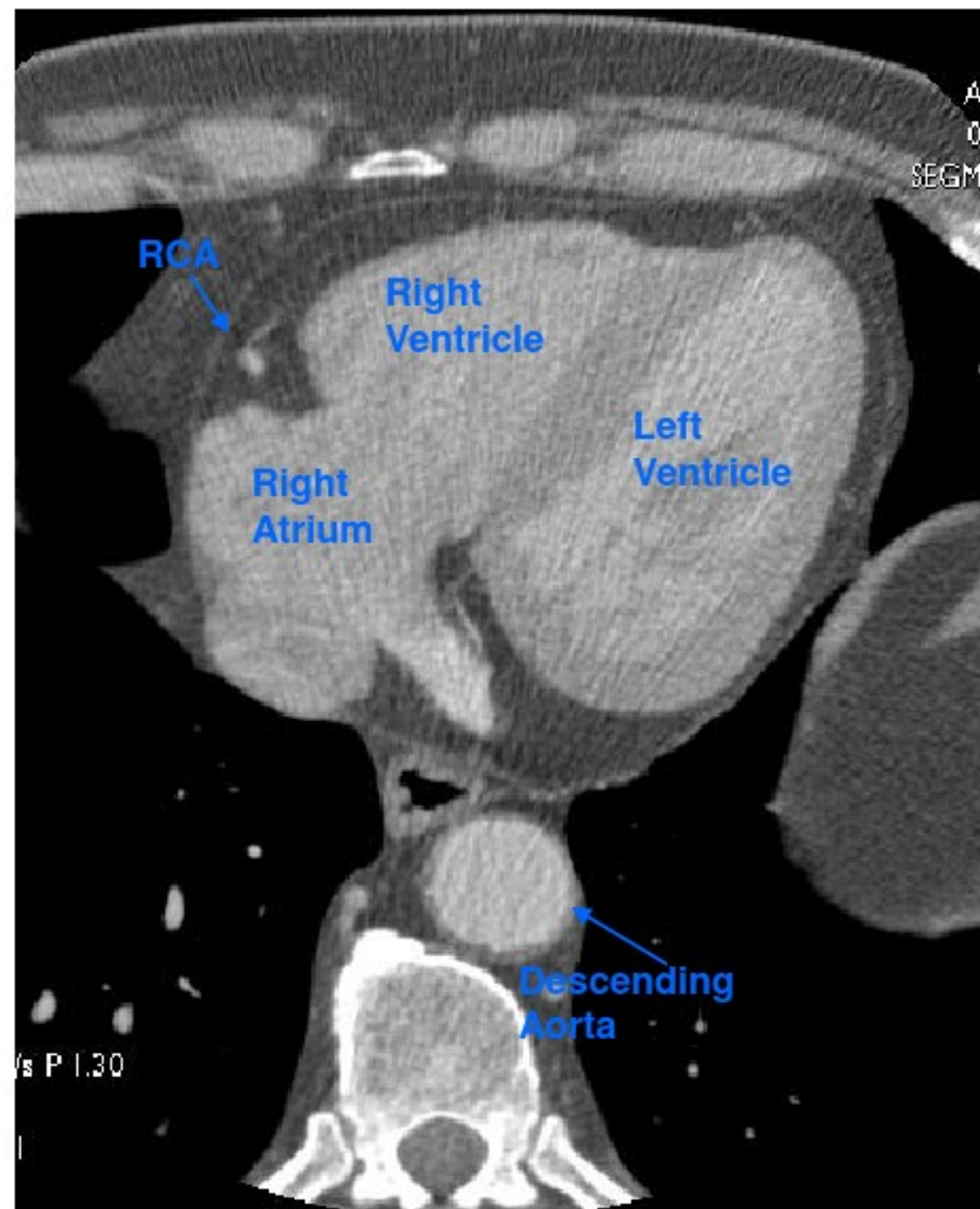

CT增强图象

Cardiac Anatomy

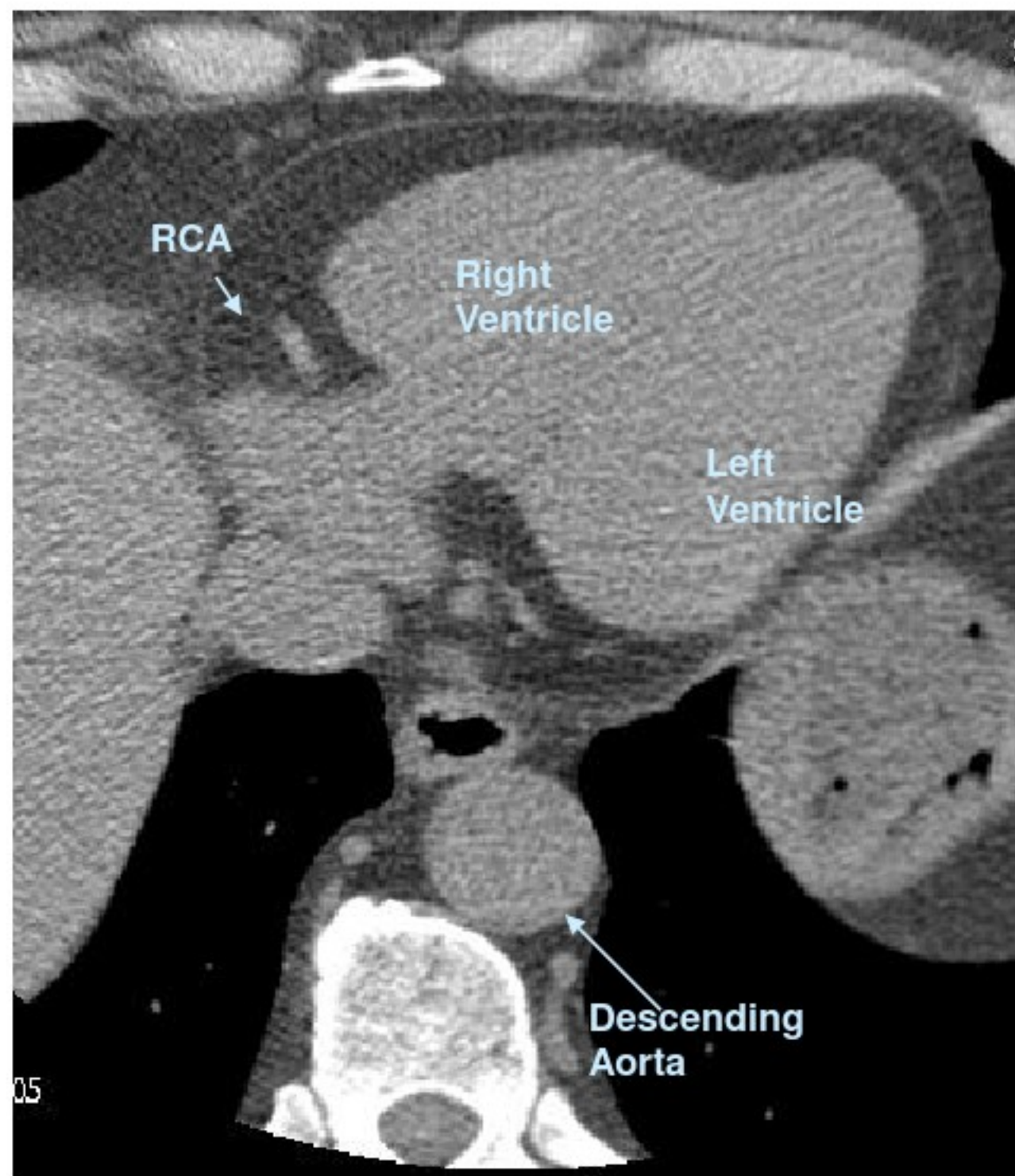

CT平扫图象

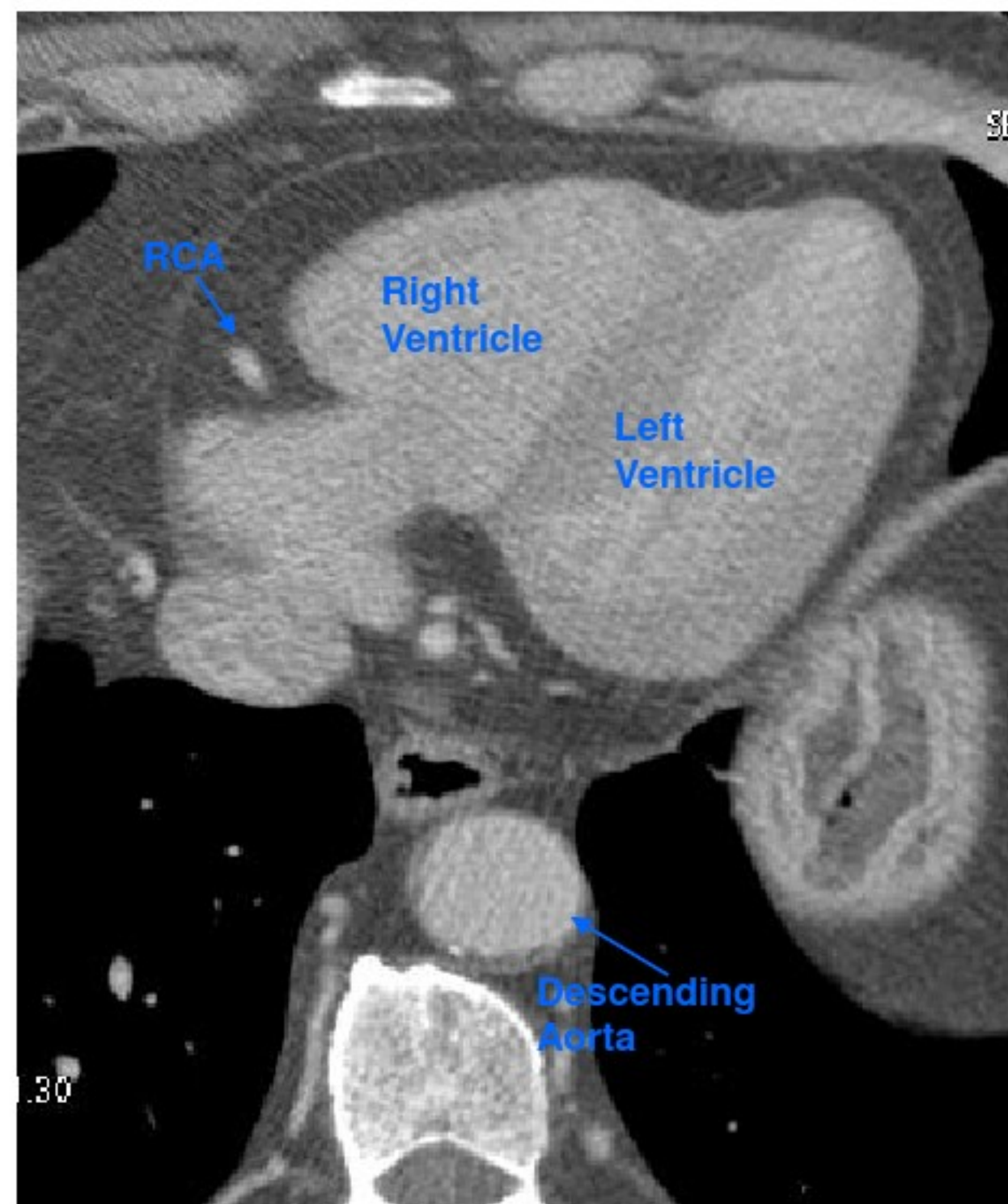

CT增强图象

Cardiac Anatomy

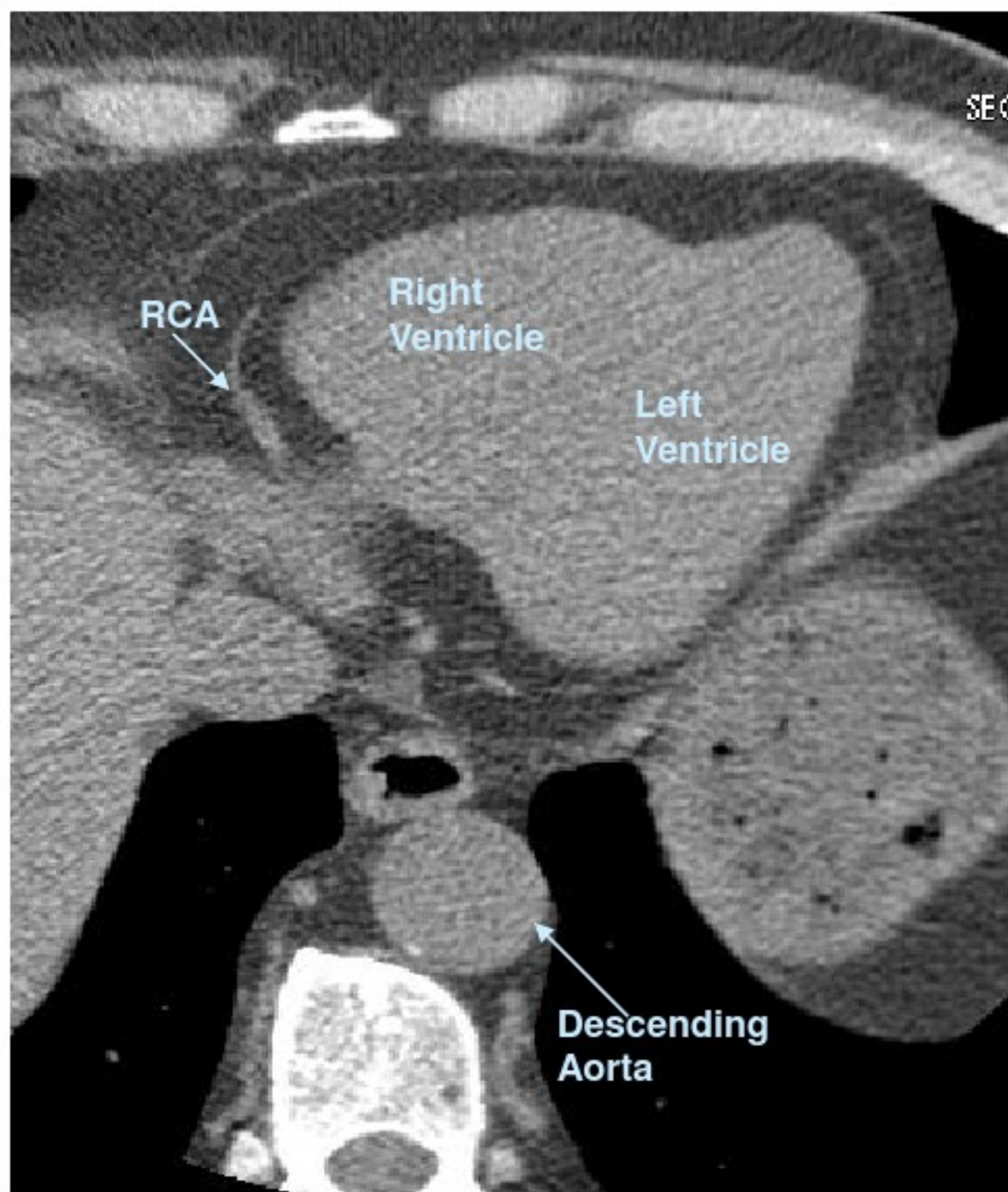

CT平扫图象

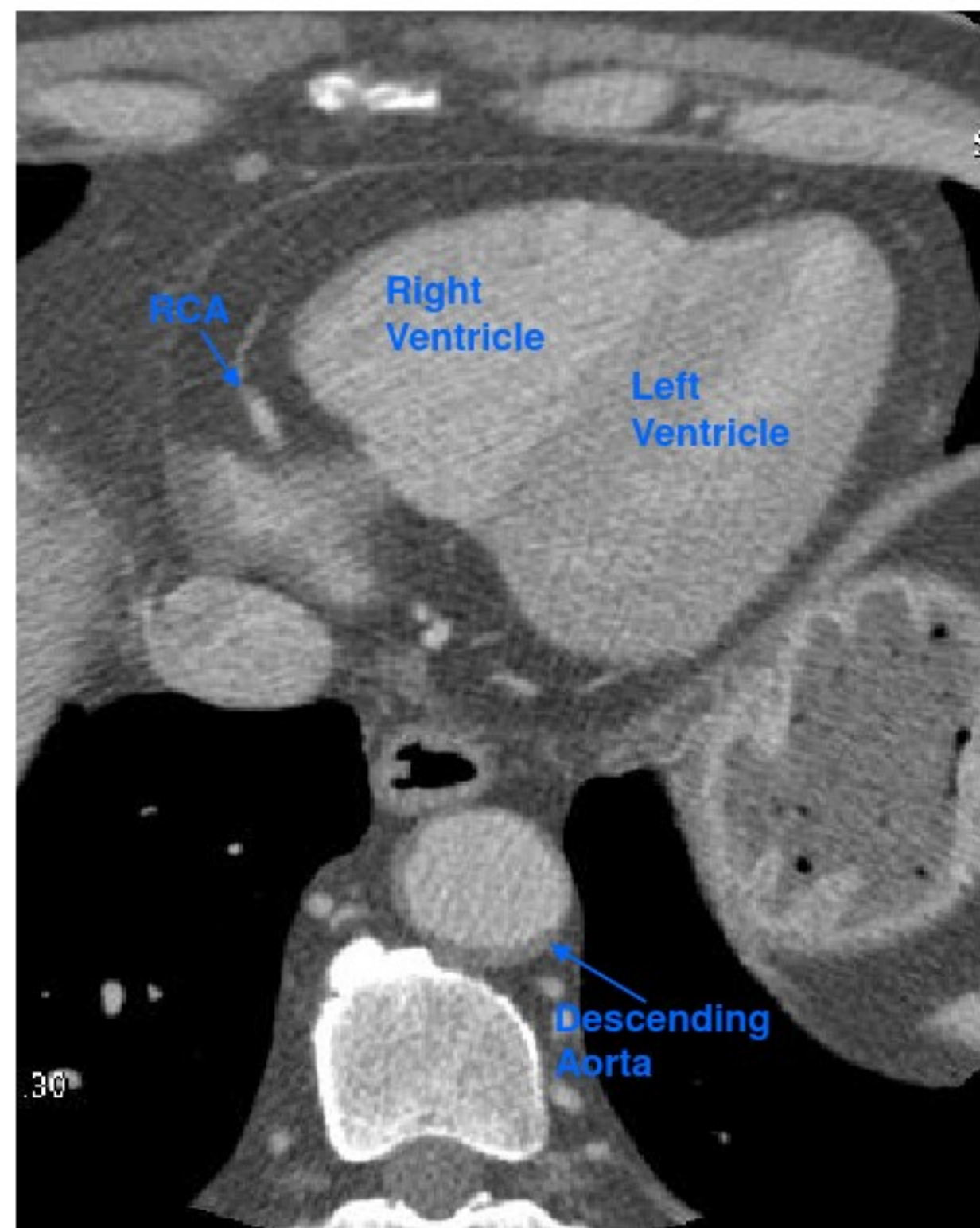

CT增强图象

Cardiac Anatomy

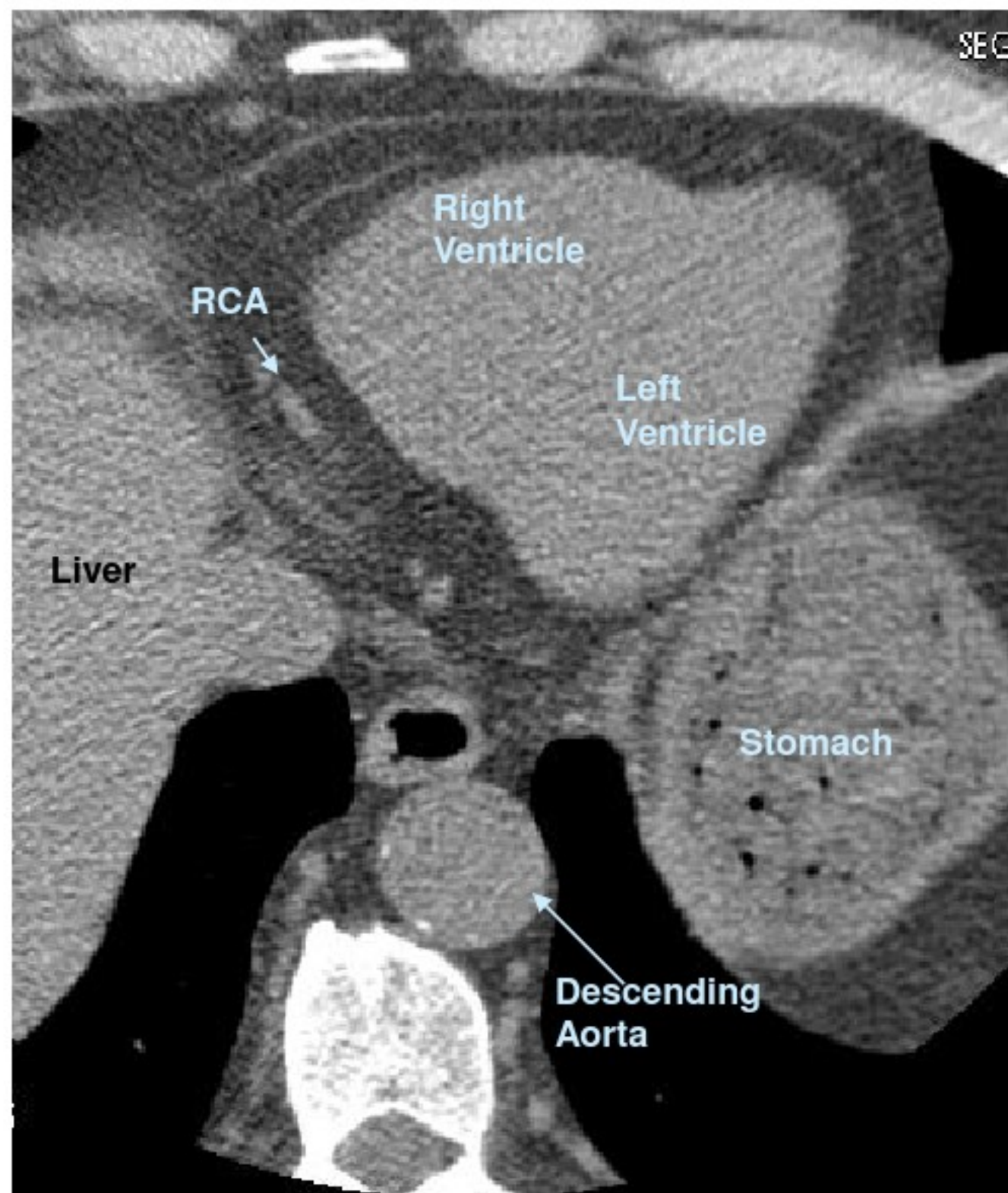

CT平扫图象

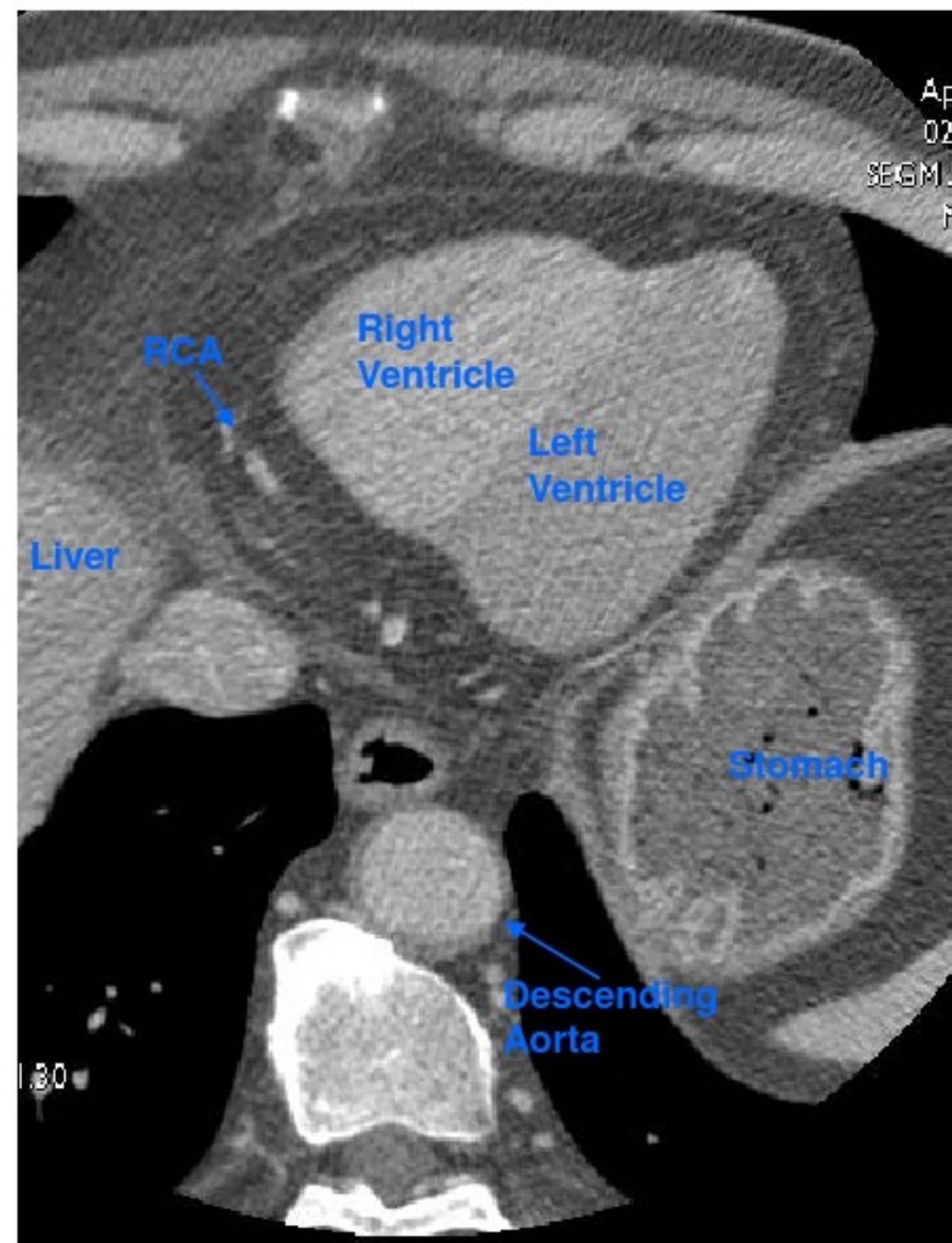

CT增强图象

Cardiac Anatomy

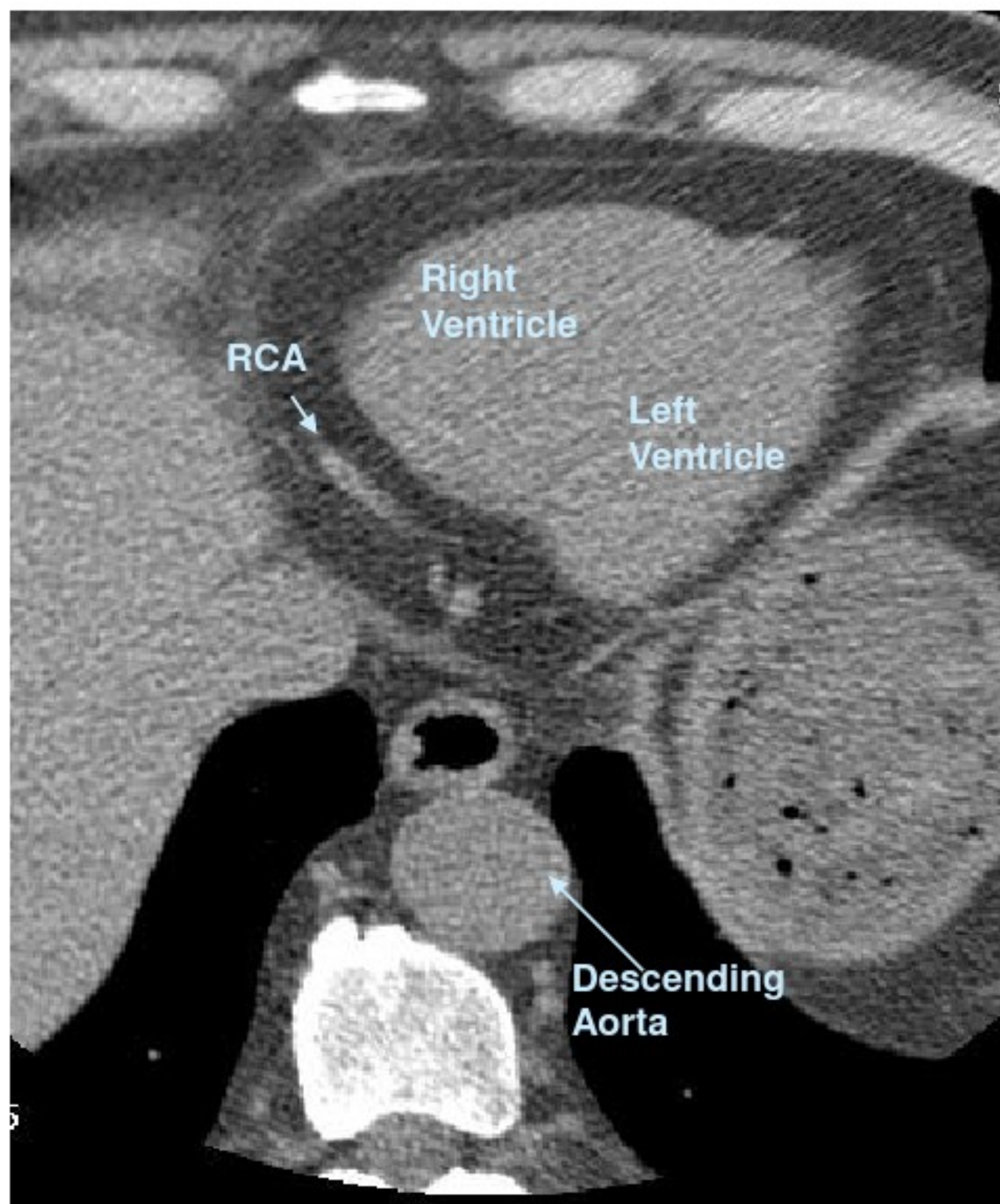

CT平扫图象

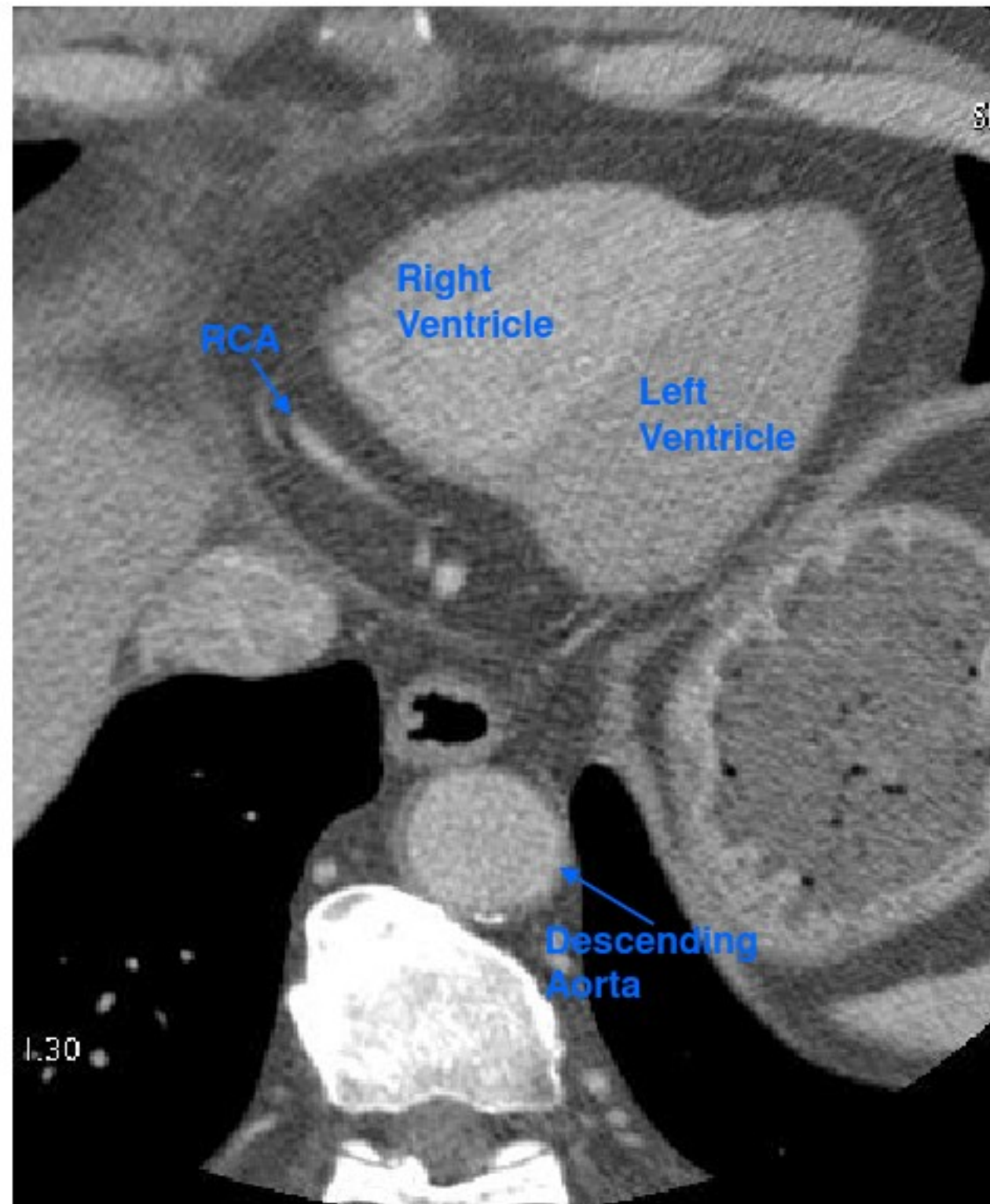

CT增强图象

Cardiac Anatomy



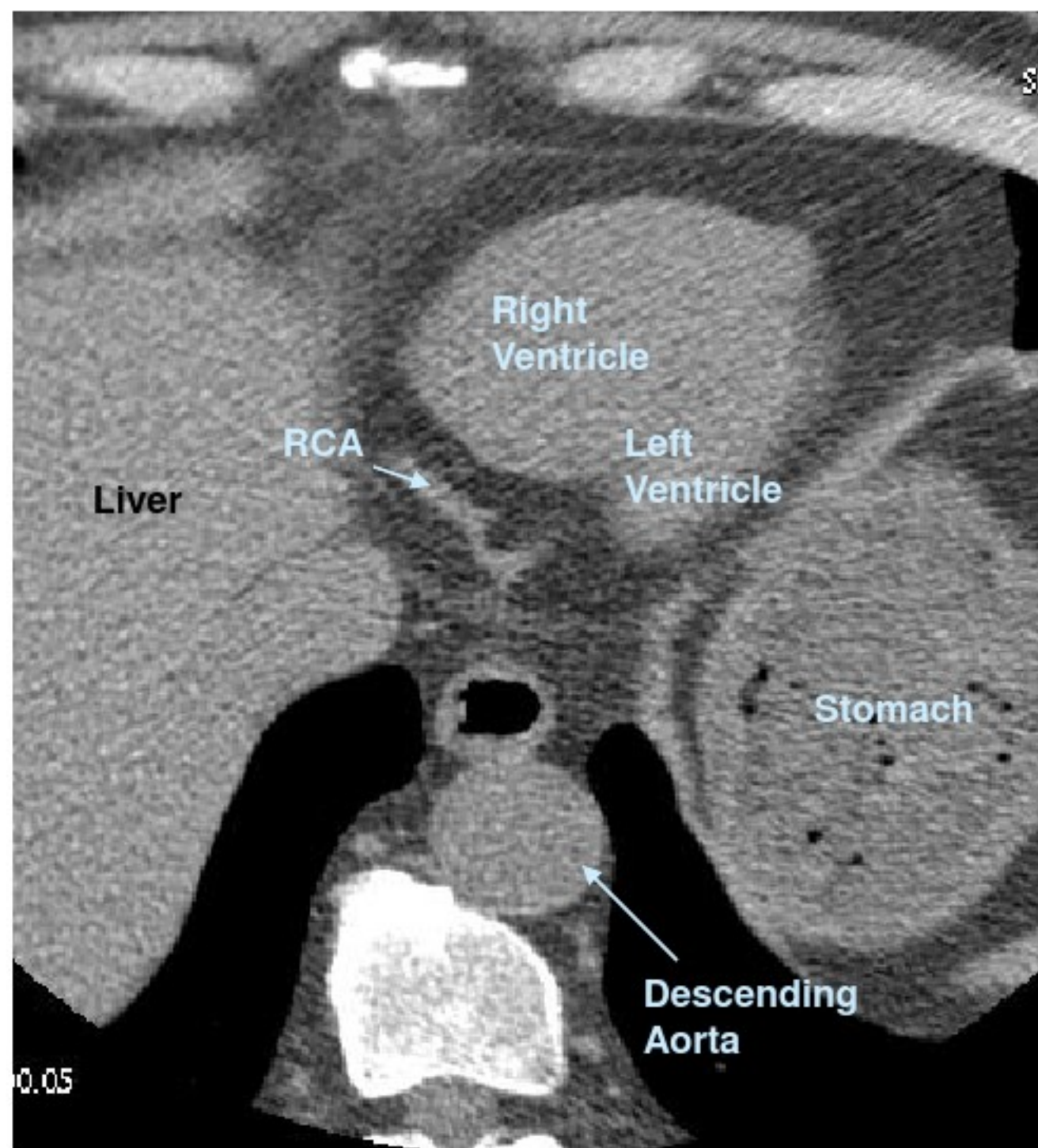

CT平扫图象

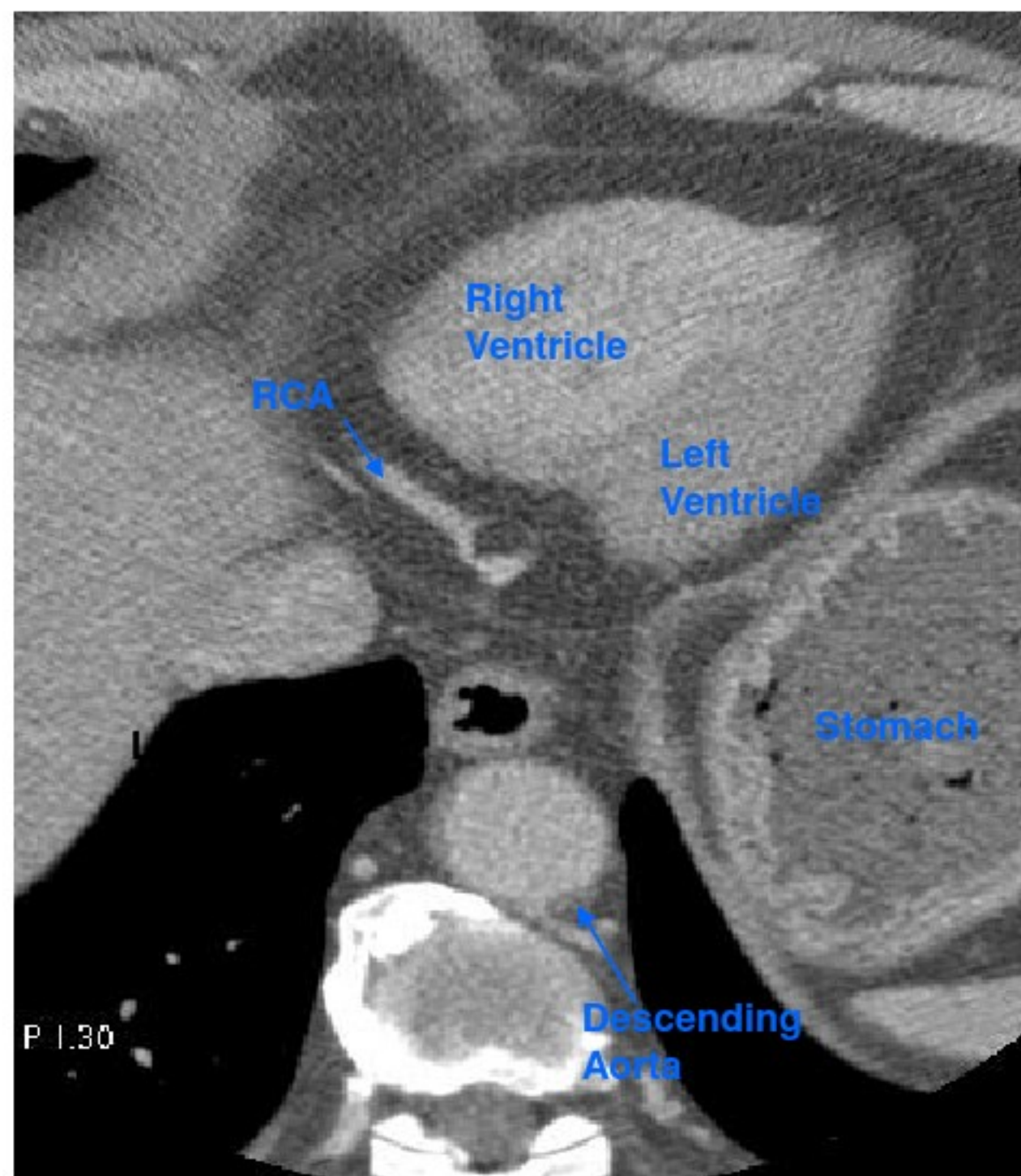

CT增强图象

Cardiac Anatomy



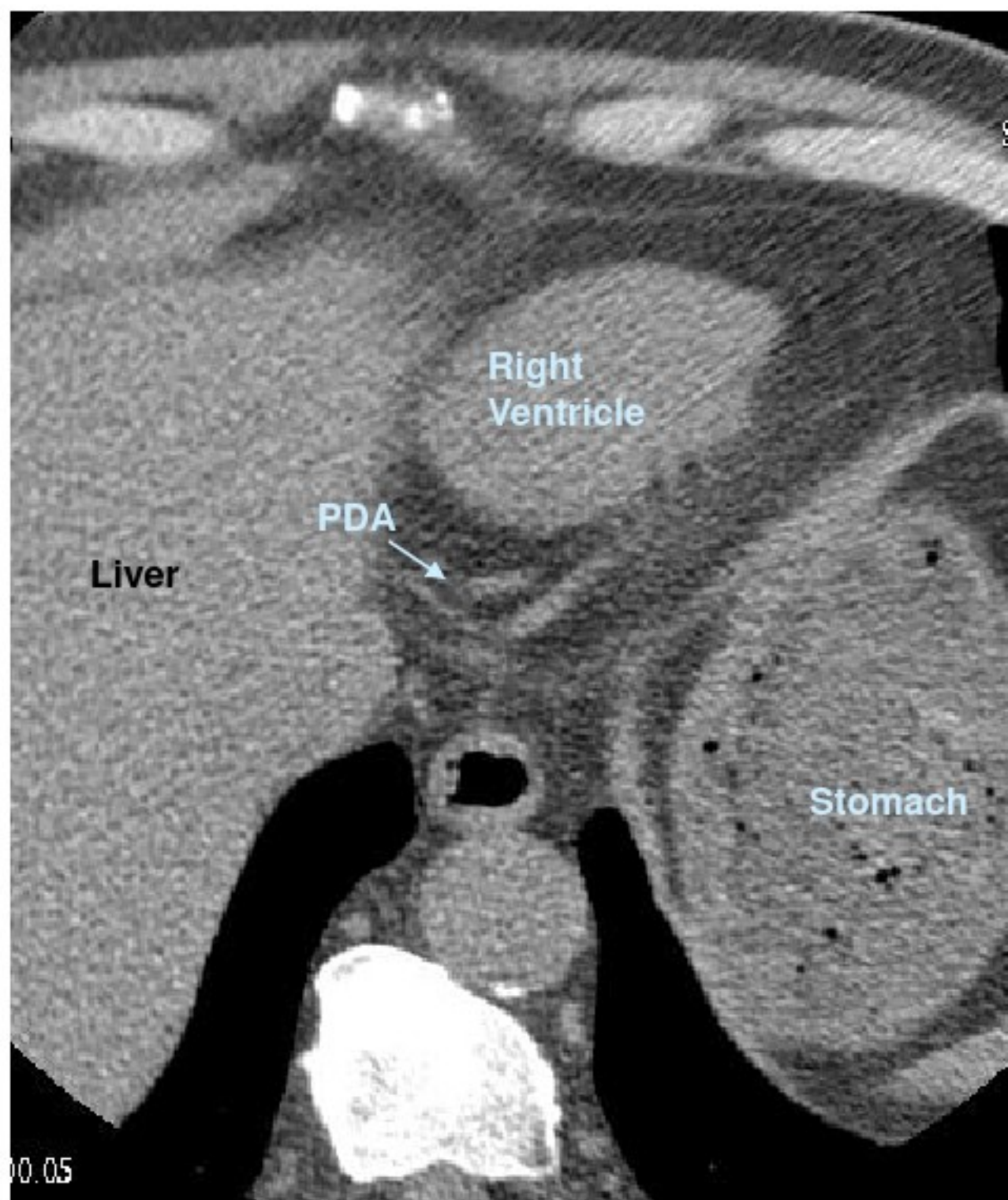

CT平扫图象



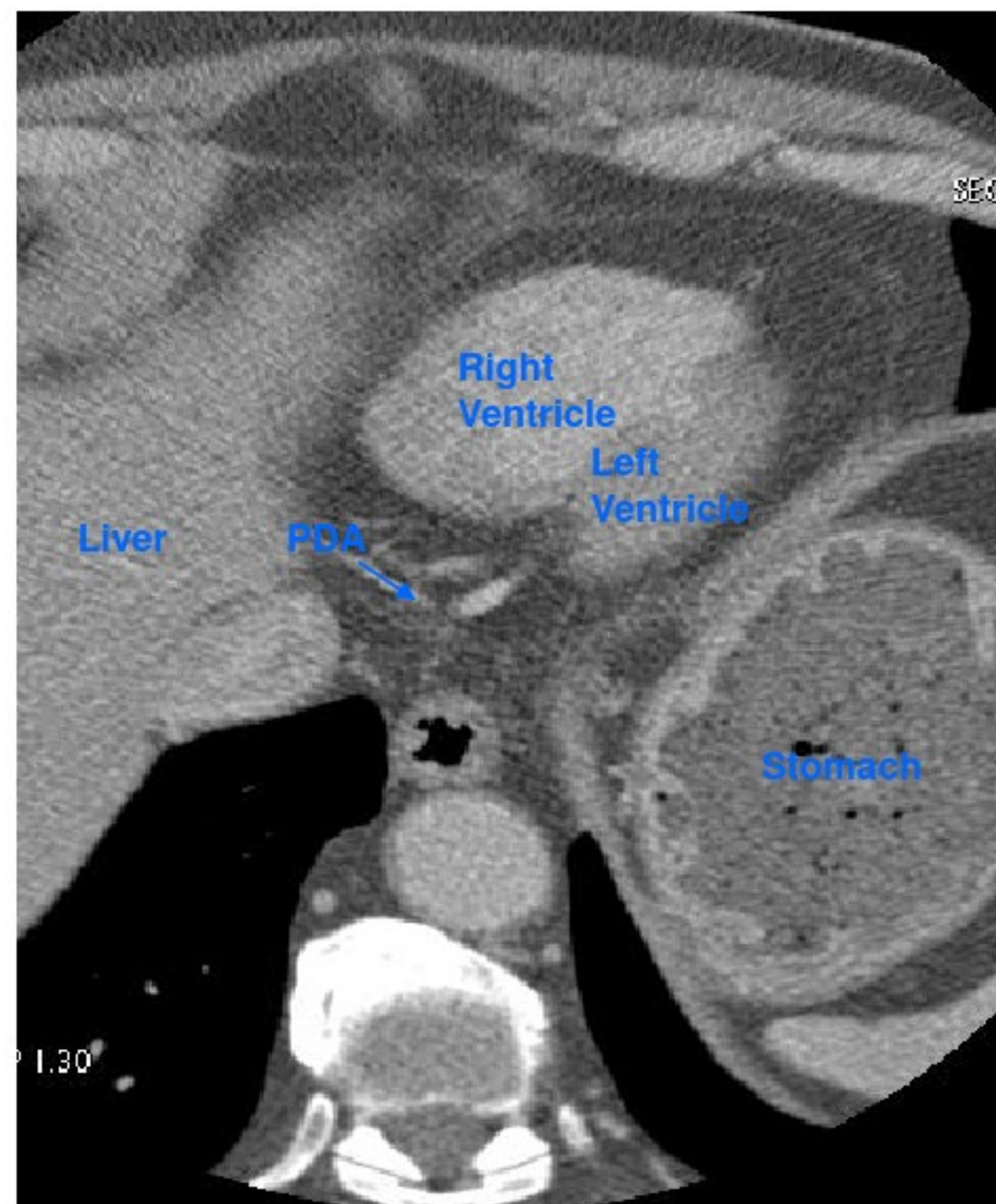

CT增强图象

主编：谭建中

编写：赵建学 陆 伟

杨云霞 赵 霞

刘 晋 张 华

发行：GE公司CT产品部

地址：北京市朝阳区光华
路甲8号和乔大厦B
座6层

邮编：100026

电话：(010) 65060088转222

传真：(010) 65814869

E-mail: Ying.wang@china.med.ge.com

（内部刊物，版权所有）

尊敬的用户，感谢您购买和使用美国GE公司的CT产品。随着GE公司在中国业务的不断发展，越来越多的CT用户开始选择使用GE的CT产品，为方便您的使用和加强CT临床应用技术的研究与合作，我们参照英文资料并结合自己的实践经验，组织编写了GE-CT临床应用操作中文系列手册供广大GE用户参阅。

虽然经多次修改和校正，但由于水平和经验的限制，文中错漏之处在所难免，请广大用户批评指正，并及时告知我们。同时我们也真诚地希望广大用户朋友能与我们保持交流与合作，从而不断提高我们的应用水平，更好地为广大中国用户服务，谢谢。

GE公司CT产品部