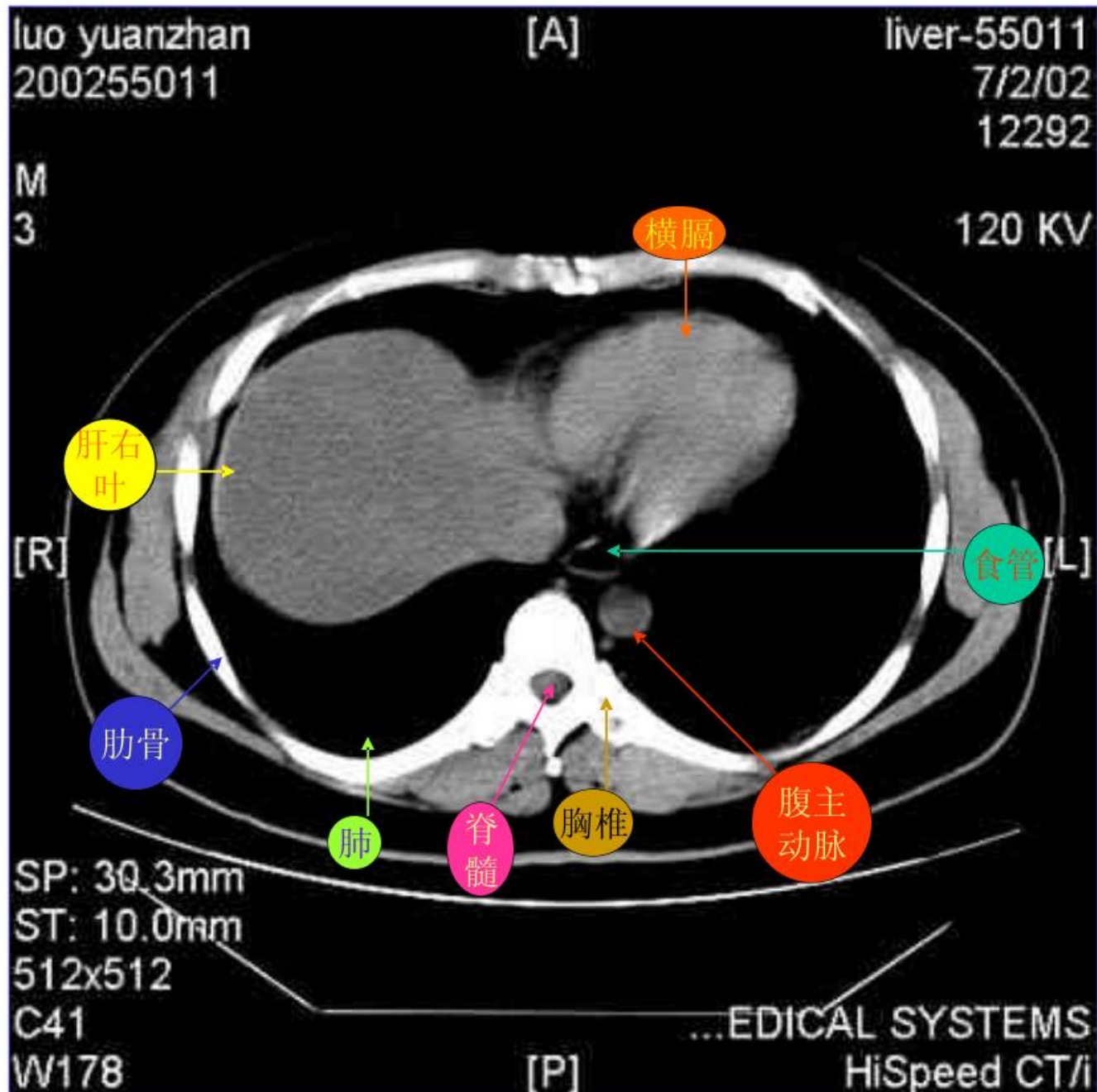




luo yuanzhan
200255011

[A]

liver-55011
7/2/02
12292

M
4

120 KV









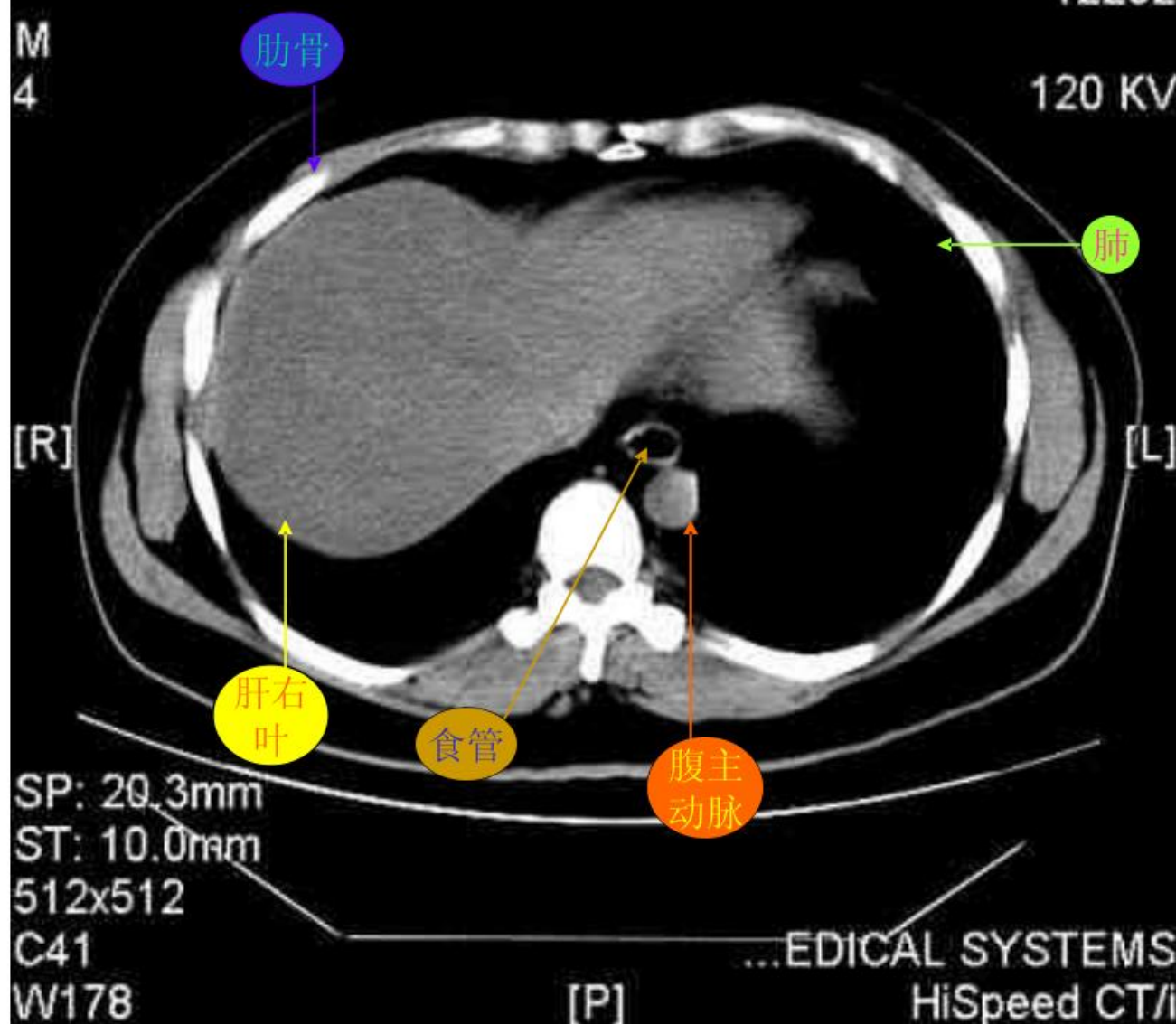

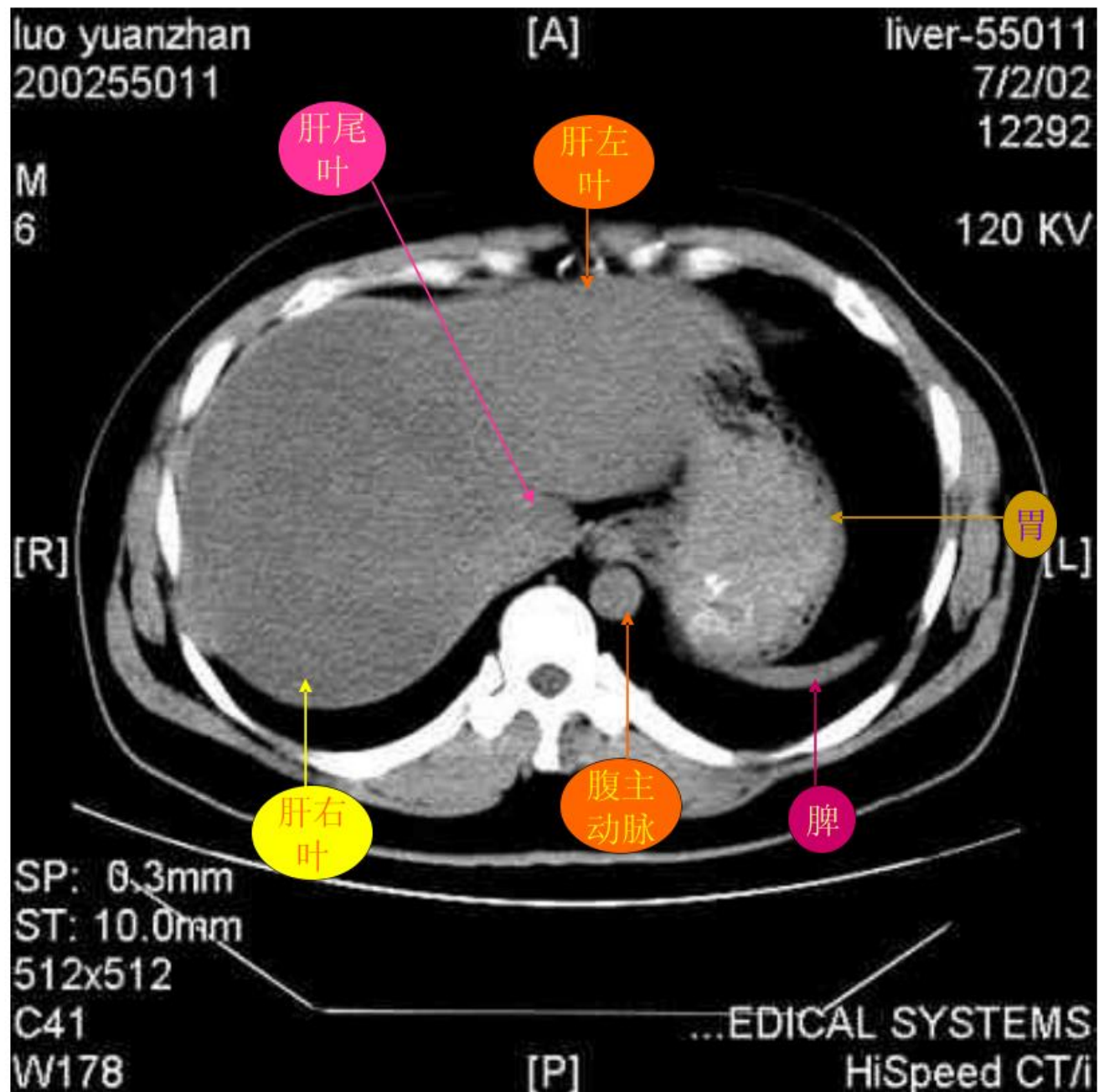

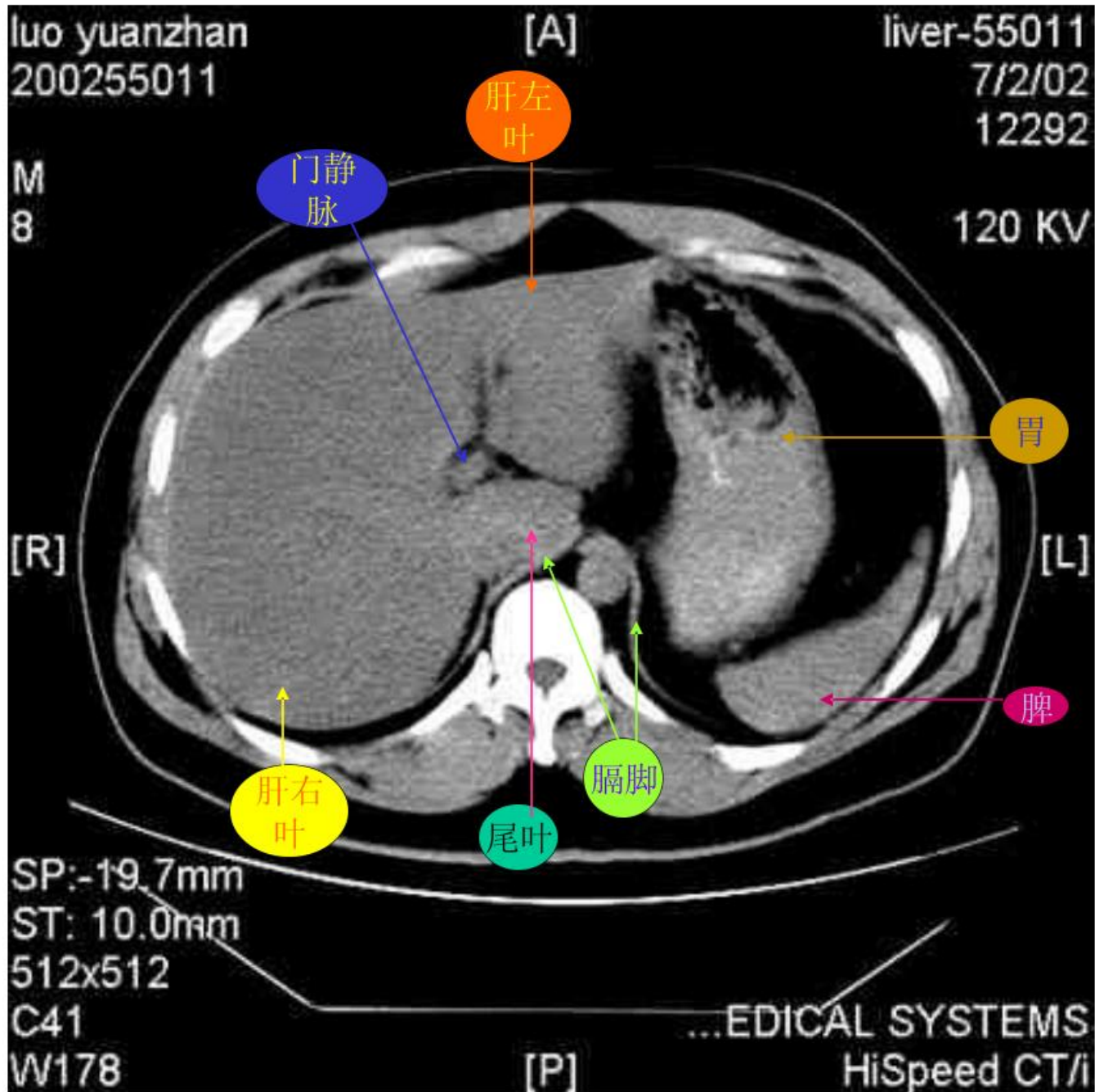

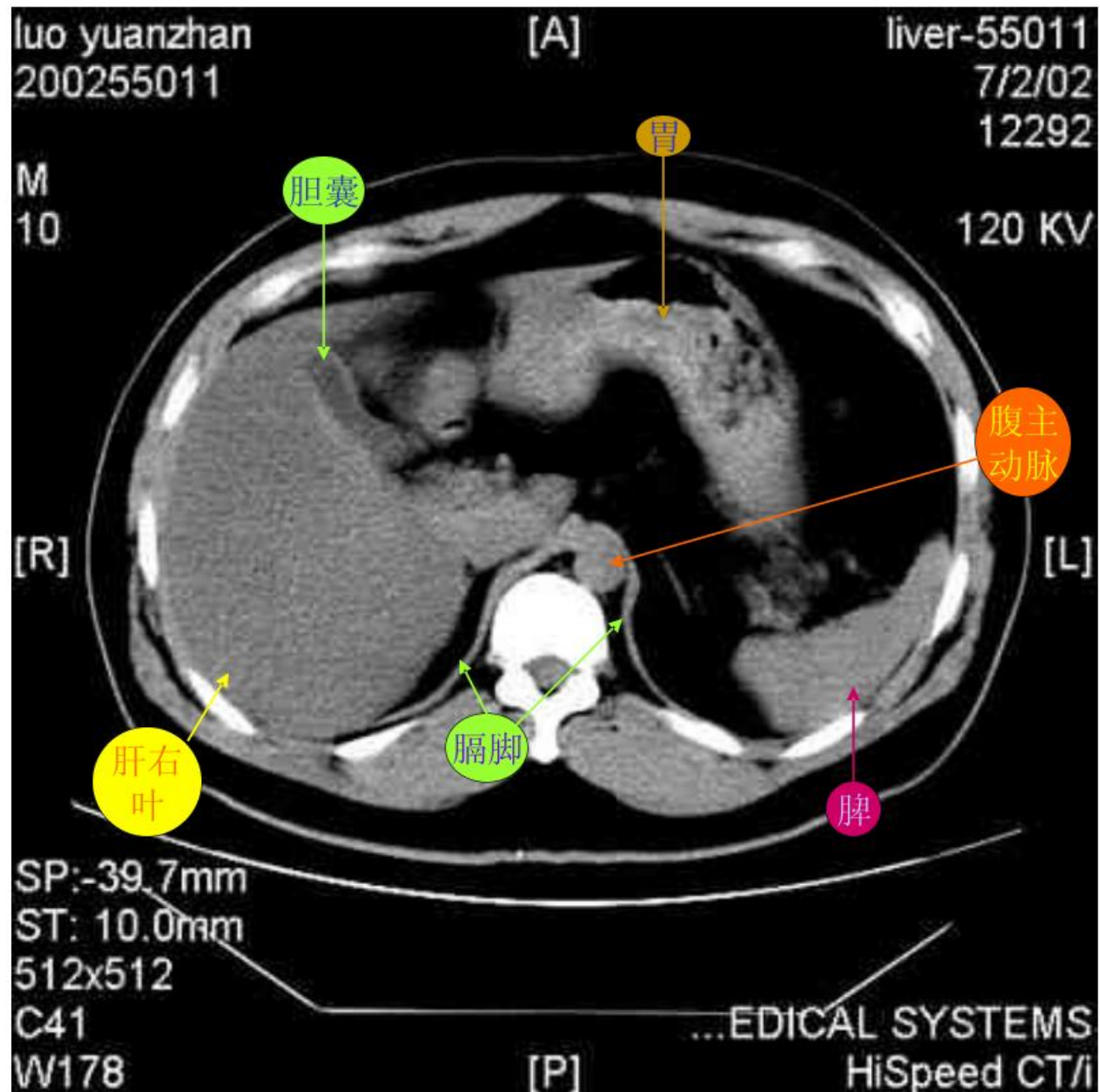

luo yuanzhan
200255011

[A]

liver-55011
7/2/02
12292

M
12

120 KV

[R]

[L]

SP:-59.71
ST: 10.0mm
512x512
C41
W178

...EDICAL SYSTEMS
HiSpeed CT/i











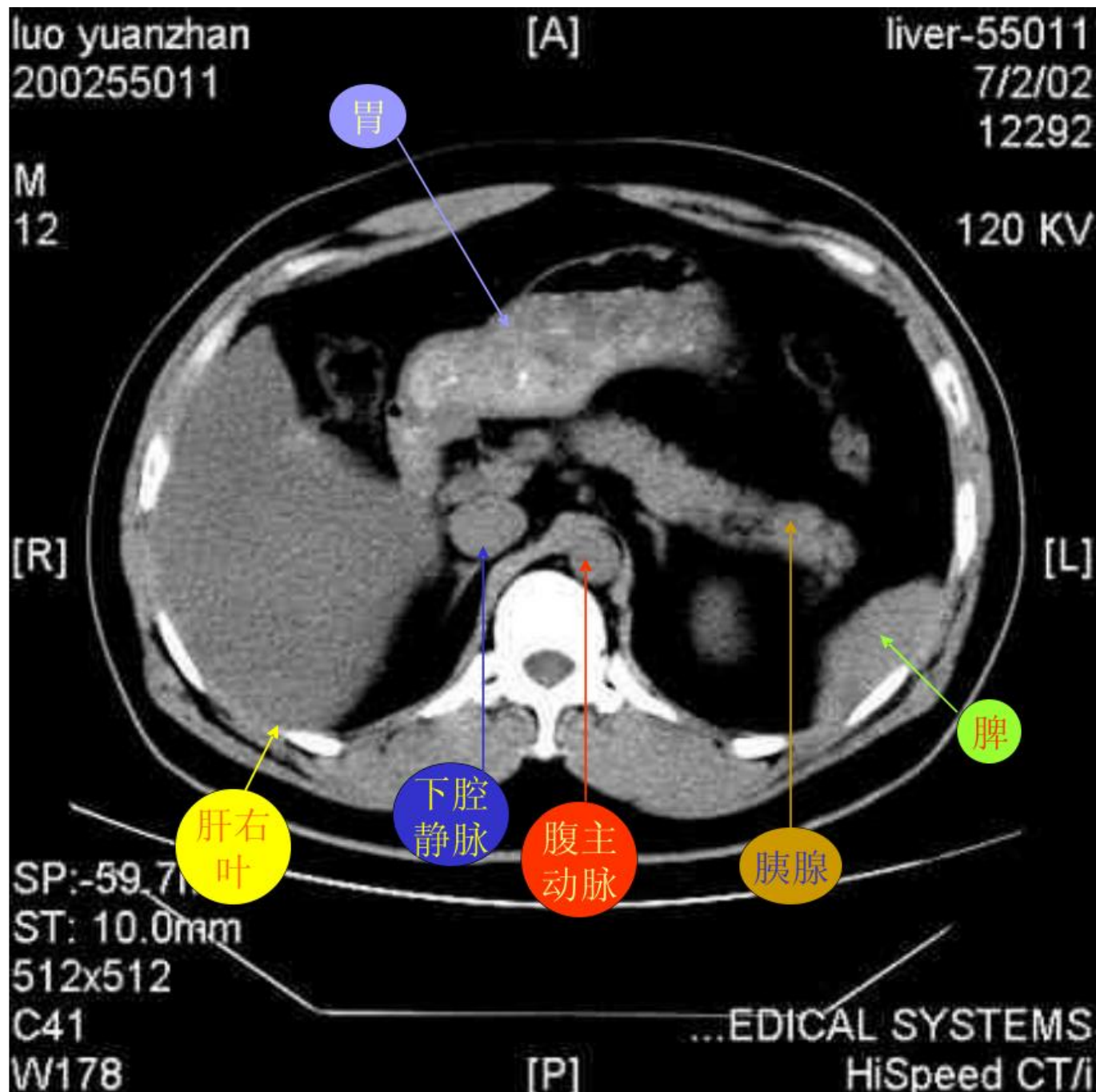

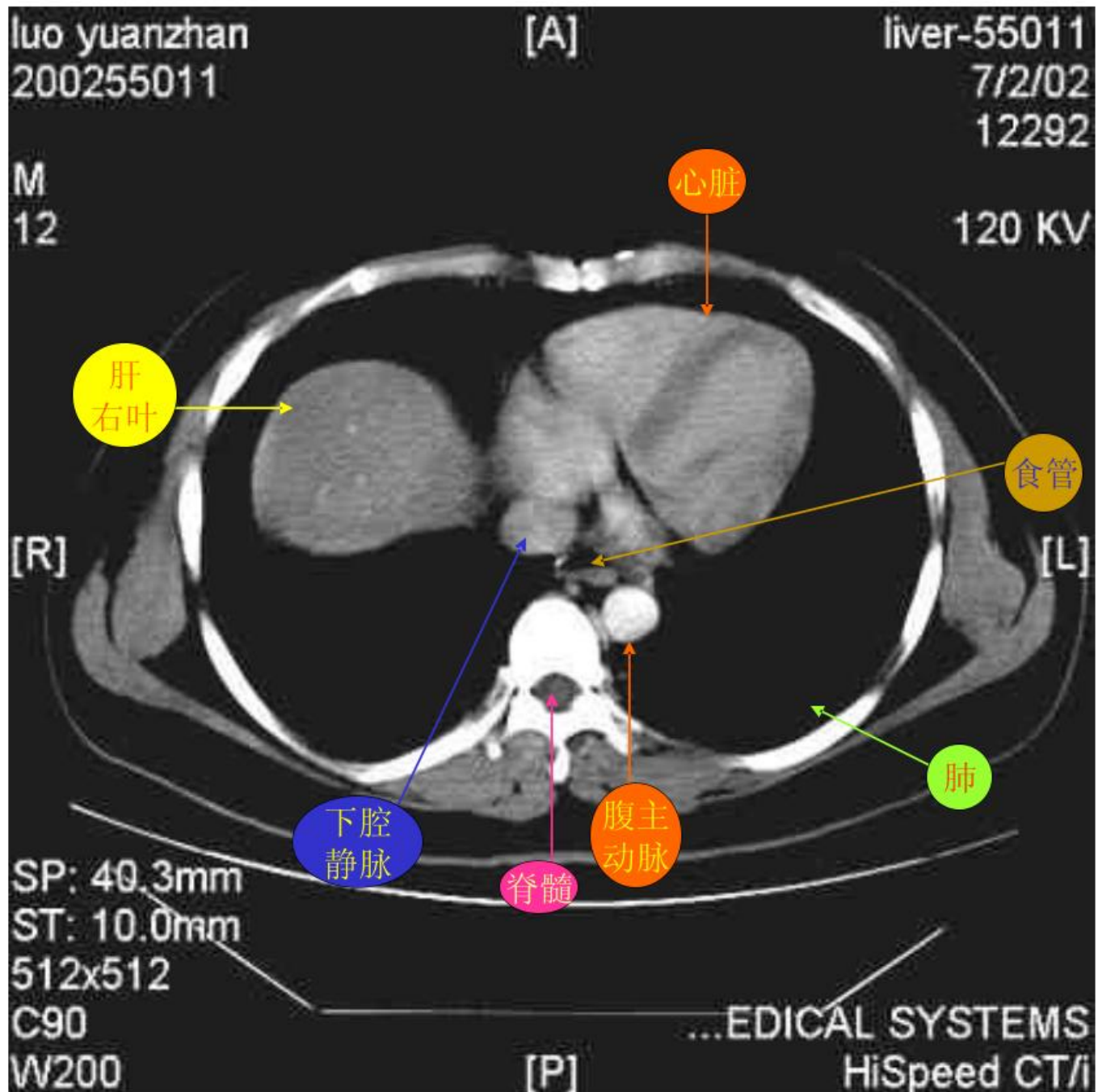

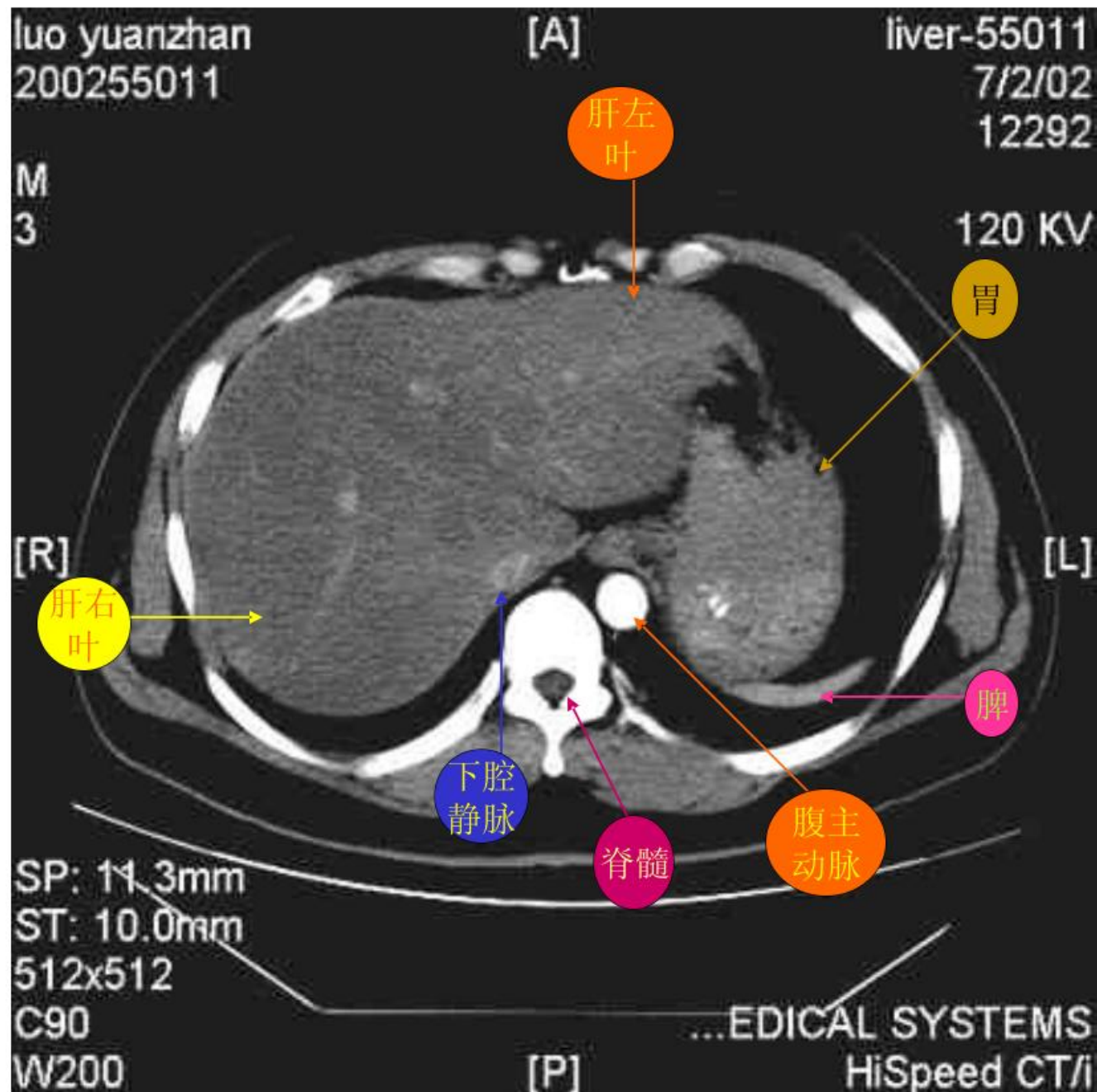

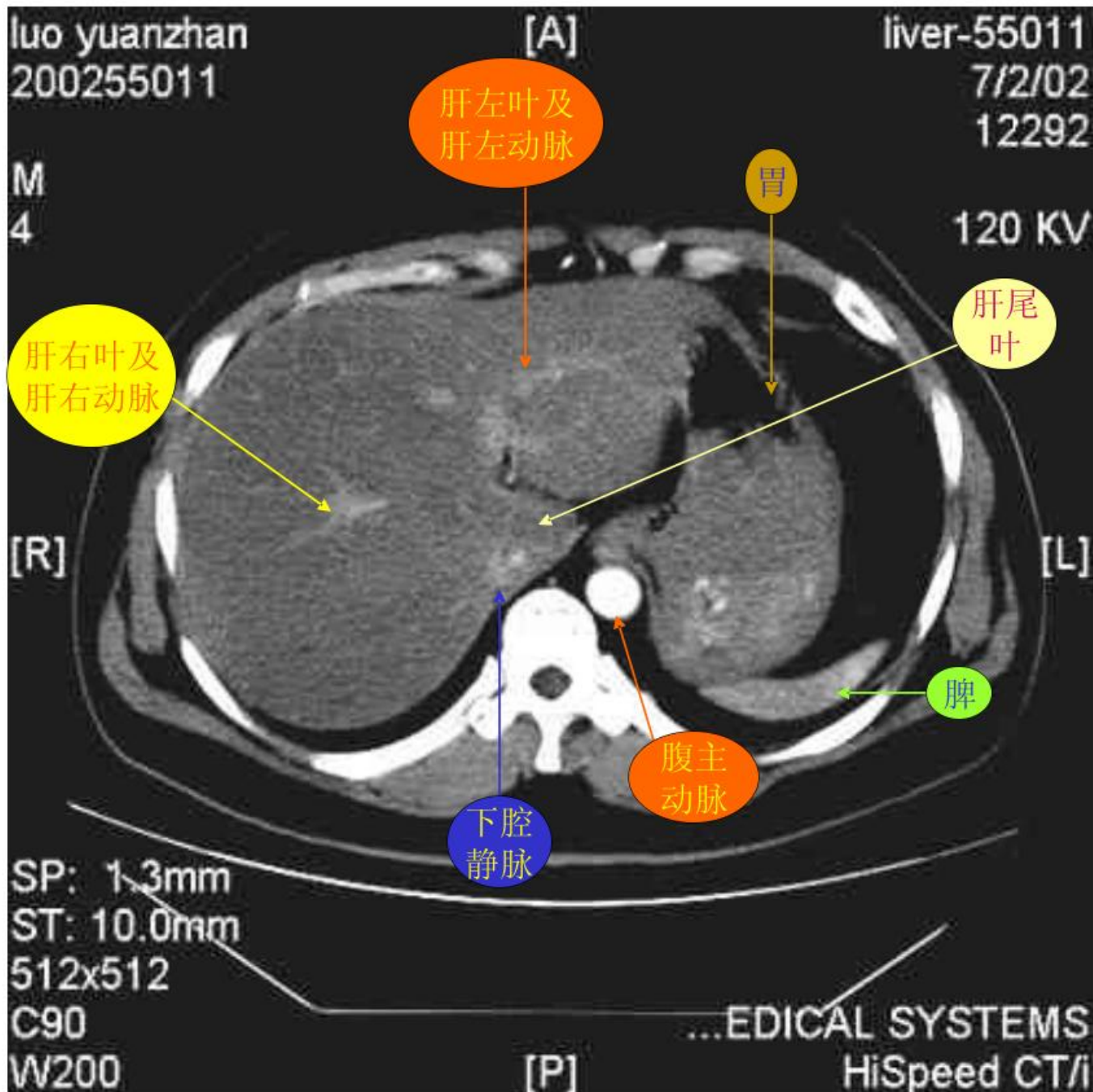

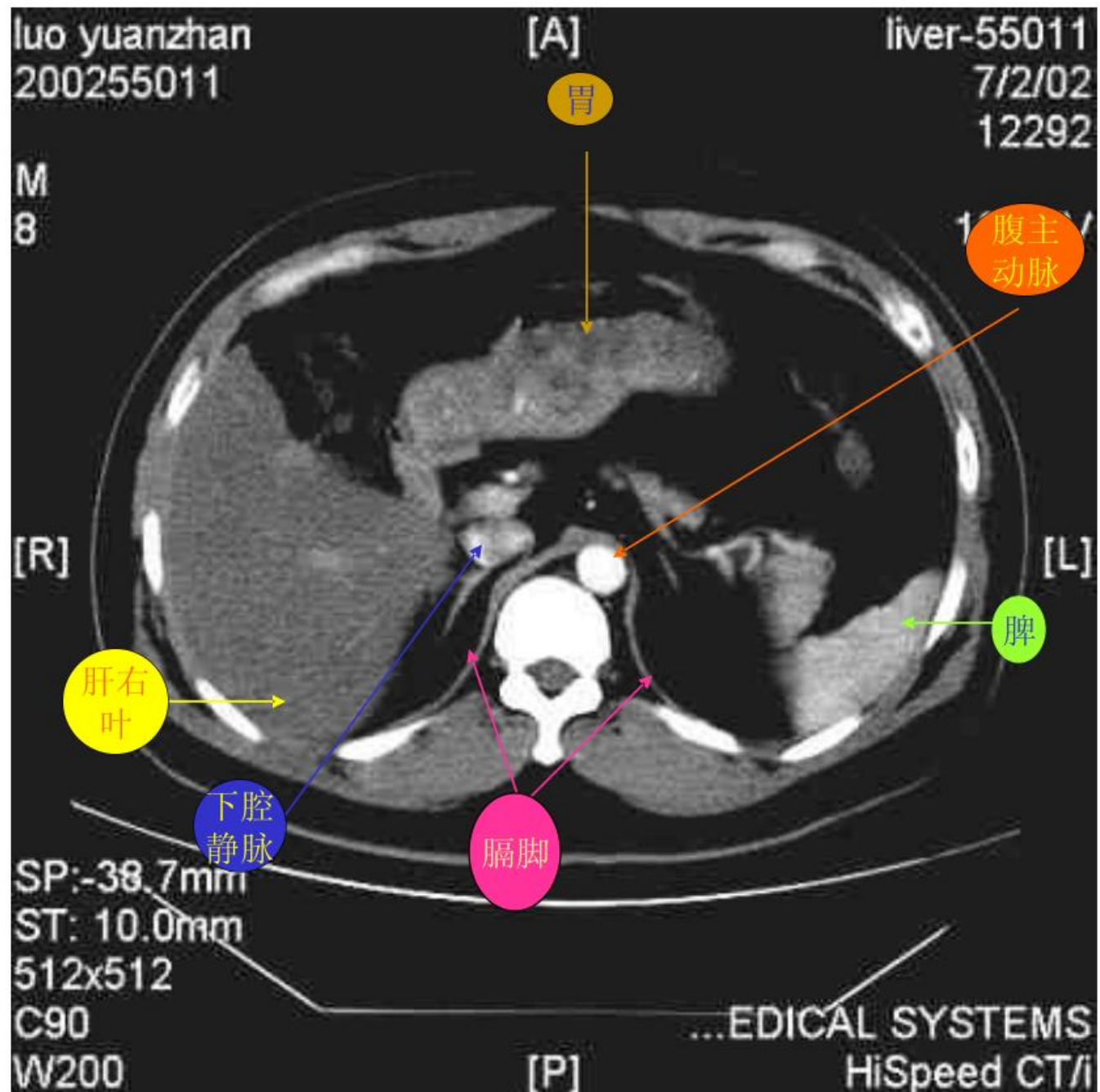

luo yuanzhan
200255011

[A]

liver-55011
7/2/02
12292

M
15

120 KV









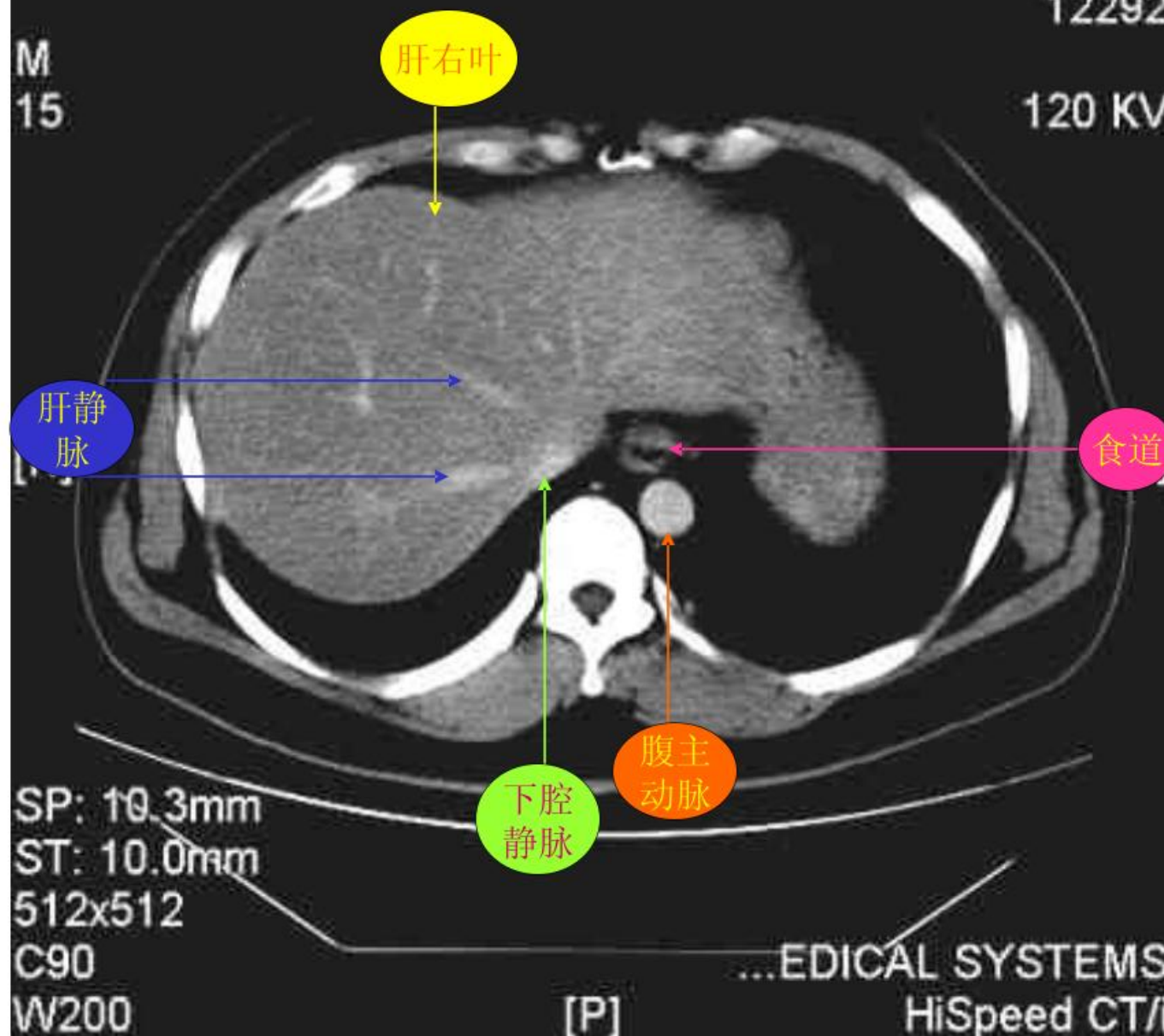

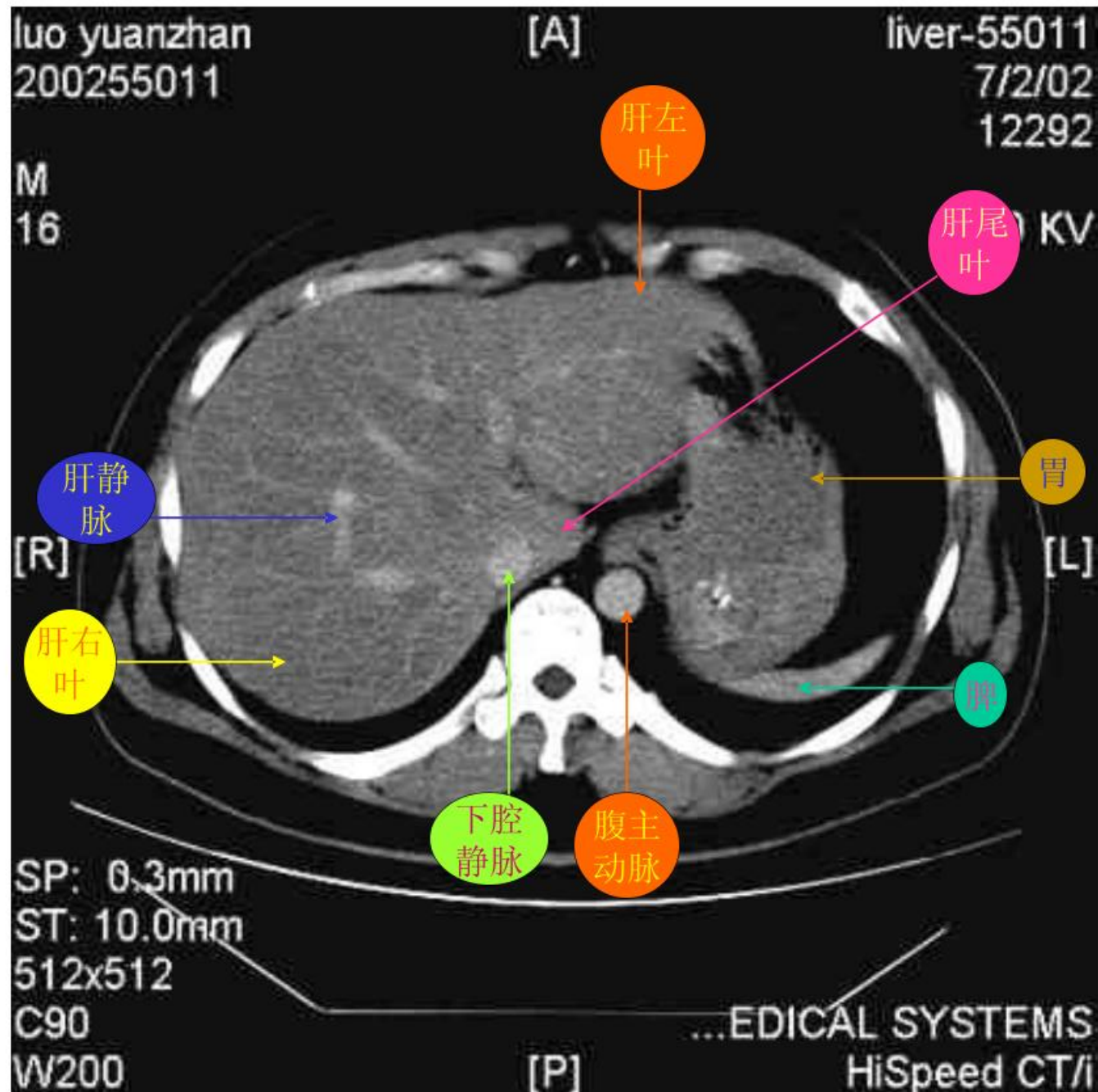

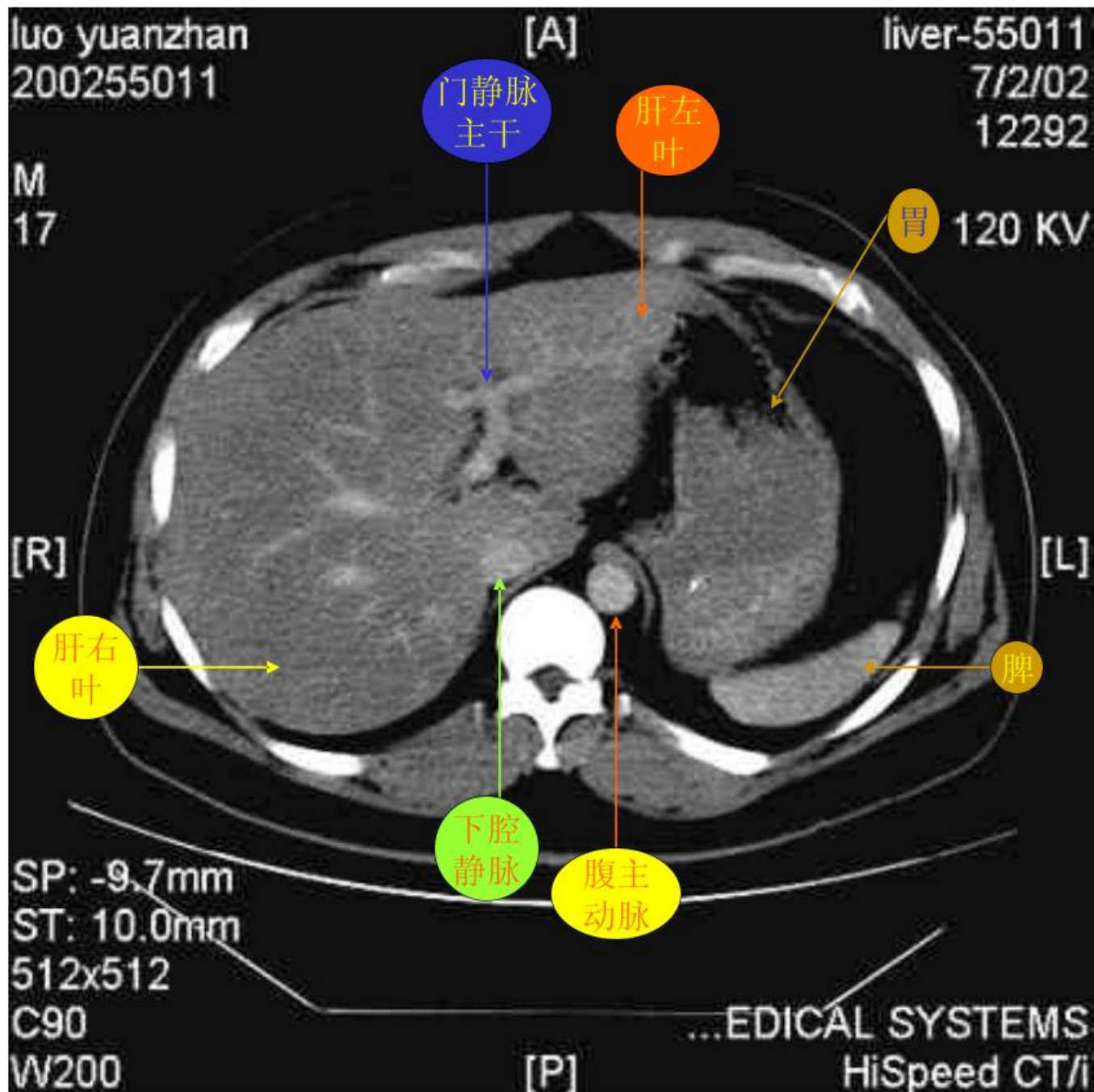

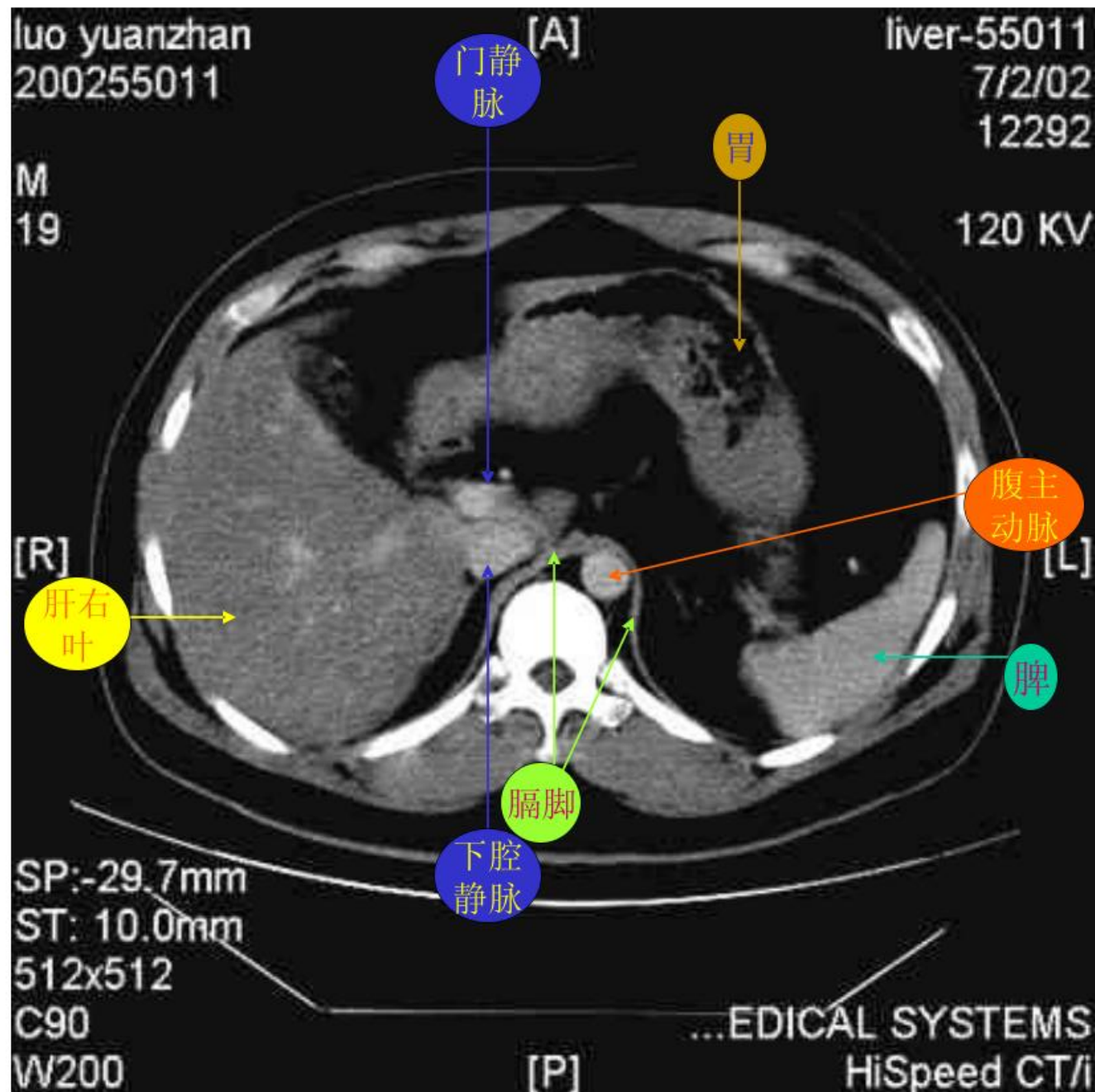

ma menxiu
200255029

[A]

55029-liver
7/3/02
12314

M
7

120 KV

肝血
管瘤

[R]

[L]

SP: -3.6mm
ST: 10.0mm
512x512
C59
W103

肝血管瘤CT平扫呈低密度灶，
密度均匀，边缘较清。

...EDIGAL SYSTEMS
HiSpeed CT/i

[P]

ma menxiu
200255029

[A]

55029-liver
7/3/02
12314

M
8

120 KV

肝血
管瘤

腹主
动脉

肾

[R]

[L]

SP: -13.6
ST: 10.0
512x512
C90
W200

静脉注入造影剂后CT扫描，动脉期示：病
灶由边缘向中心结节状强化，逐渐填满，其密度
与同层腹主动脉相似。

[P]

MEDICAL SYSTEMS
HiSpeed CT/i



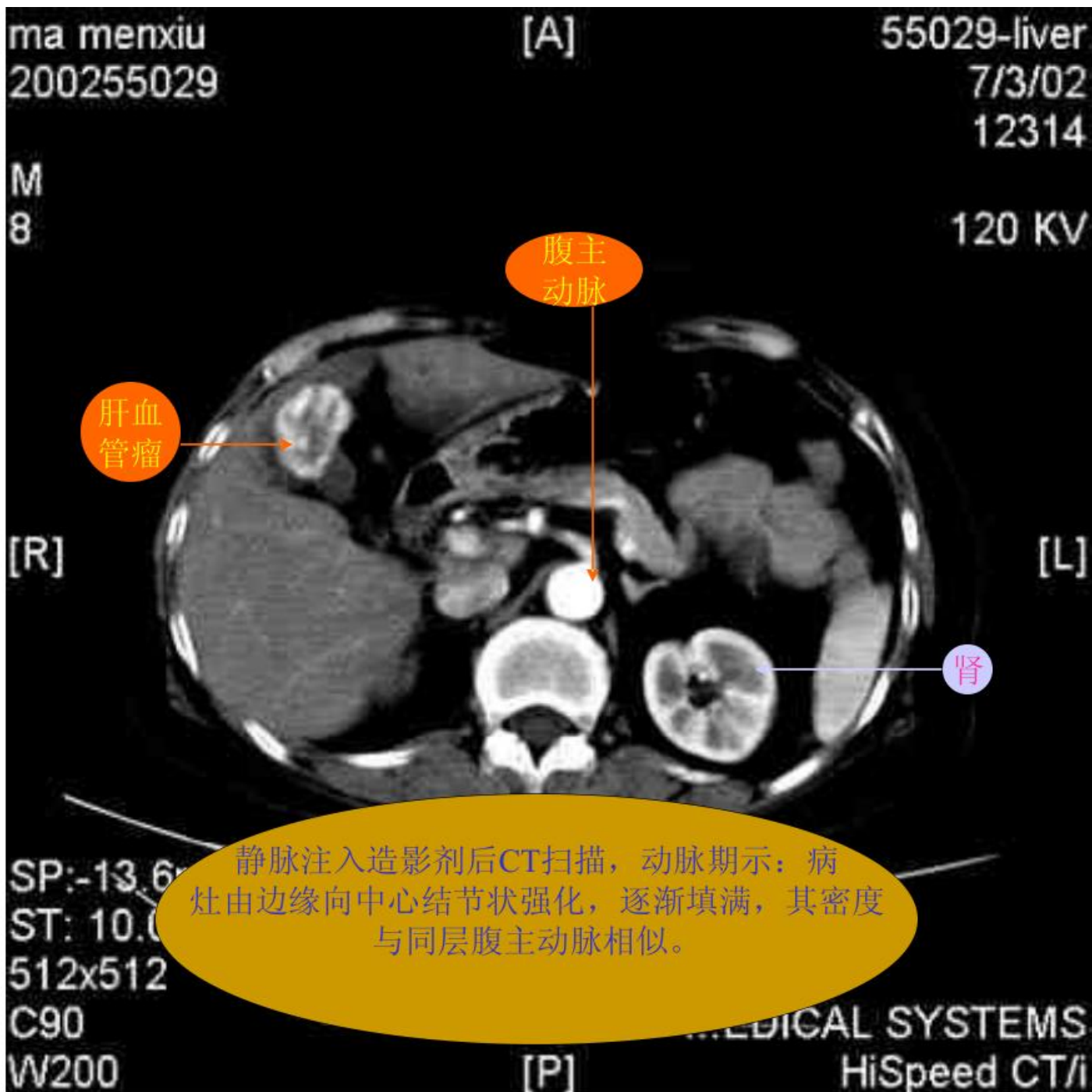

ma menxiu
200255029

[A]

55029-liver
7/3/02
12314

M
14

120 KV

肝血
管瘤

[R]

[L]

SP: -4.6mm
ST: 10.0mm
512x512
C90
W200

静脉期示病灶进一步强化填充，呈密度
较均的高密度灶，显示更清楚。

...EDICAL SYSTEMS
HiSpeed CT/i

[P]

ma menxiu
200255029

[A]

55029-liver
7/3/02
12314

M
32

120 KV

肝血
管瘤

[R]

[L]

SP: -23.6mm
ST: 10.0mm
512x512
C90
W200

2分钟后，平衡期CT扫描示病灶仍呈较高
密度，显示清楚，表现为“早出晚归”征

...EDICAL SYSTEMS
HiSpeed CT/i

[P]

wei xianglian
200255418

[A]

55418-liver
7/15/02
12745

F
7

120 KV

[R]

[L]

SP: 14.6mm
ST: 10.0mm
512x512
C84
W204

CT平扫示肝脏左右叶普遍增大。

...EDICAL SYSTEMS
HiSpeed CT/i

[P]



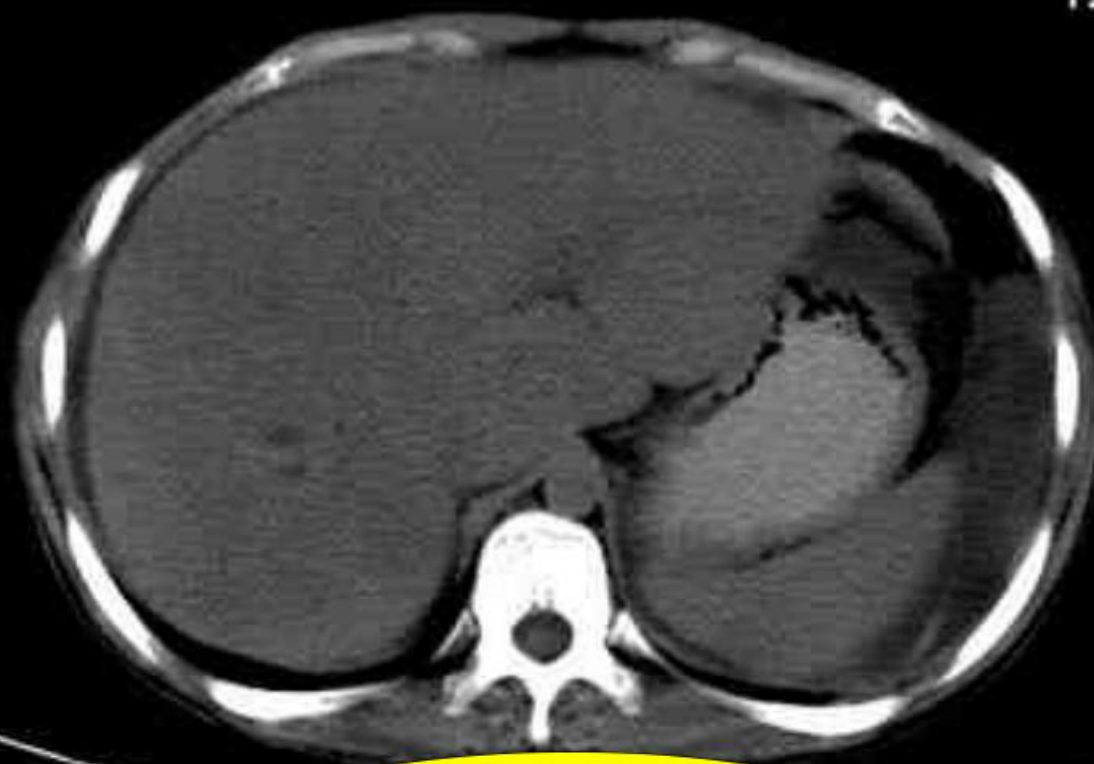

wei xianglian
200255418

[A]

55418-liver
7/15/02
12745

F
16

120 KV

门静脉

[R]

[L]

SP: 24.6mm
ST: 10.0mm
512x512
C90
W200

静脉注入造影剂后CT扫描，
静脉期示肝实质
呈不均匀强化。

MEDICAL SYSTEMS
HiSpeed CT/i

[P]



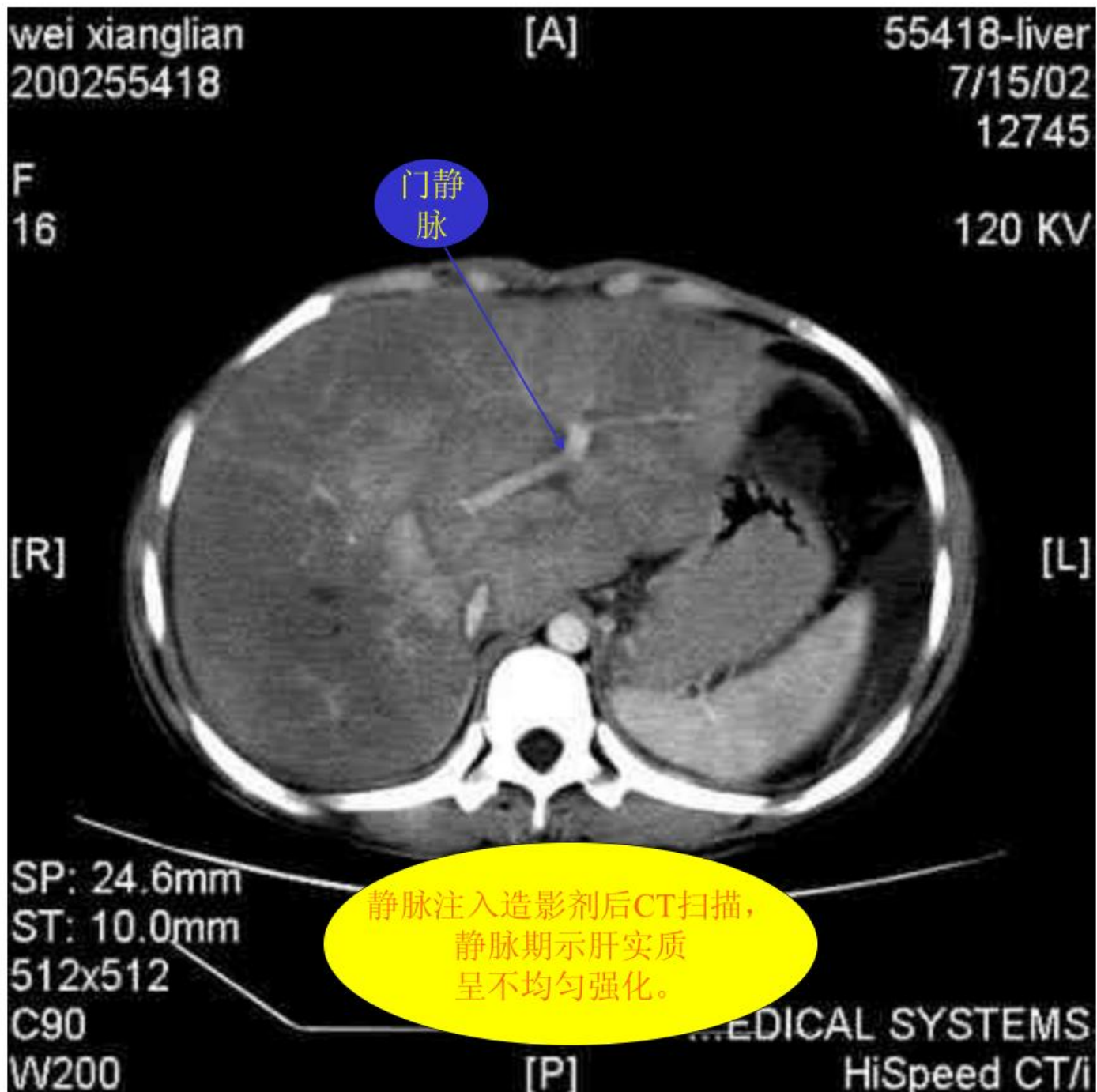

luo lianchang
200255963

[A]

55963-liver
7/24/02
13348

M
16

120 KV

肝裂
增宽

[R]

[L]

肝硬化：CT平扫示肝脏
左右叶体积缩小，边缘
欠平整，肝裂增宽

SP: 50.4mm
ST: 10.0mm
512x512
C86
W200

[P]

...EDICAL SYSTEMS
HiSpeed CT/i

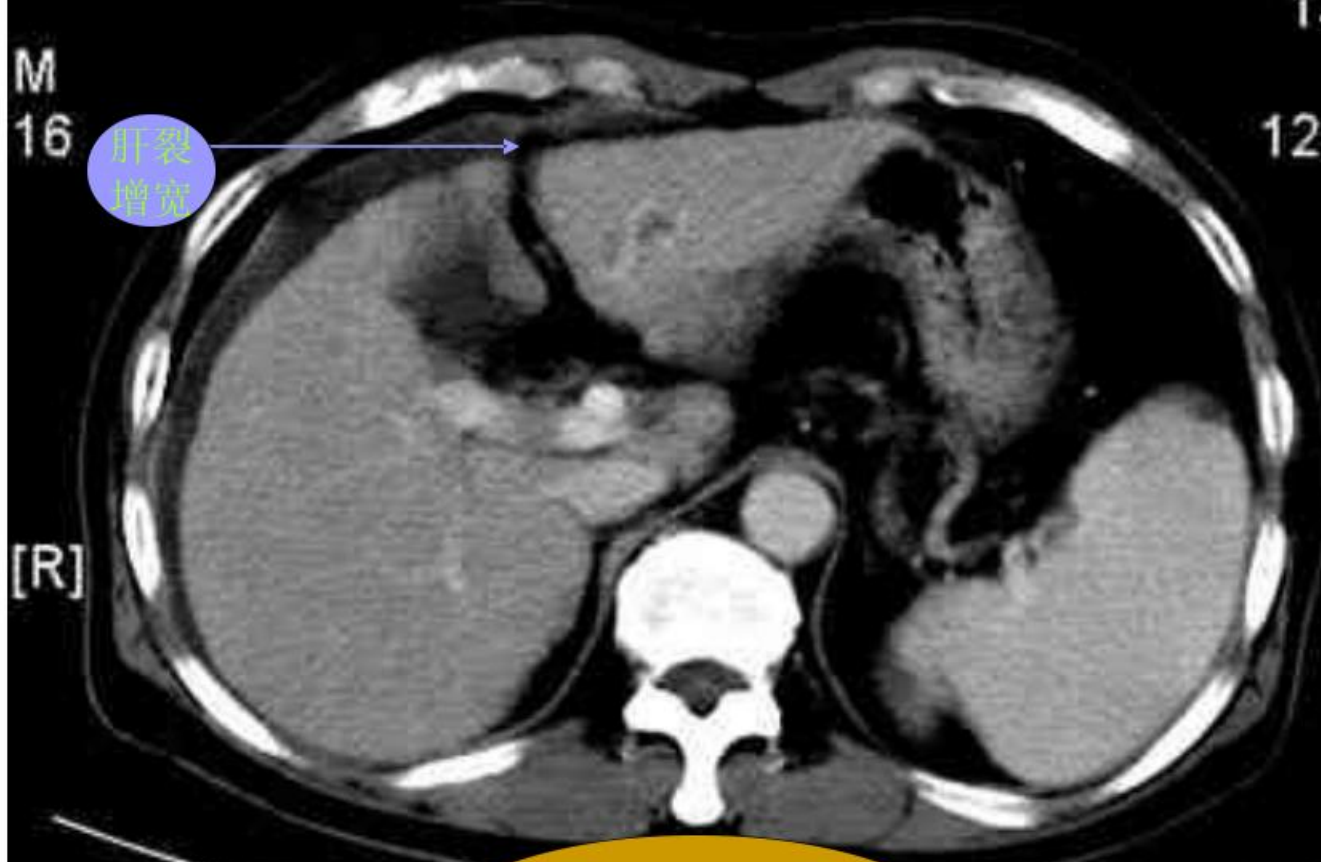

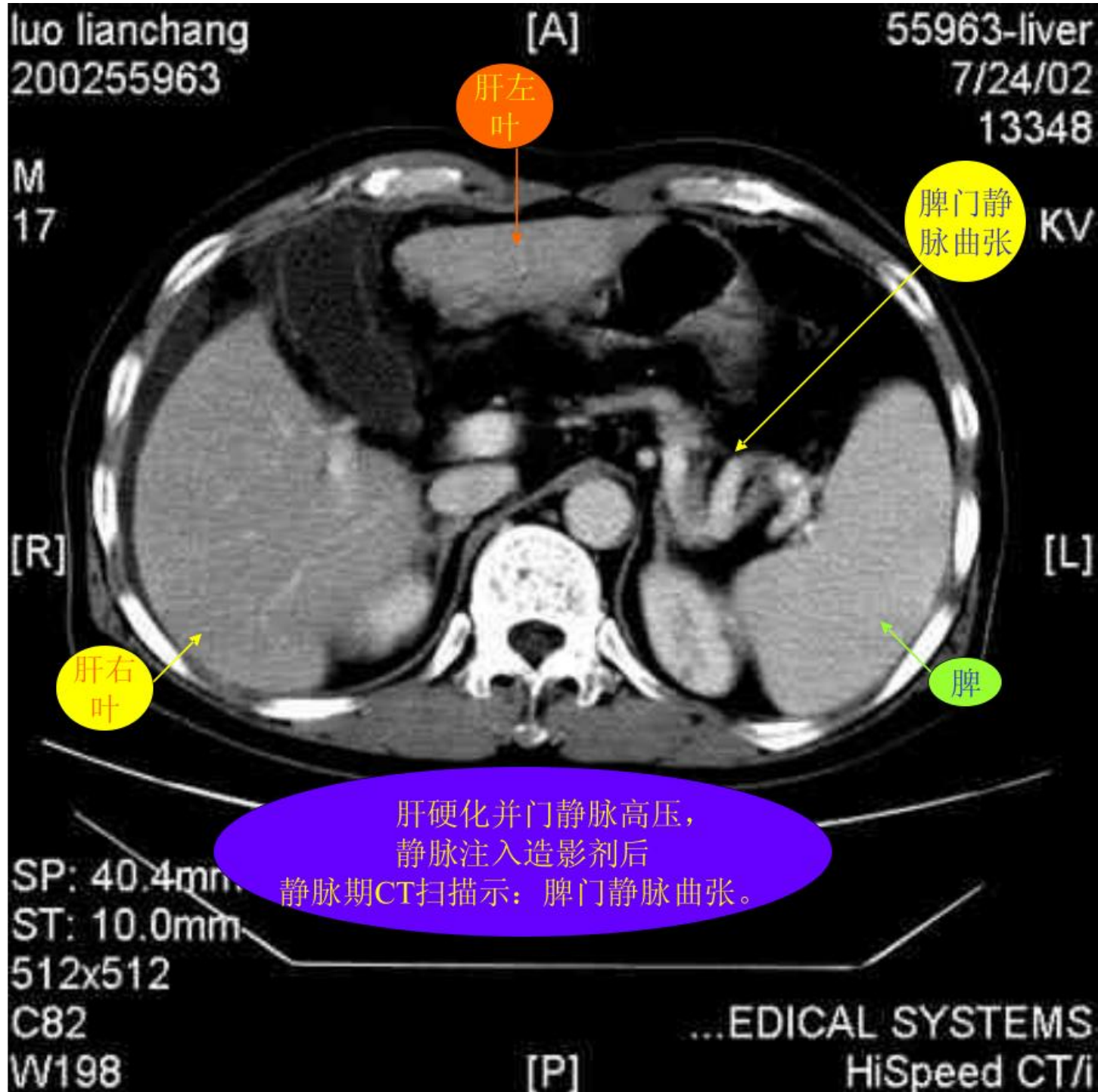

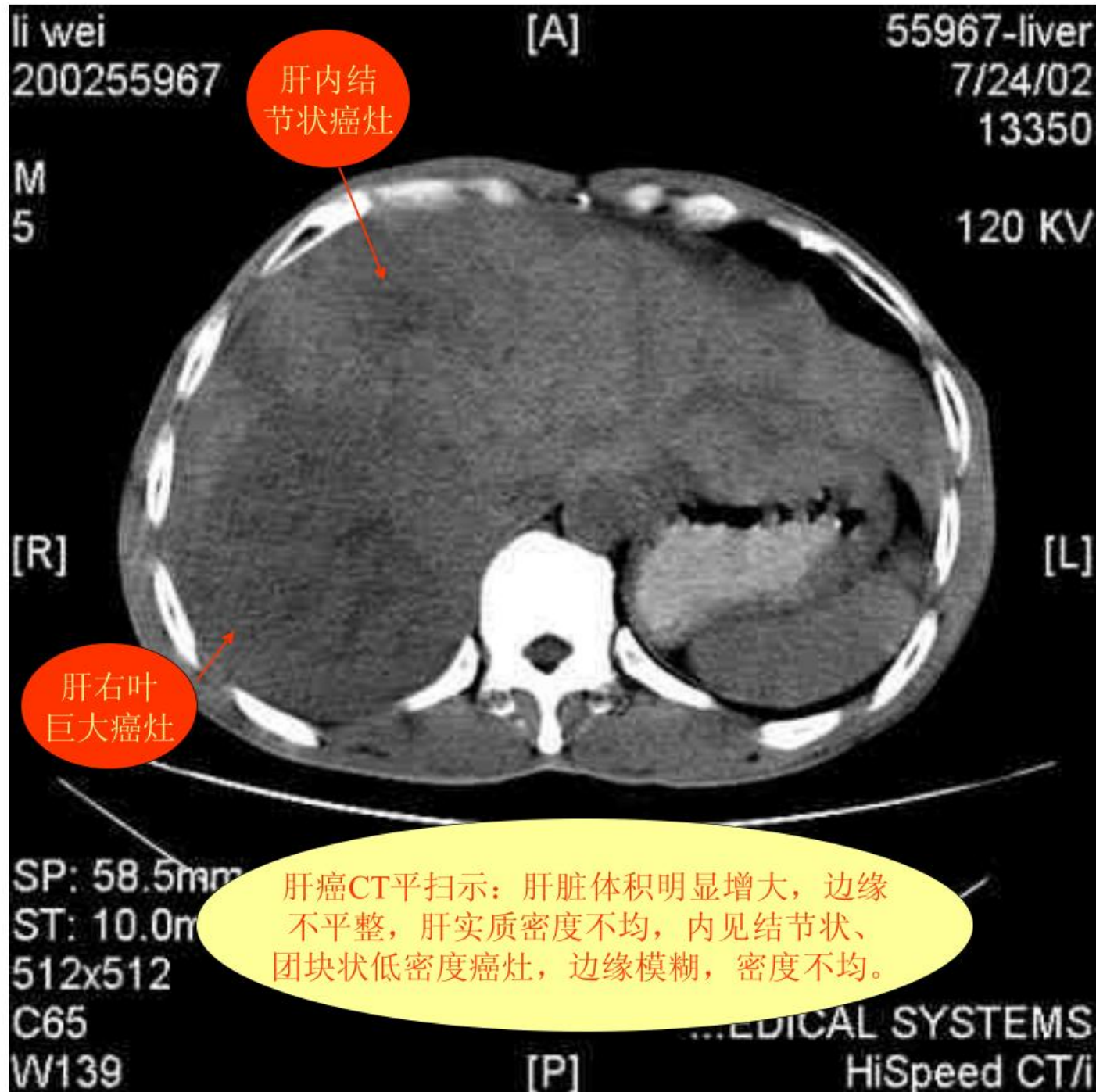

肝癌CT平扫示：肝脏体积明显增大，边缘不平整，肝实质密度不均，内见结节状、团块状低密度癌灶，边缘模糊，密度不均。









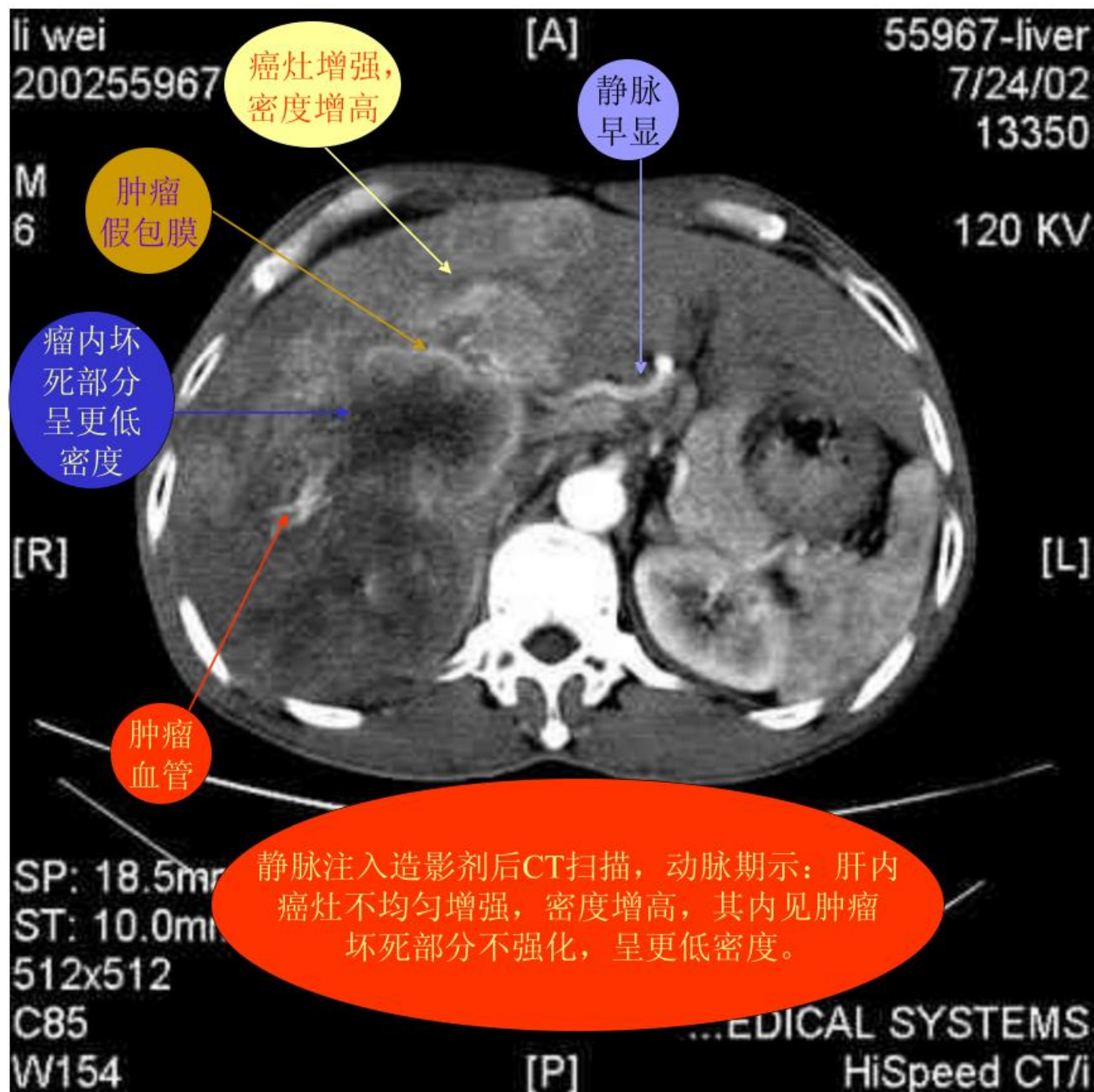

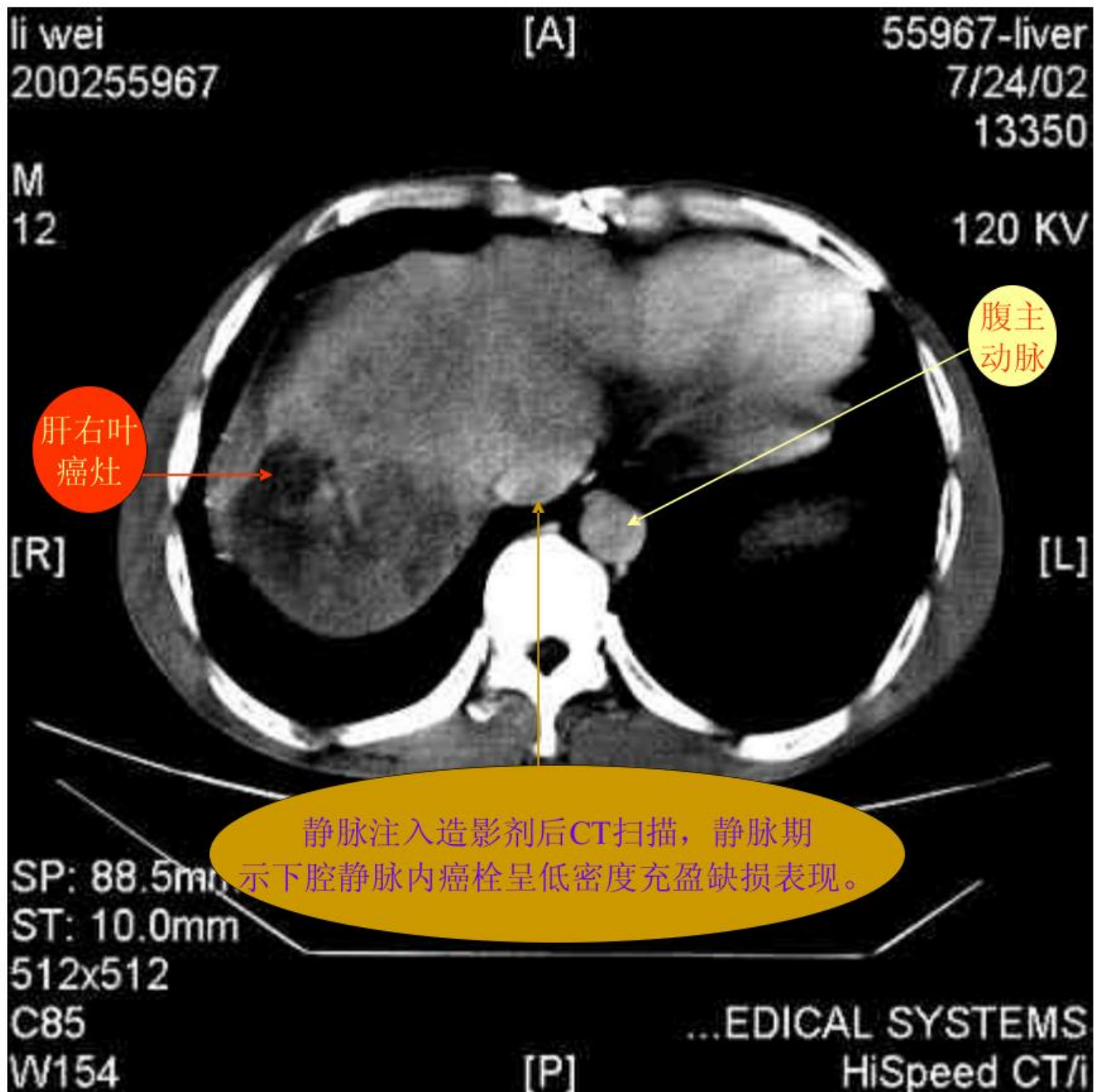

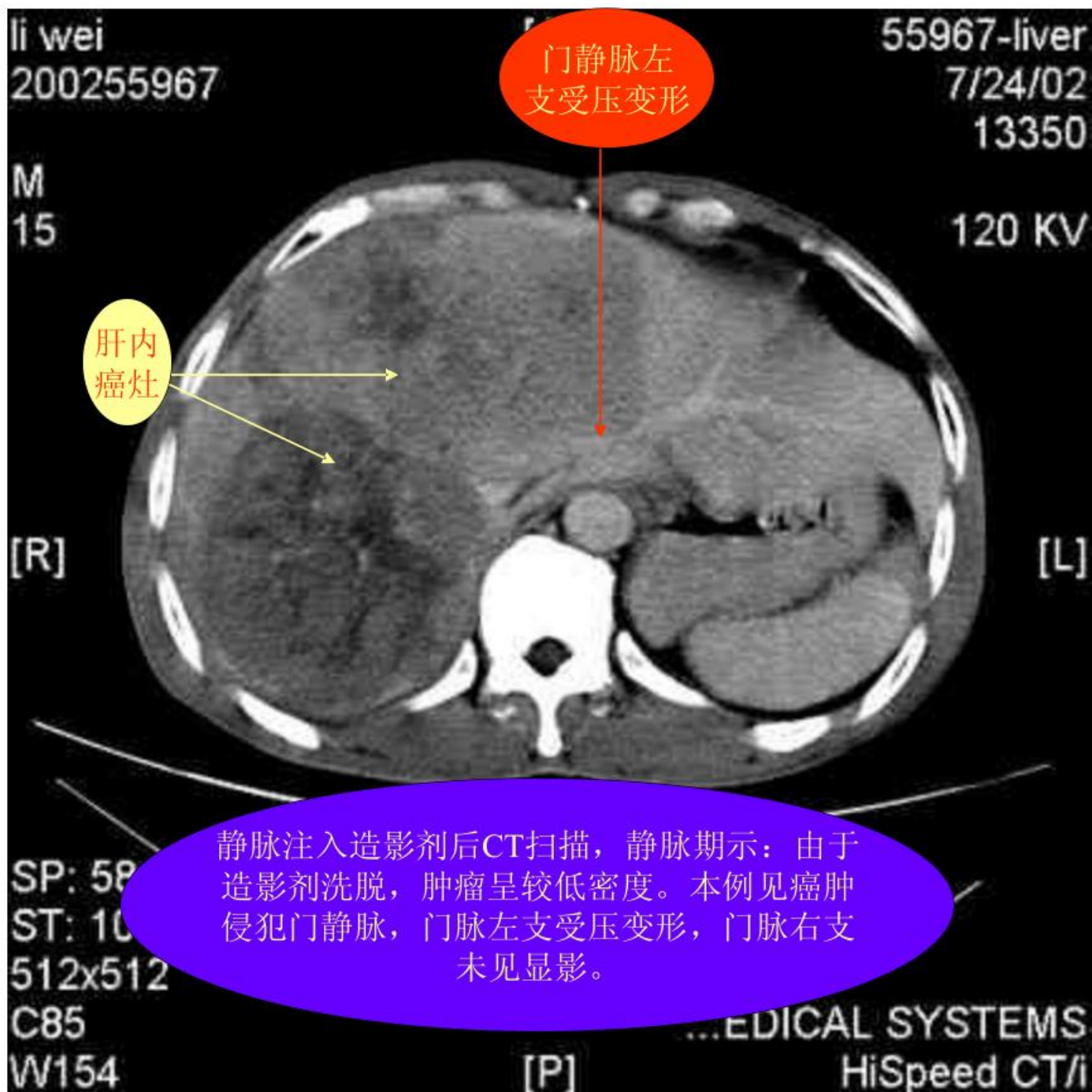

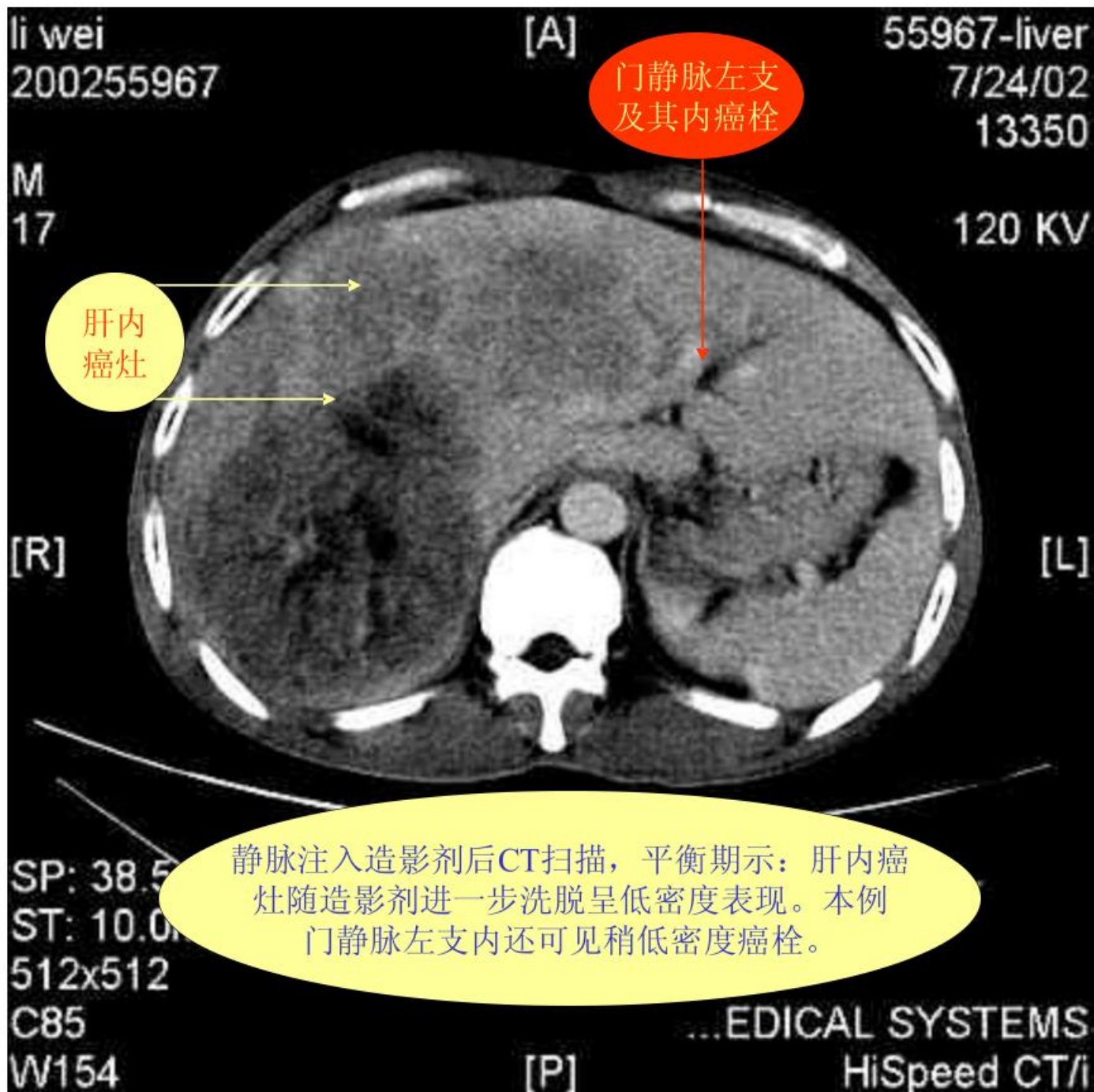

liu hao
200373181

[A]

73181-liver
7/10/03
33005

M
7

120 KV









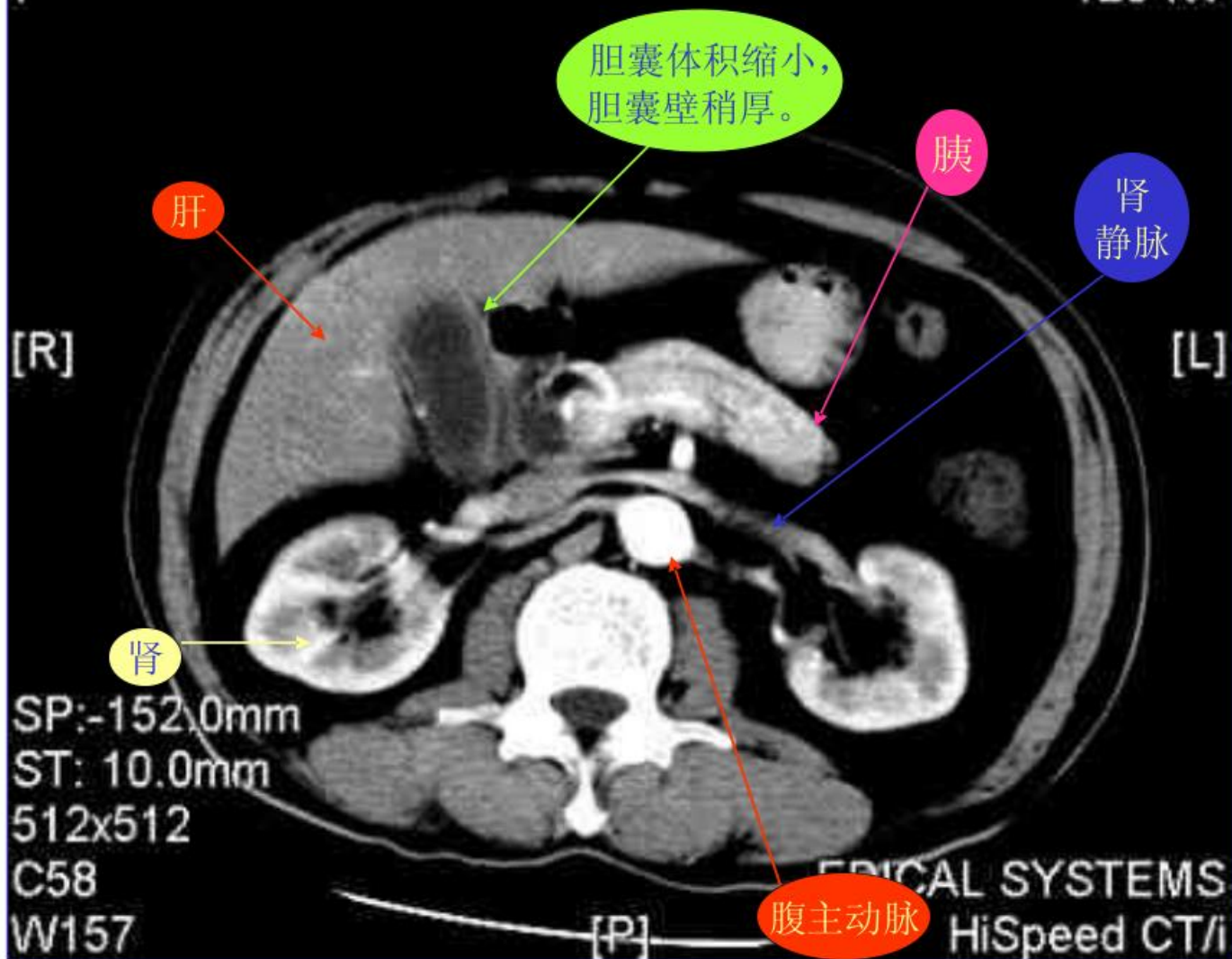

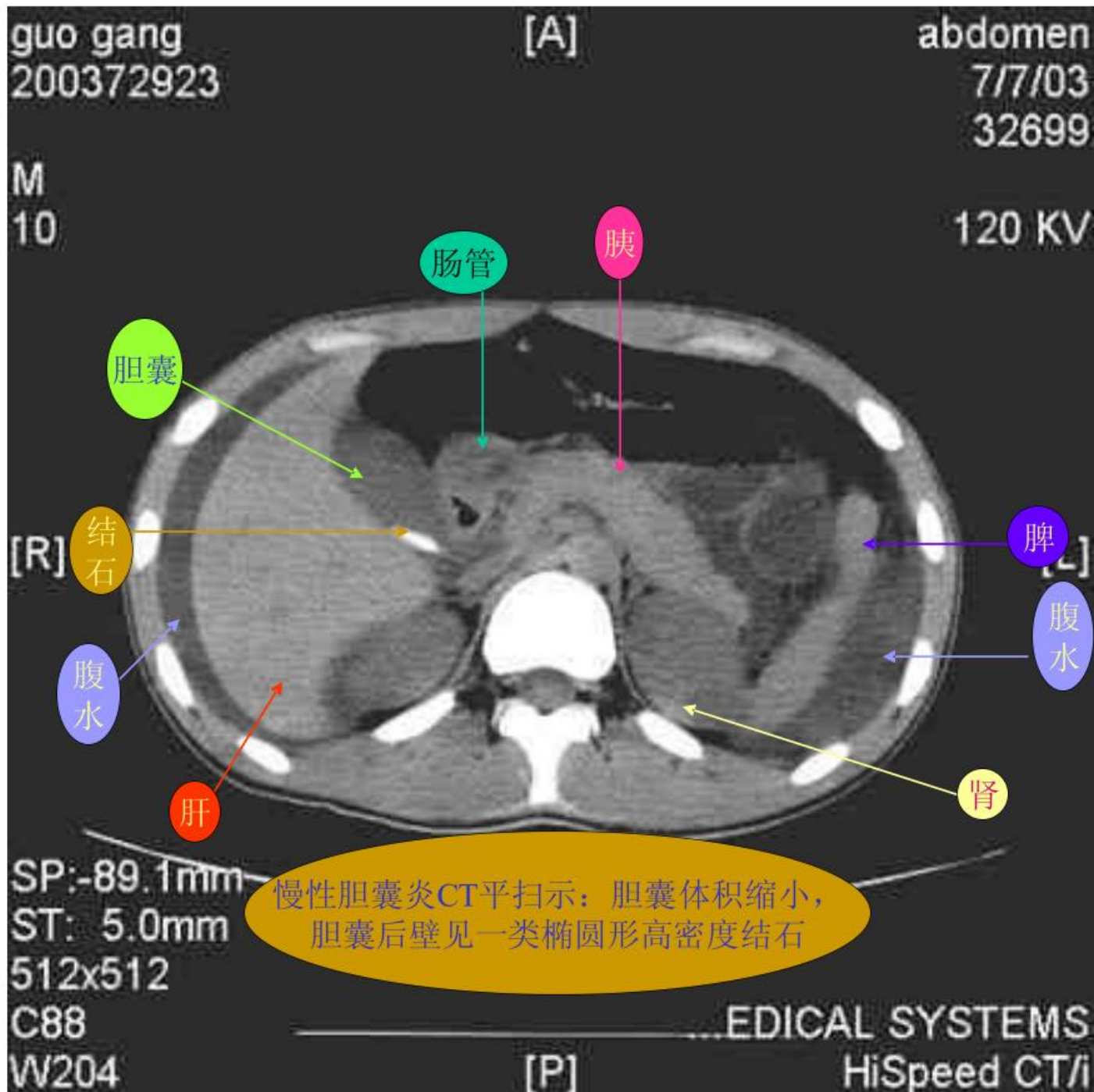

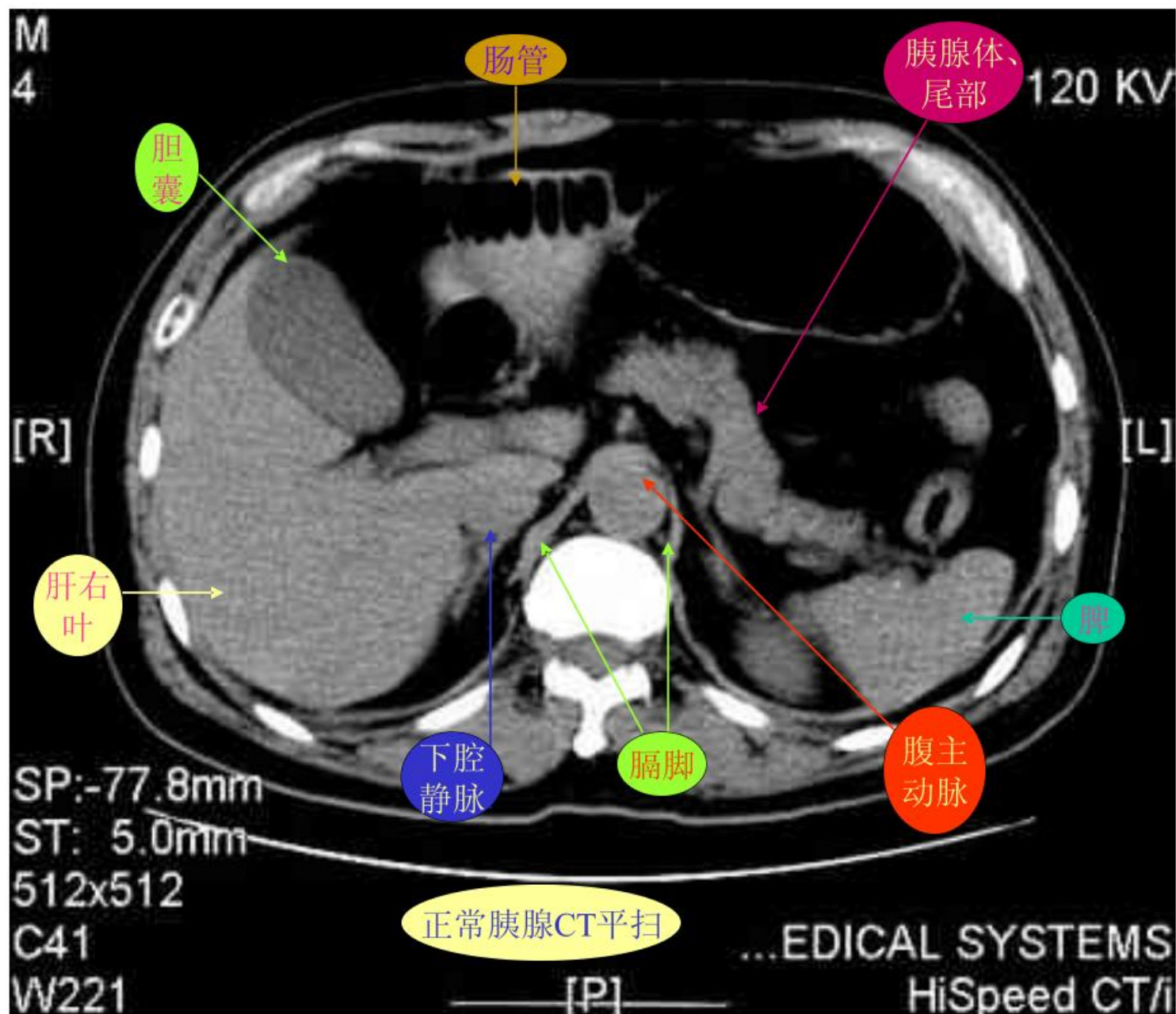

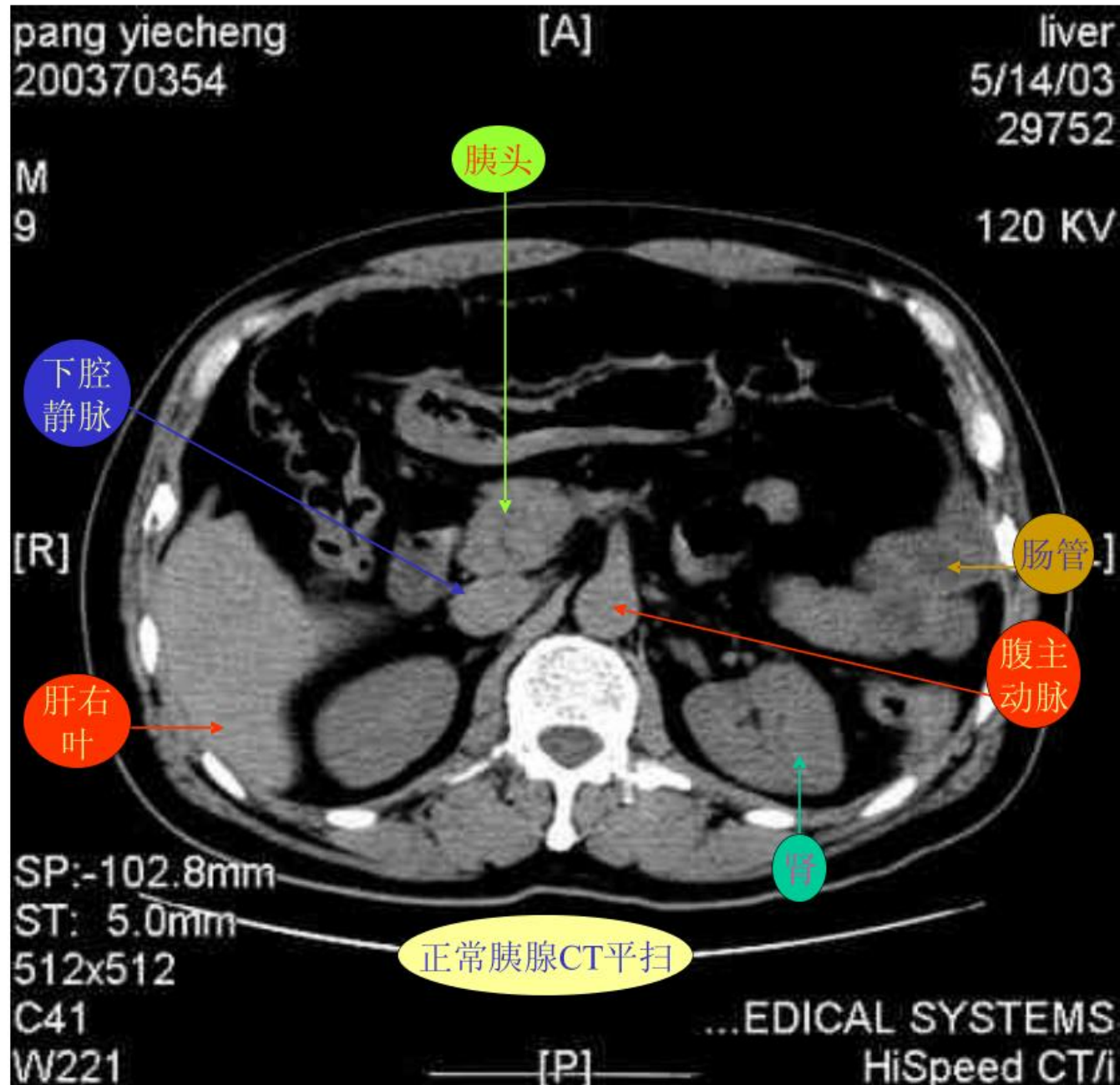

pang yiecheng
200370354

[A]

liver
5/14/03
29752

M
4

120 KV

[R]

[L]

SP: -77.8mm
ST: 5.0mm
512x512
C92
W314



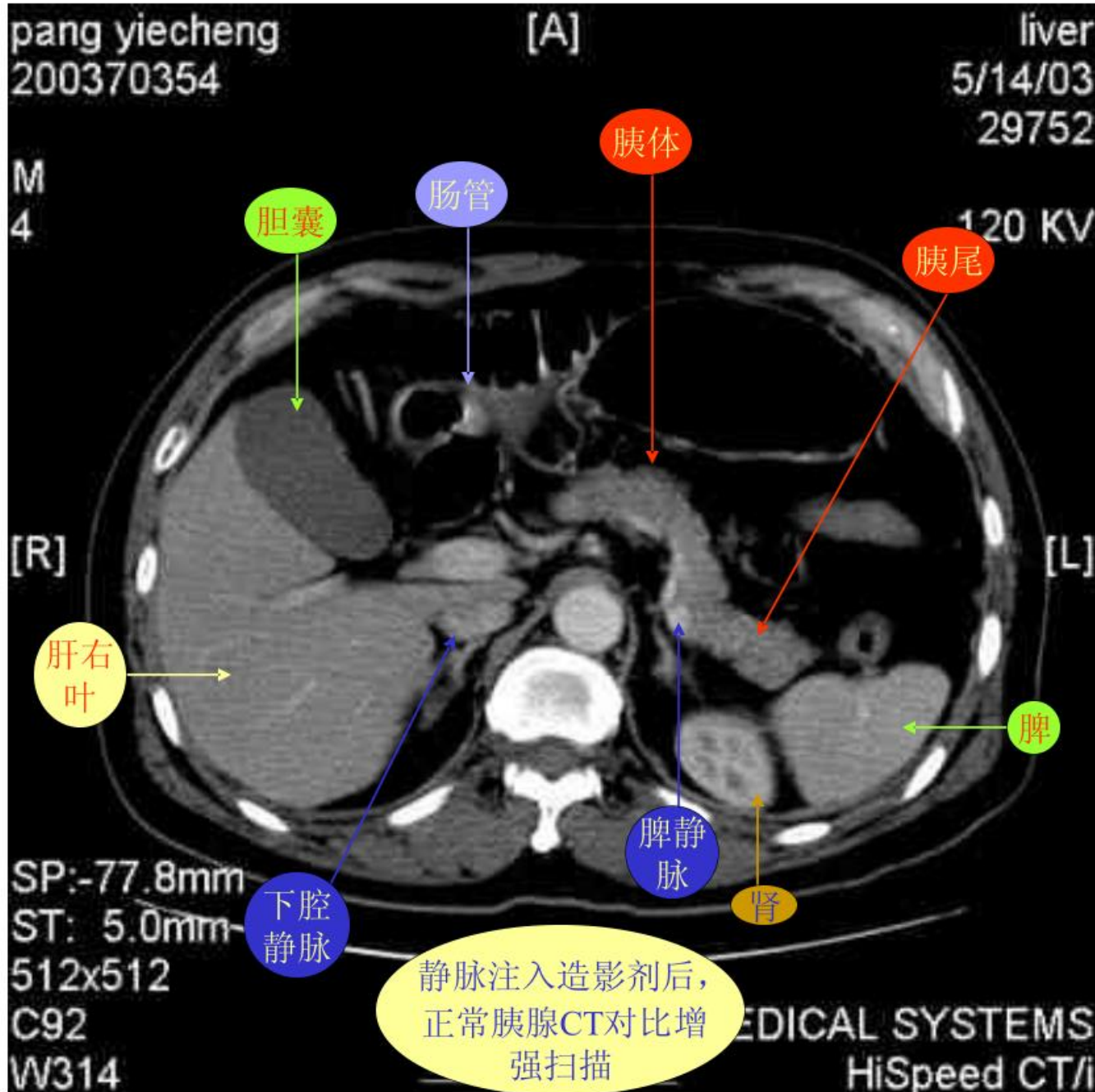

静脉注入造影剂后,
正常胰腺CT对比增
强扫描

MEDICAL SYSTEMS
HiSpeed CT/i

pang yiecheng
200370354

[A]

liver
5/14/03
29752

M
8

120 KV

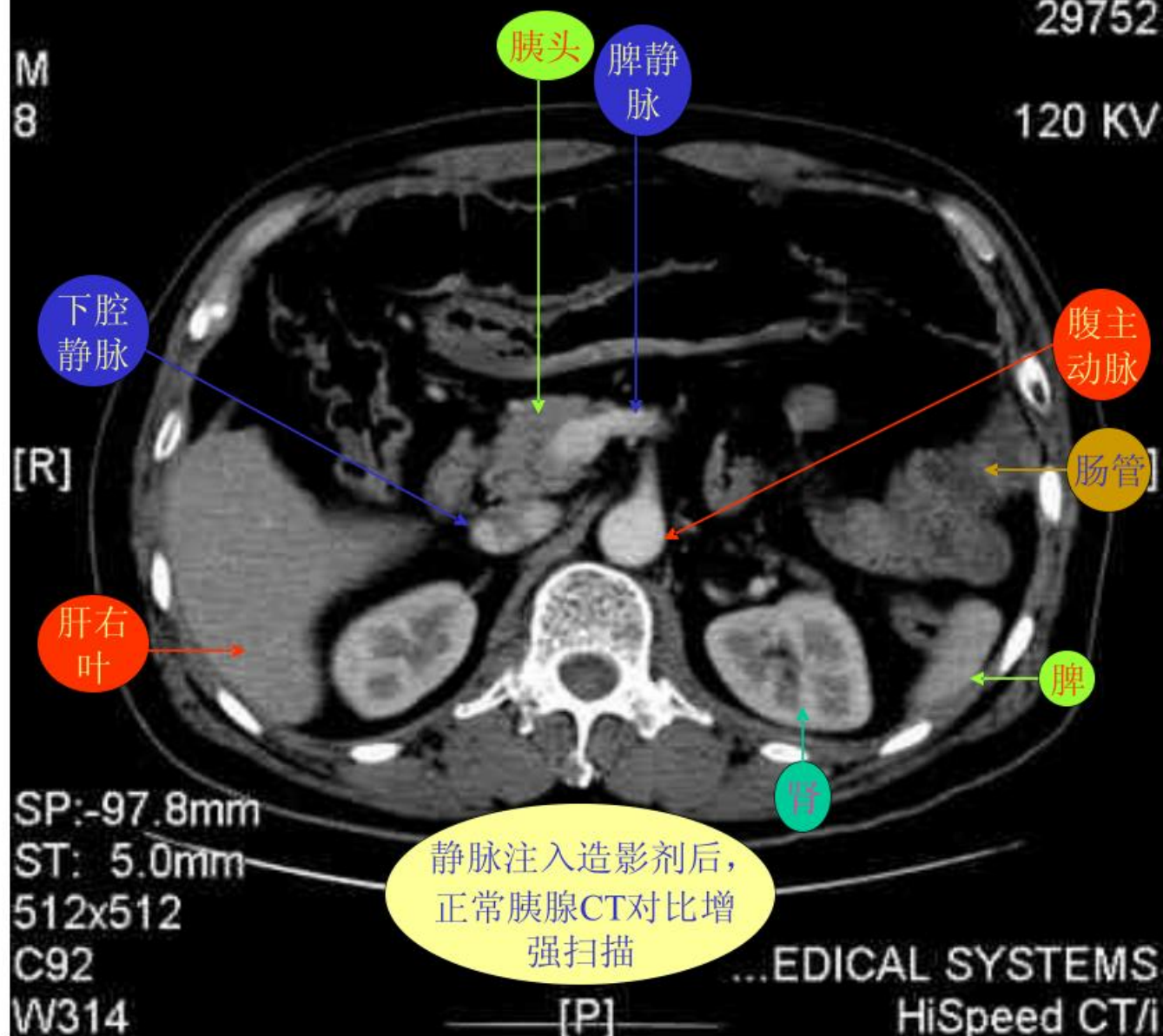

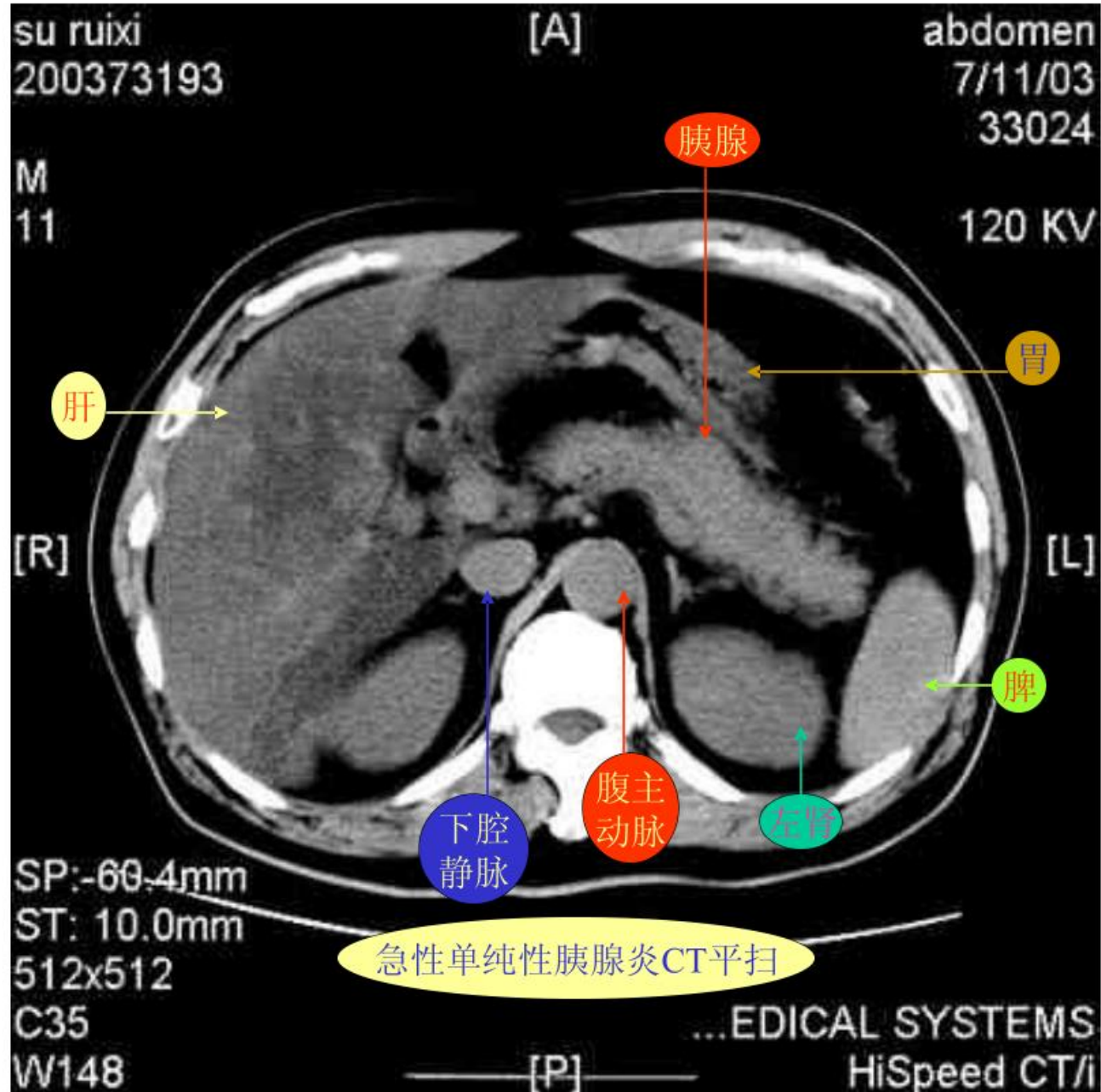

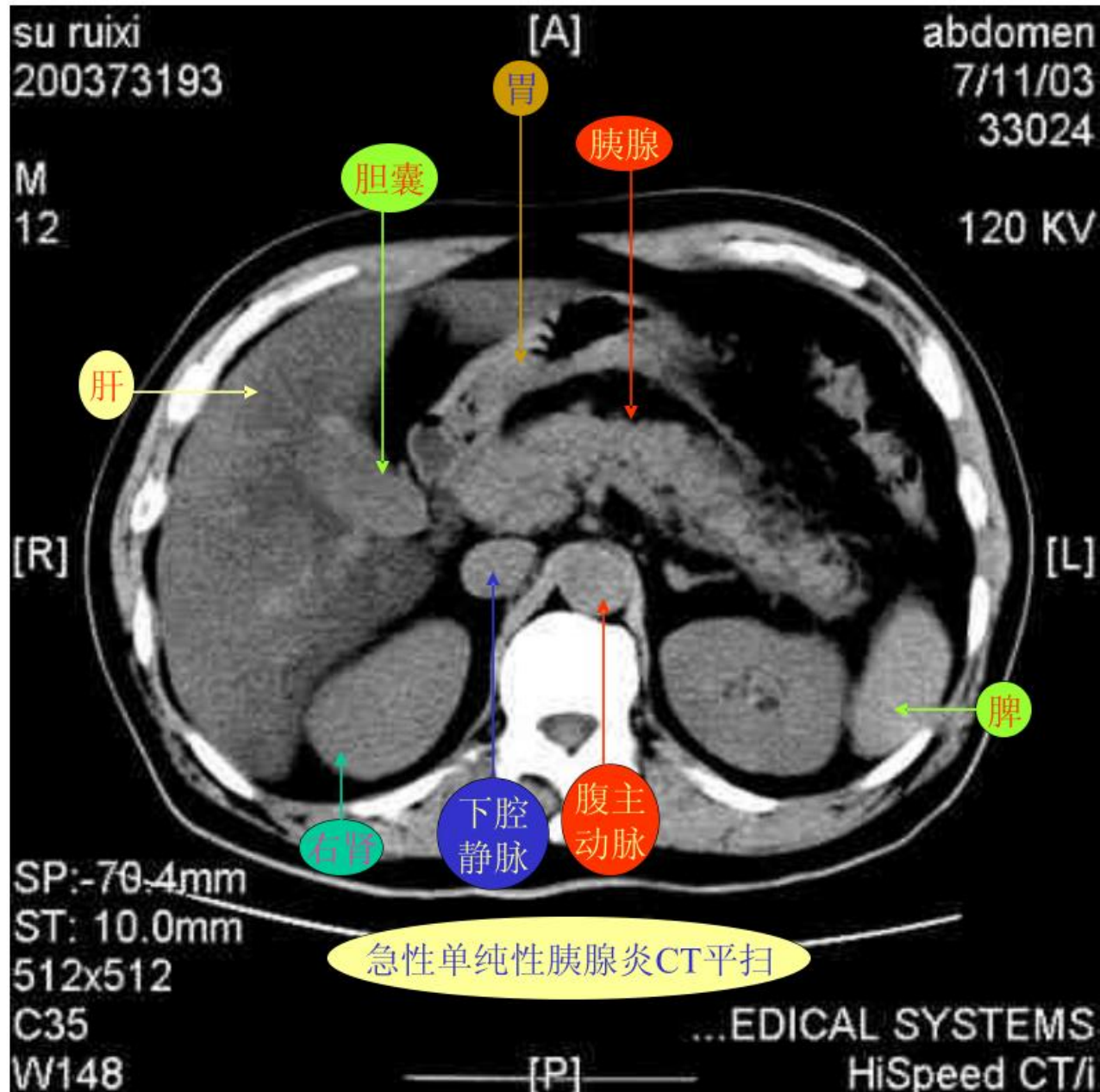

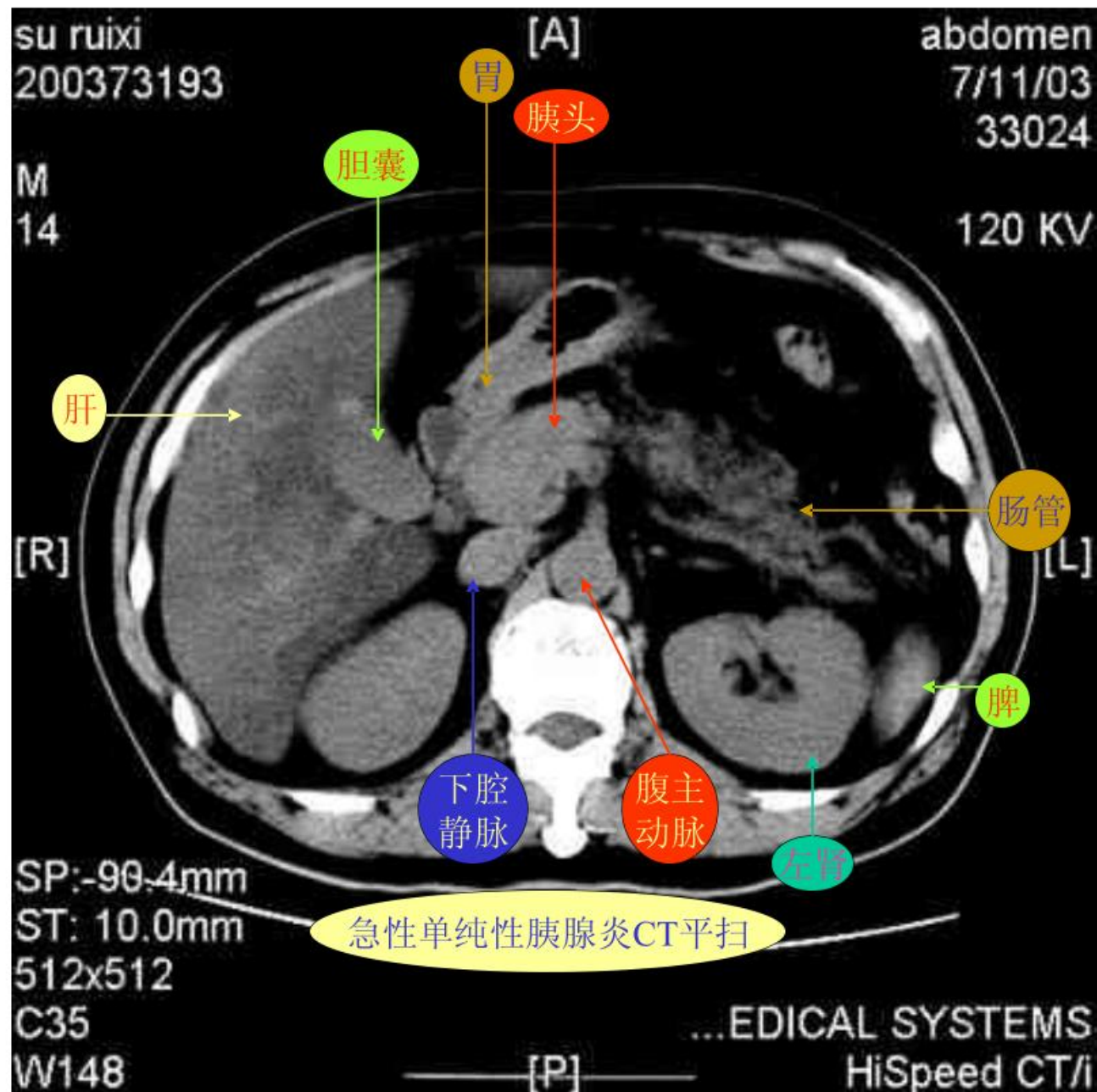

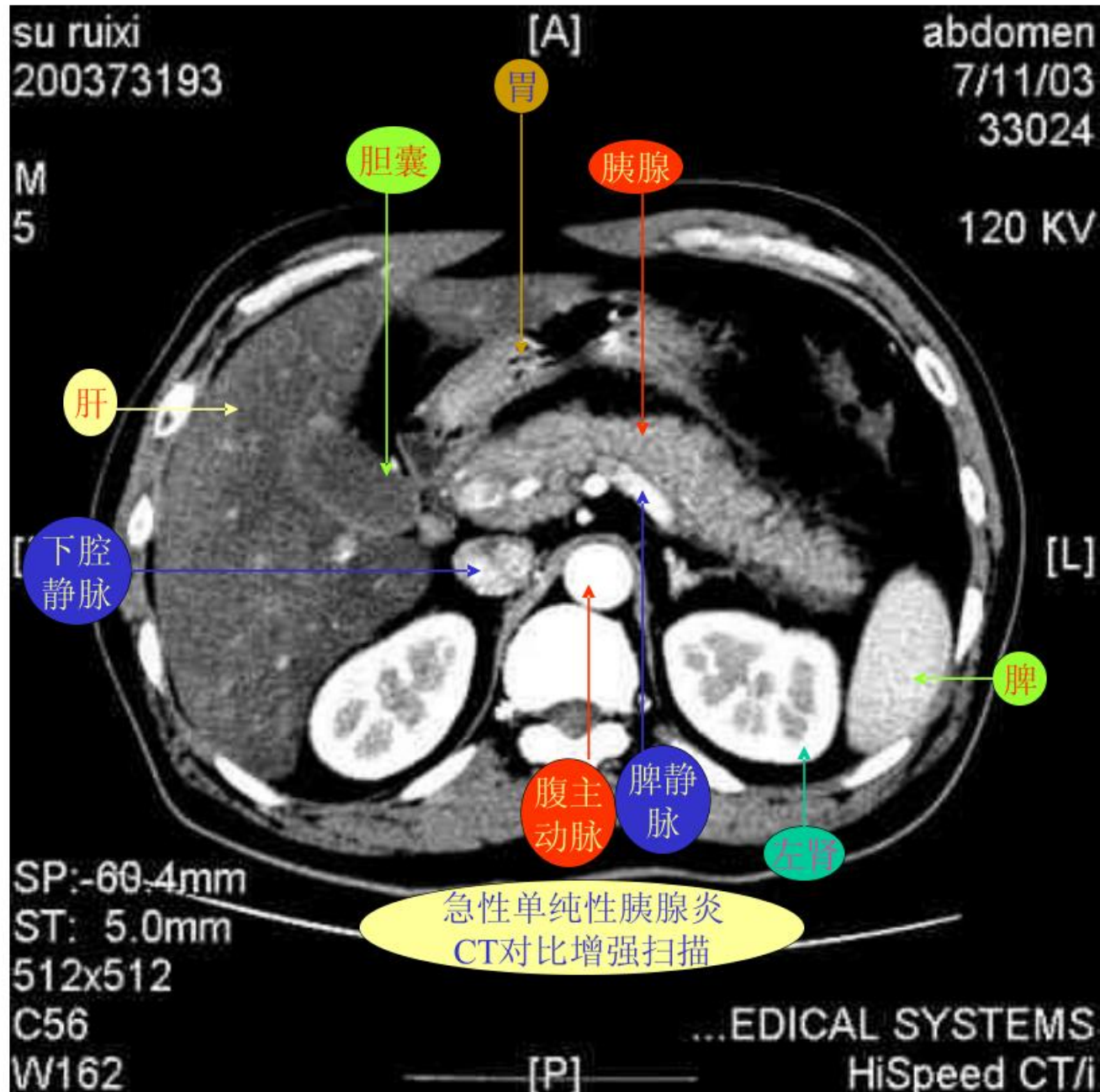

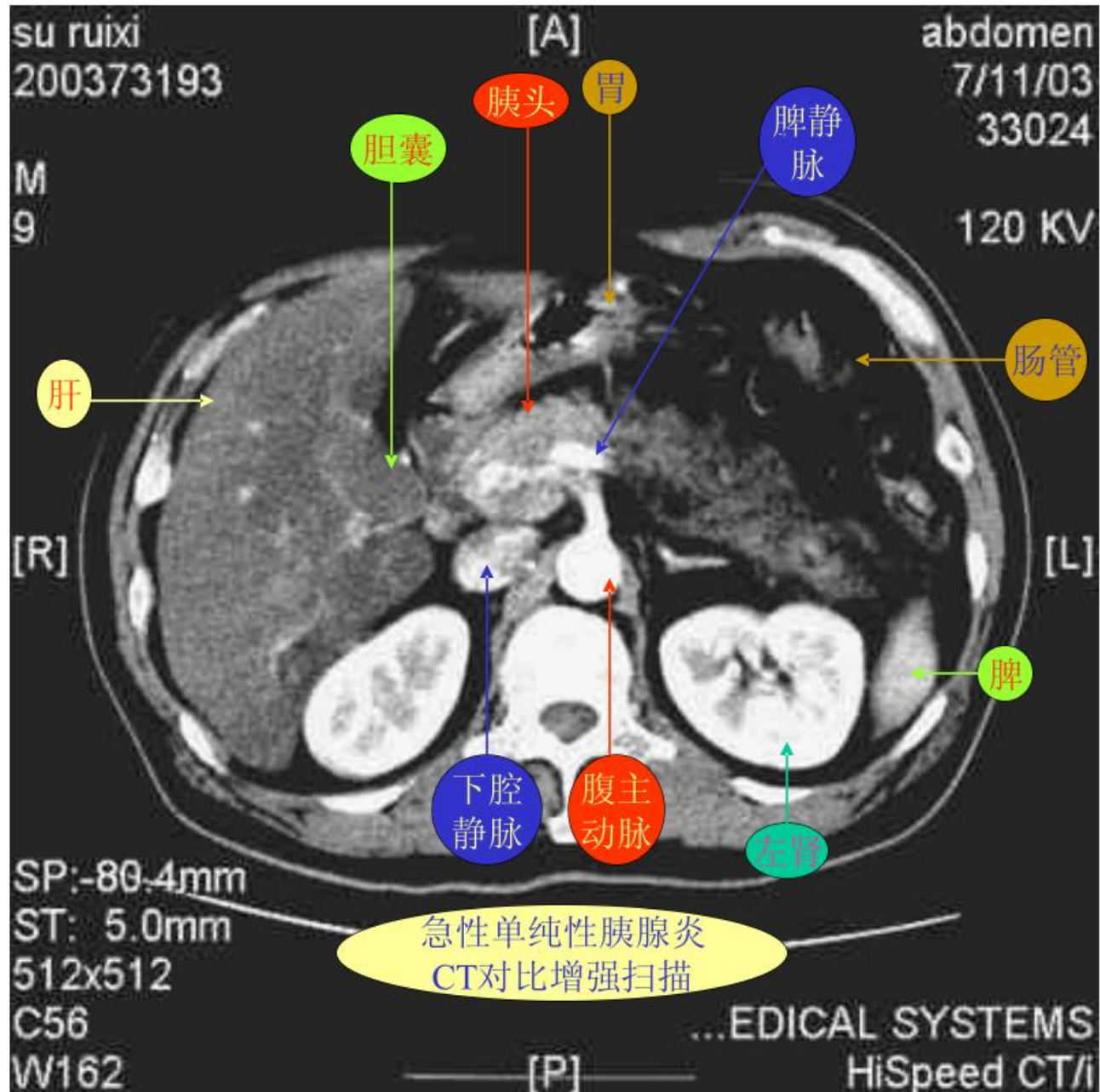

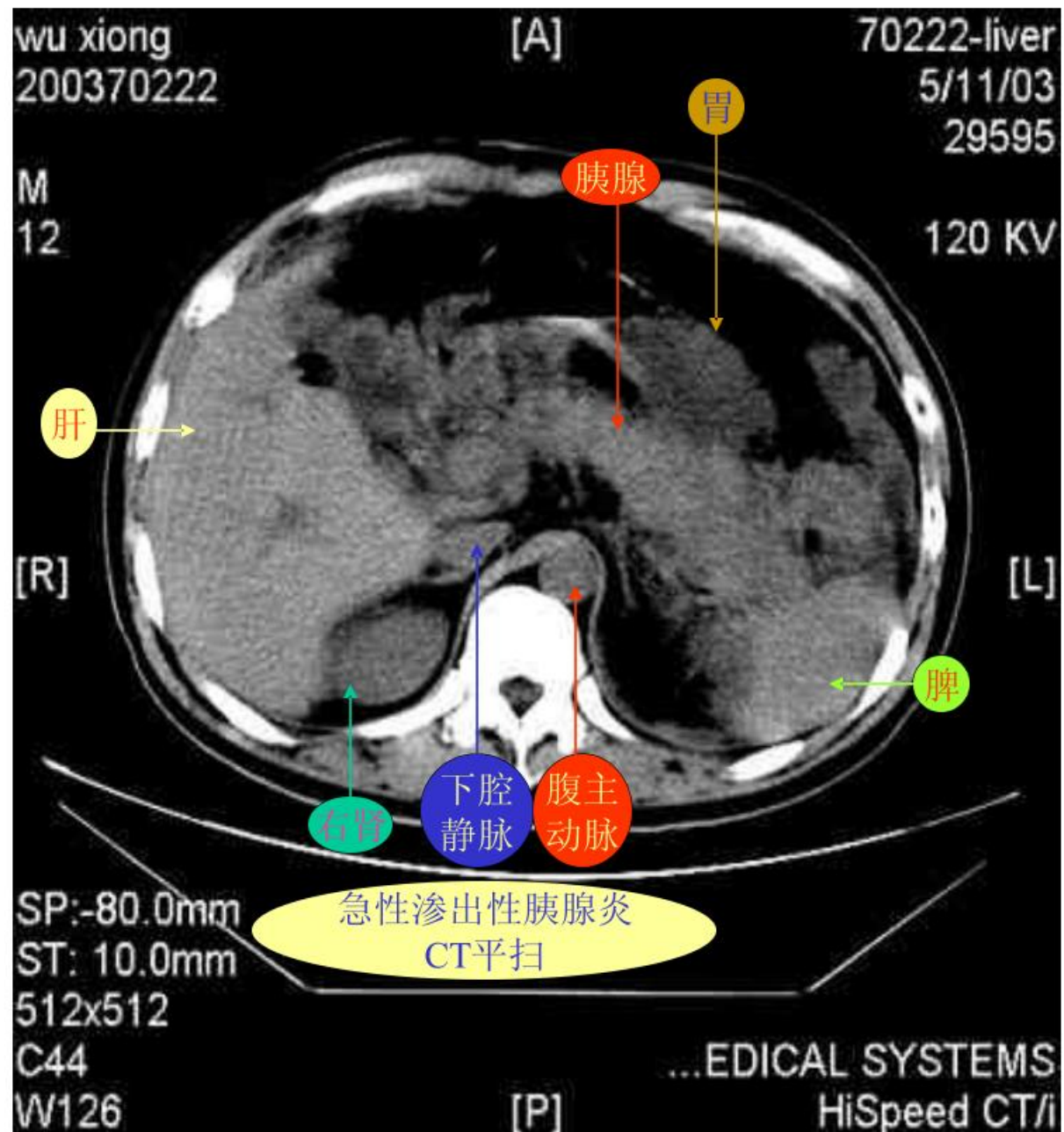

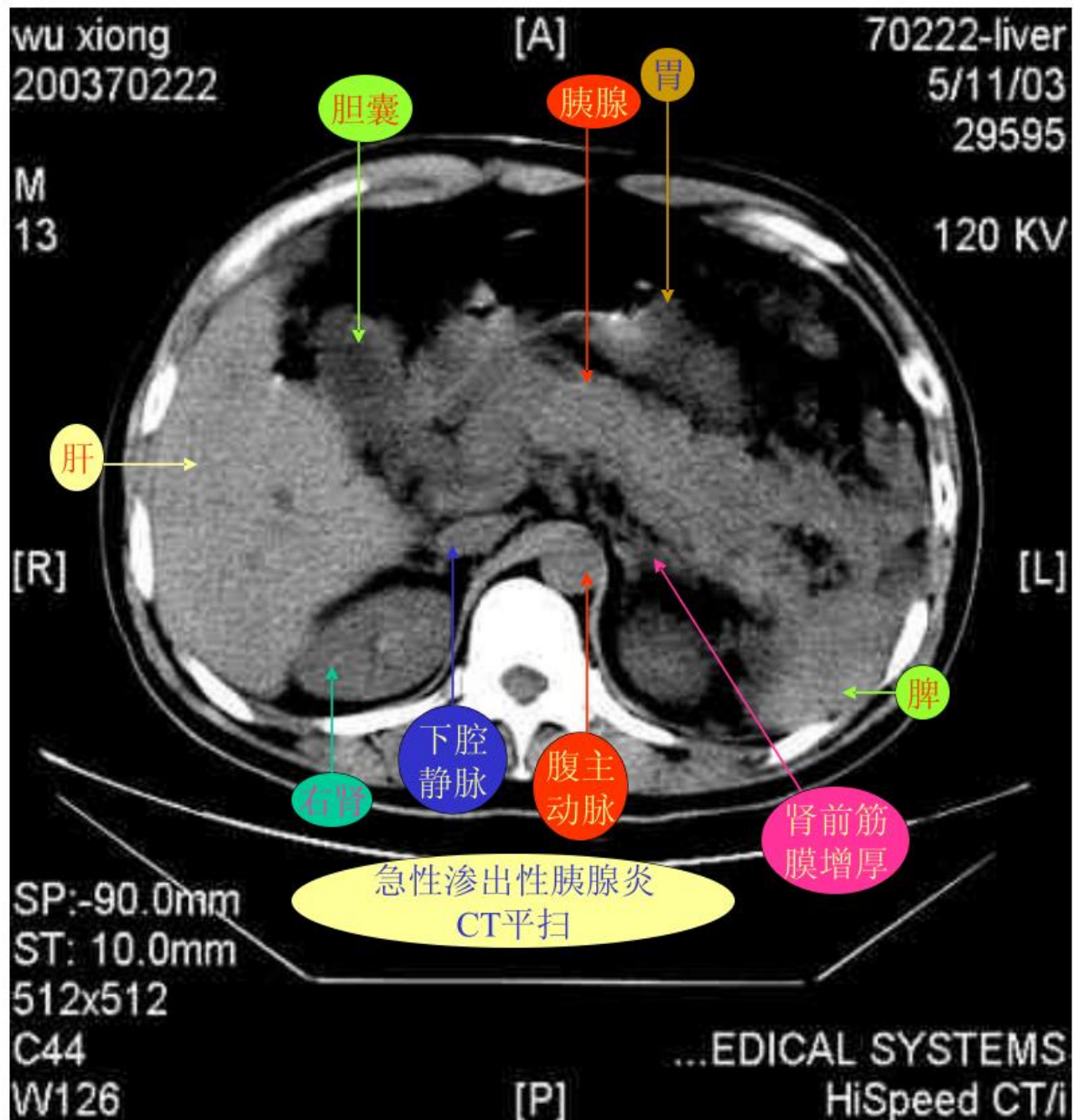

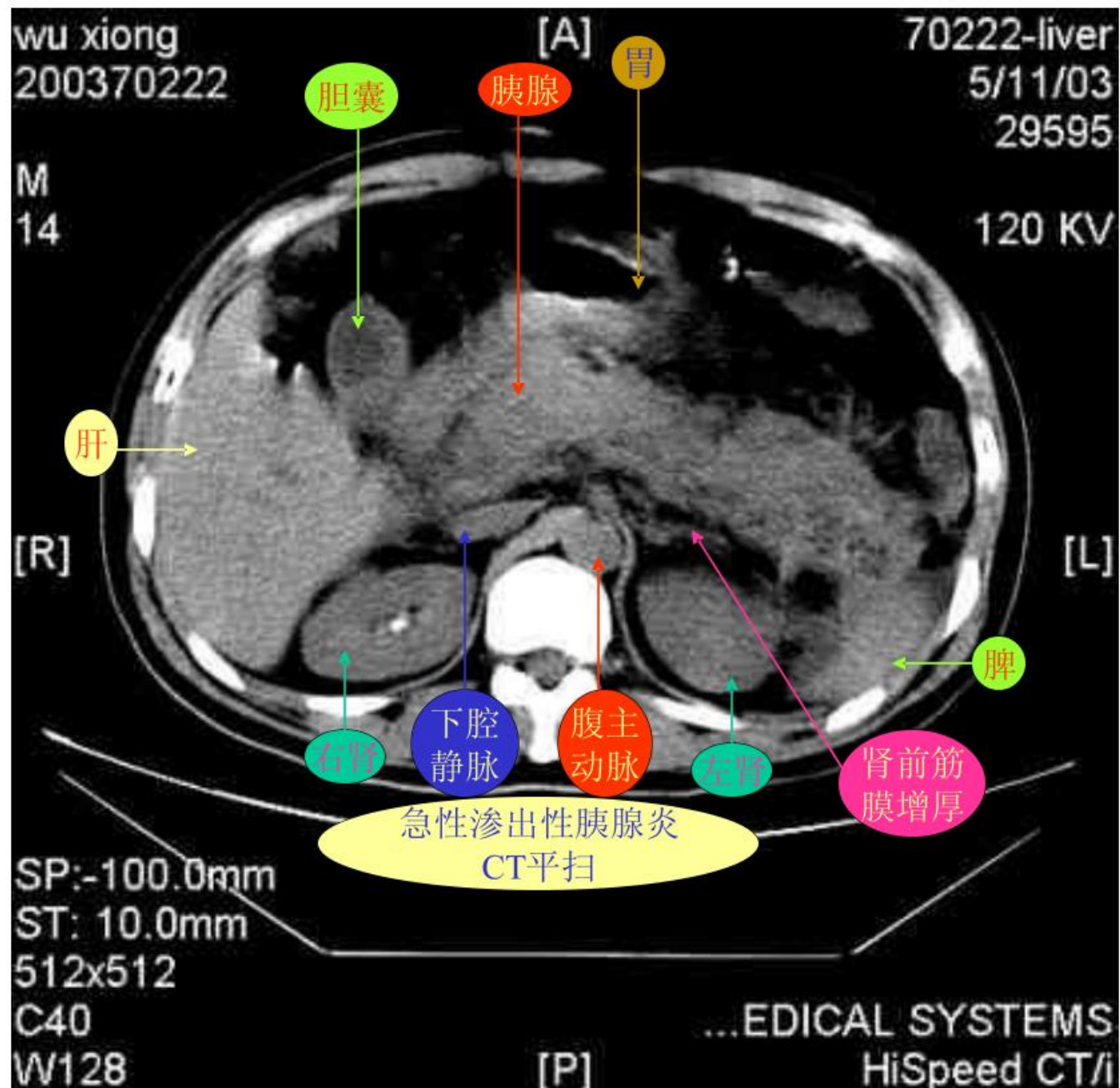

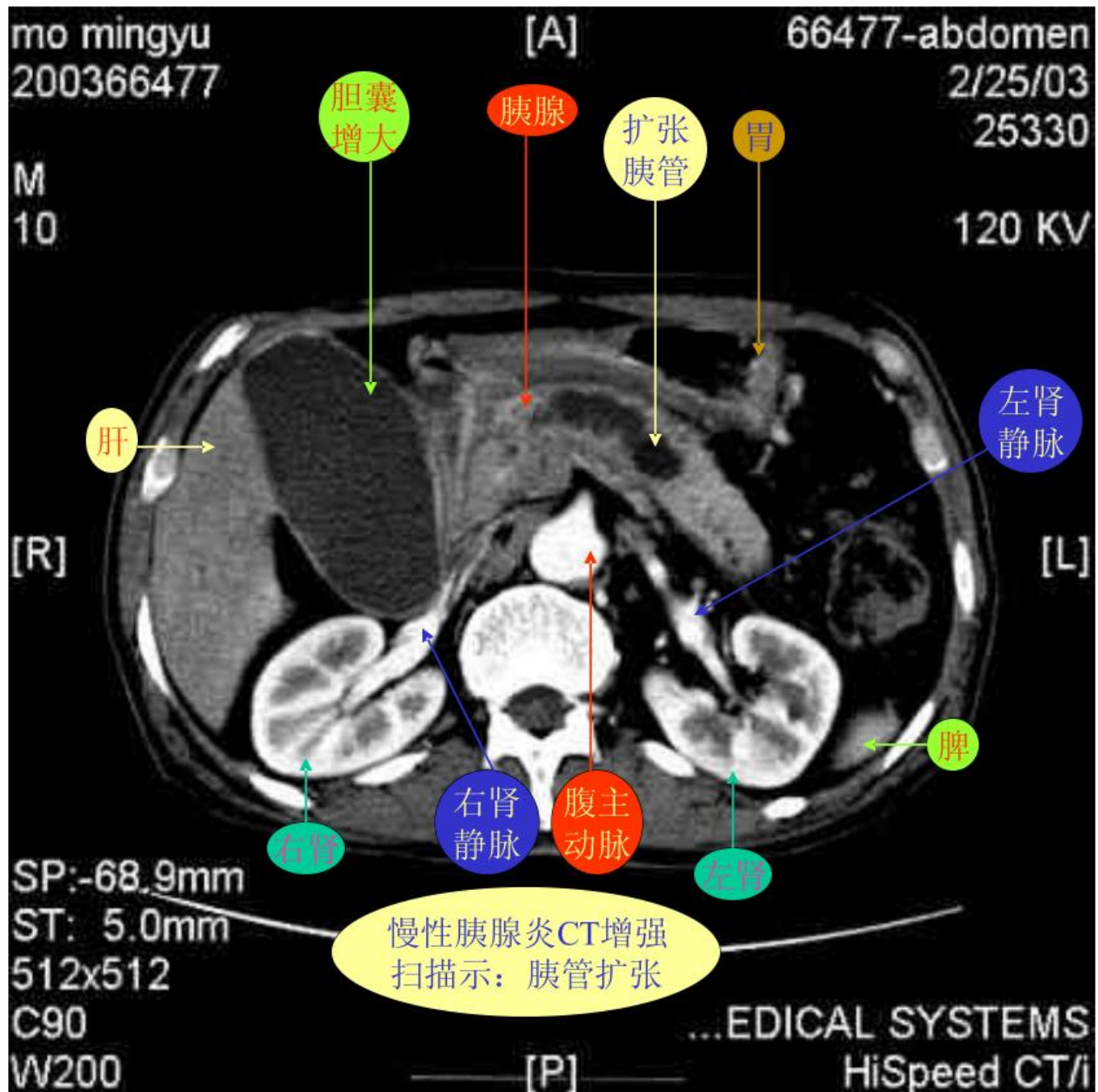

han zongzhao
200370451

abdomen
5/16/03
29866

M
6

120 KV

[R]

[L]

SP:-26.1mm
ST: 10.0mm
512x512
C59
W130

...EDICAL SYSTEMS
HiSpeed CT/i

