

正常颈部解剖的 C T 表现

会厌襞

舌骨体

舌骨小角

舌骨大角

颈总动脉

下颌下腺

咽腔

颈内静脉

胸锁乳突肌

甲状软骨上角



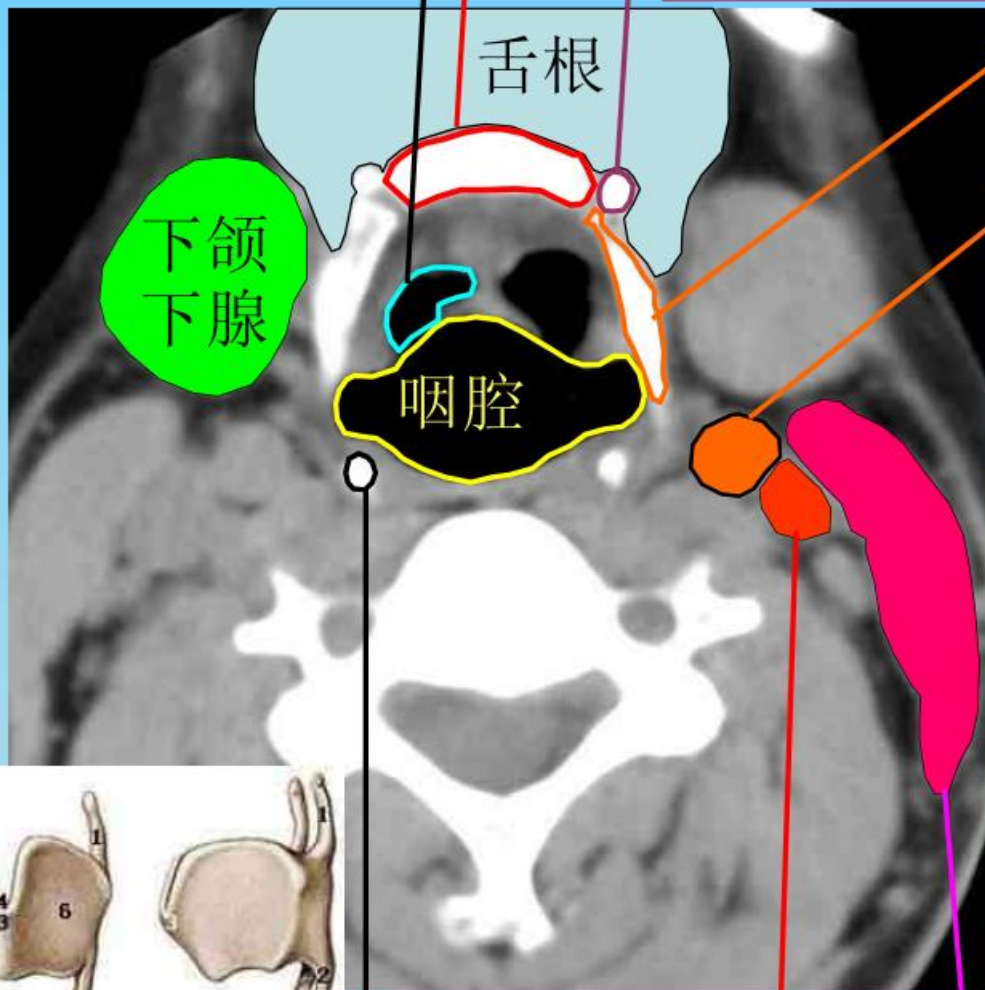

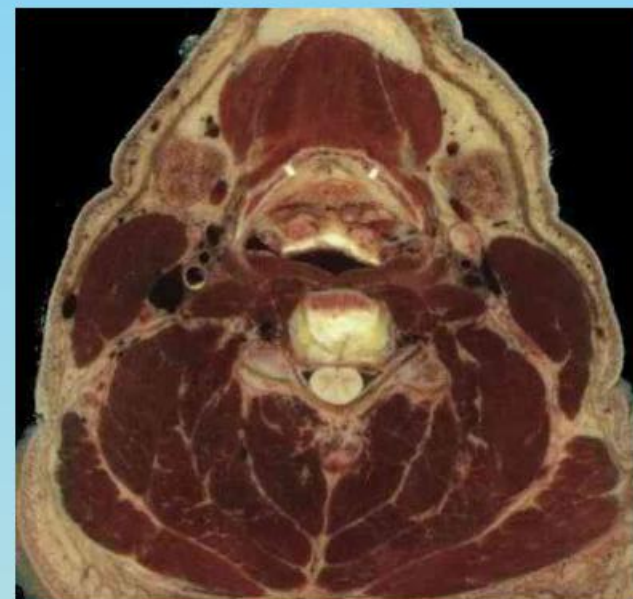

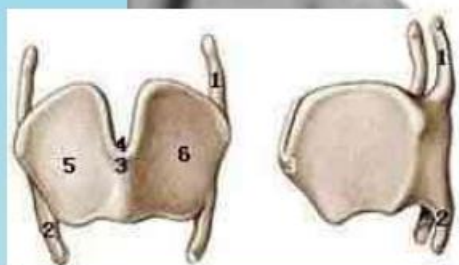

颈阔肌

会厌

杓状会厌襞

舌骨下肌

甲状软骨左板



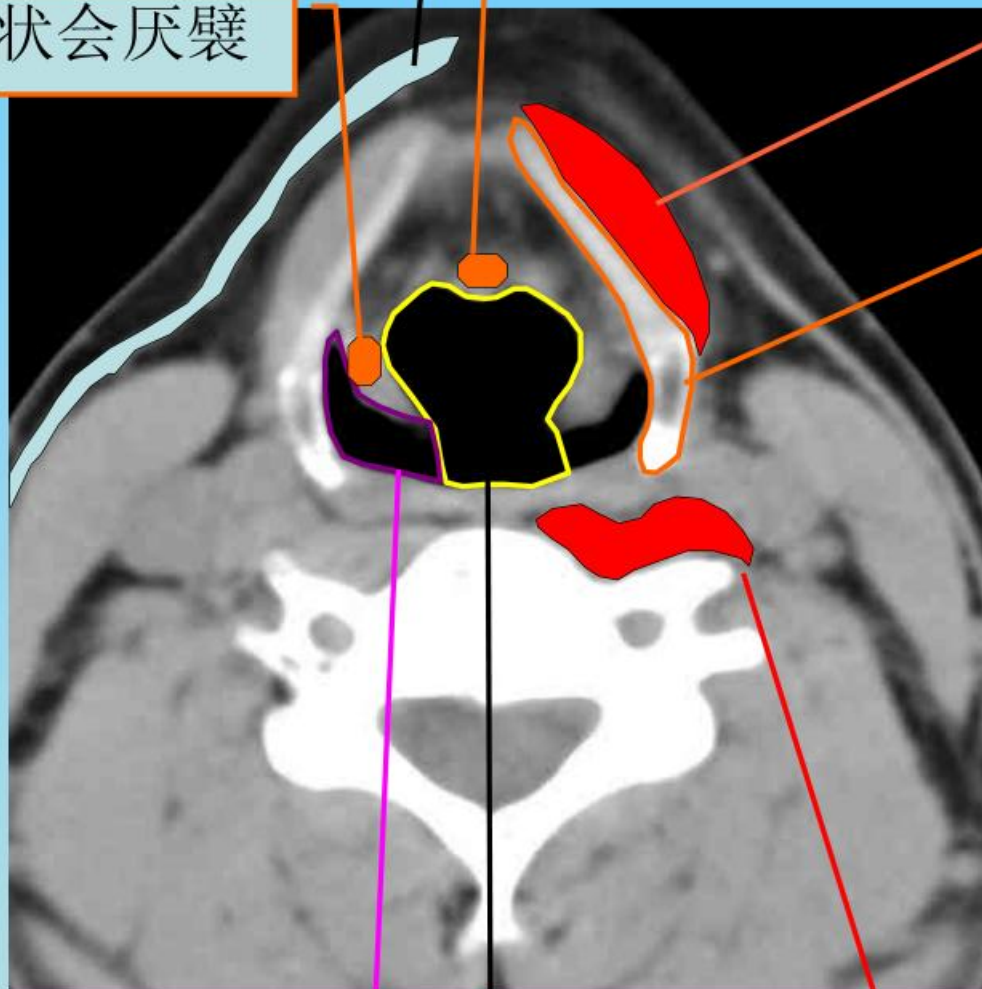

梨状隐窝

咽腔

颈长肌



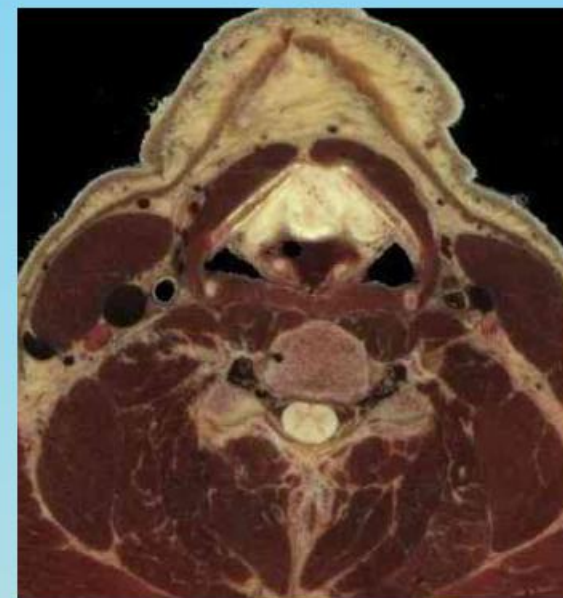

甲状软骨

声门裂

声襞

颈内静脉

杓状软骨

环状软骨

颈总动脉



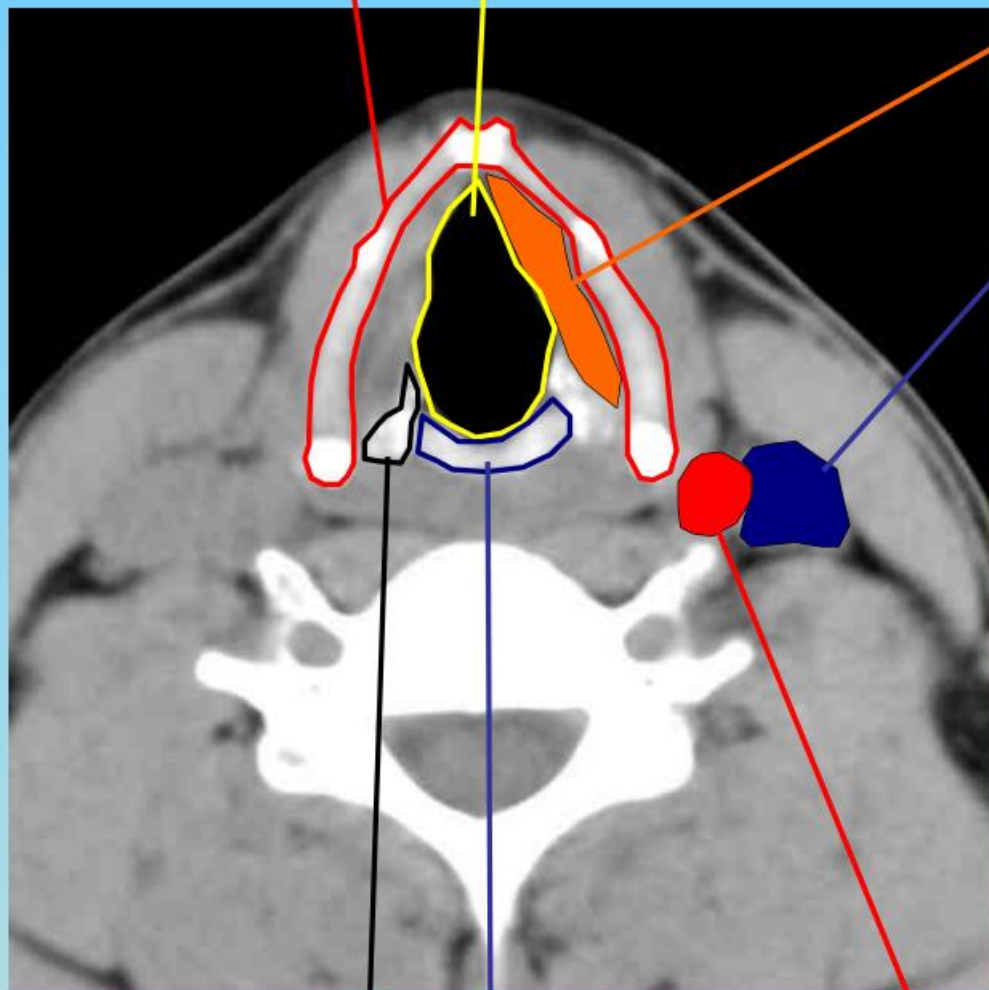

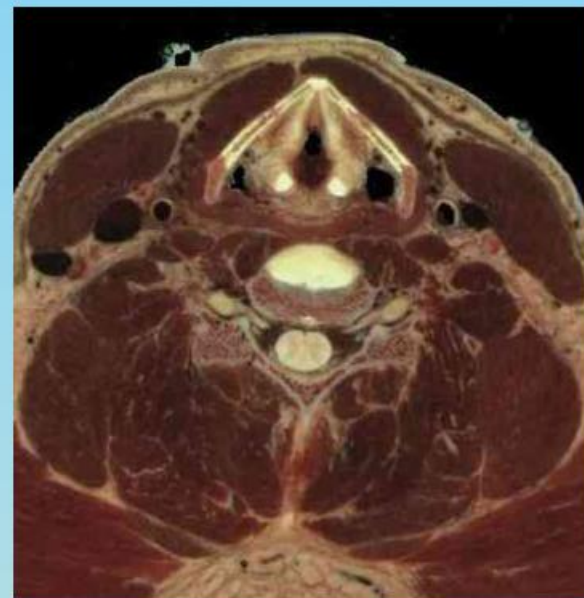

甲状软骨

声门下腔

甲状腺

环状软骨

甲状软骨下角



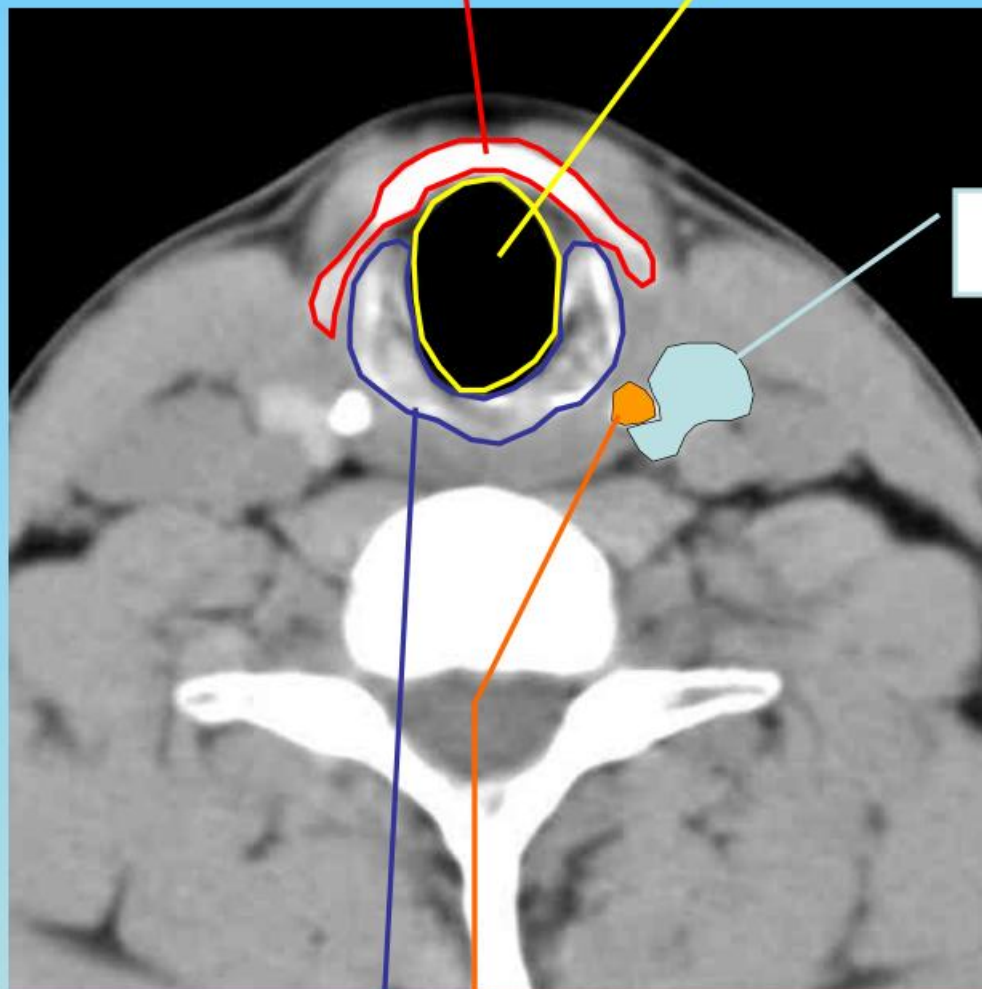

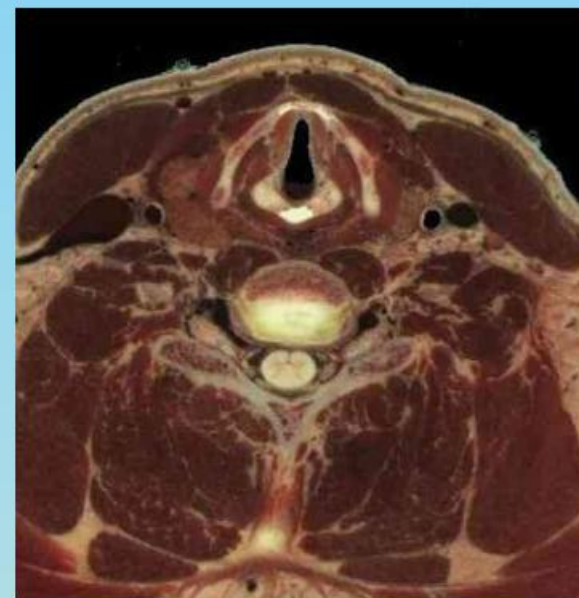

环状软骨

声门下腔

舌骨下肌

甲状腺

胸锁乳突肌

食管



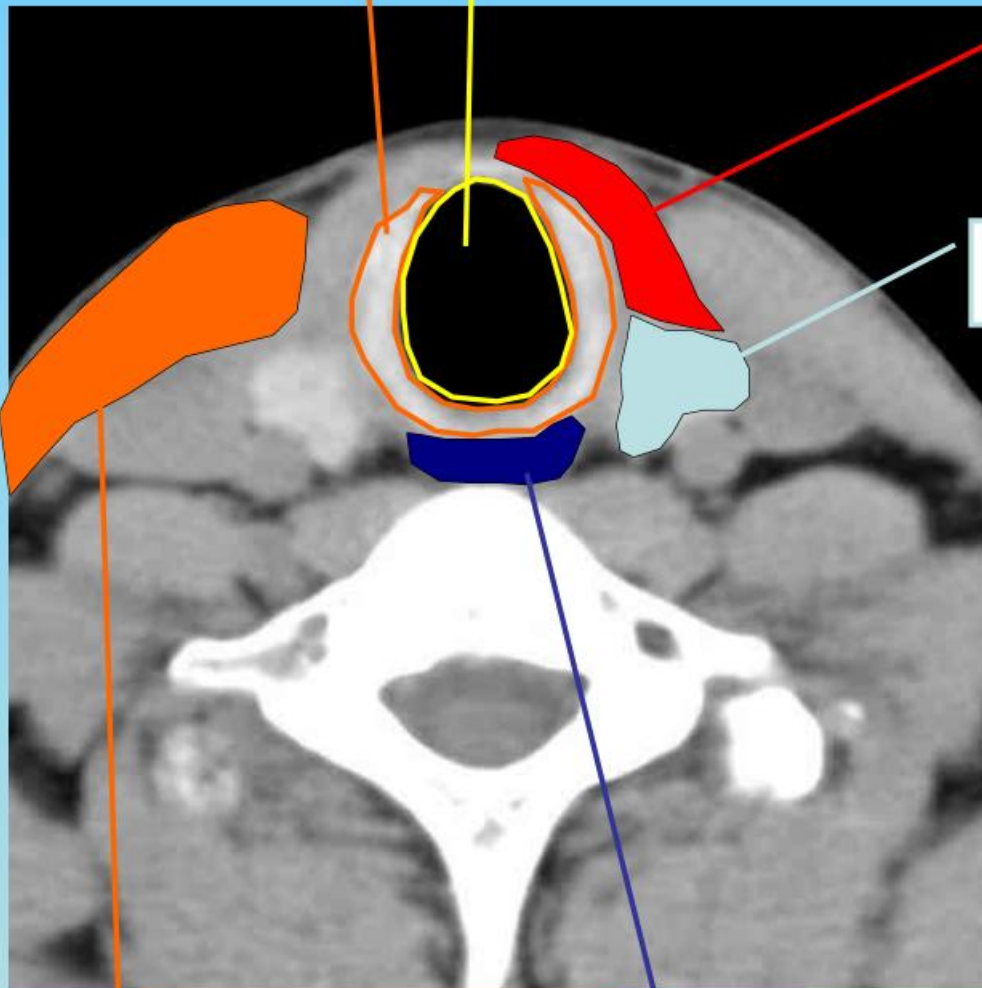

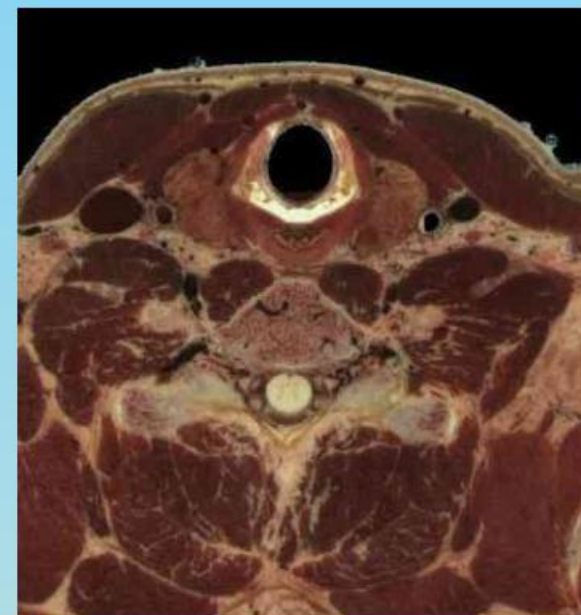

气管

甲状腺

颈内静脉

食管

颈总动脉



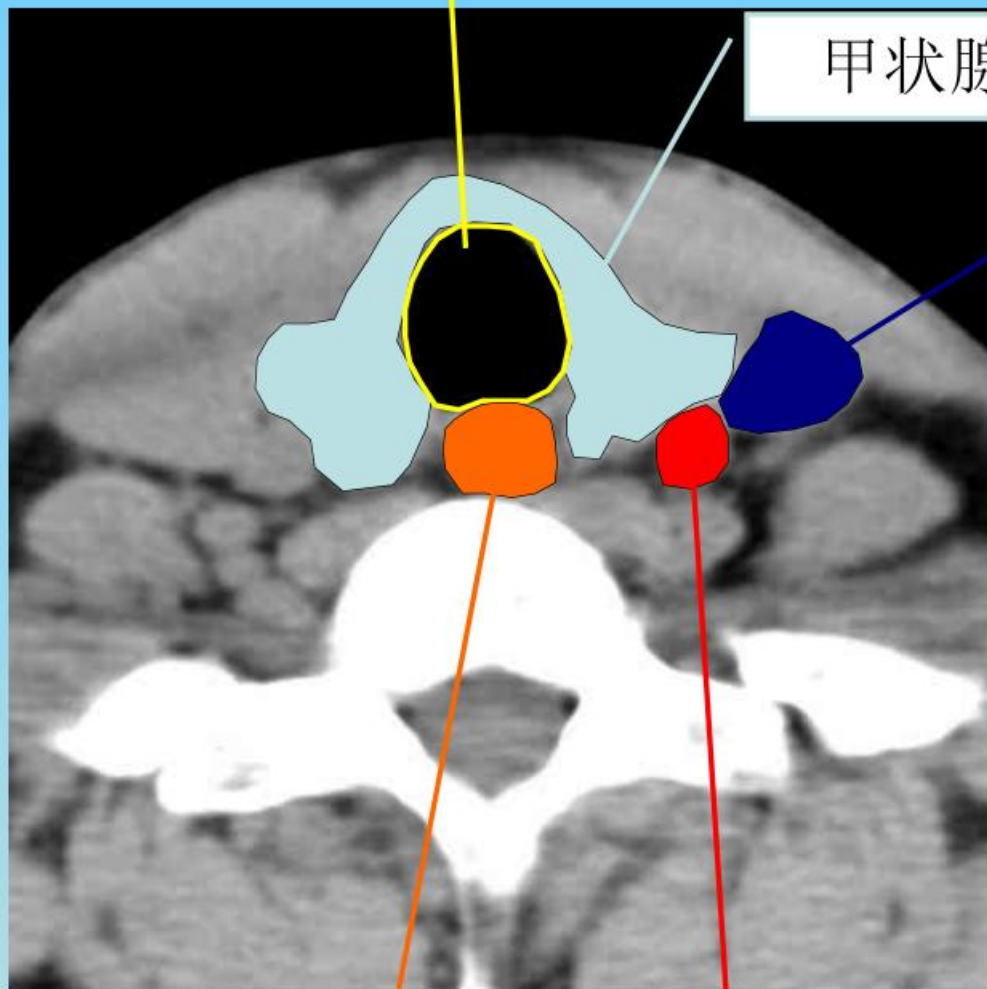

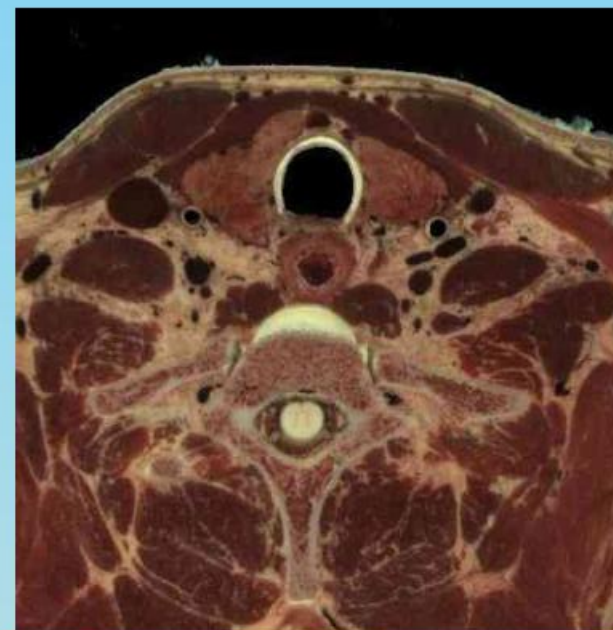

谢谢！

